J Lasers Med Sci 2018 Winter;9(1):15-18

**Original Article** 

### doi 10.15171/jlms.2018.04

# Fractionated CO<sub>2</sub> Laser in the Treatment of Striae Alba in Darker Skinned Patients - A Prospective Study

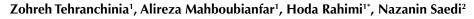

http://journals.sbmu.ac.ir/jlms

<sup>1</sup>Skin Research Center, Shahid Behehshti University of Medical Sciences, Tehran, Iran <sup>2</sup>Department of Dermatology, Thomas Jefferson University, Philadelphia, PA, USA

#### \*Correspondence to

**Journal of** 

asers

in Medical Sciences

Hoda Raĥimi, MD; Skin Research Center, Shohada-e Tajrish Hospital, Shahid Behehshti University of Medical Sciences, Tehran, Iran. Postal Code: 1989934148; Tel: +98 2122741507; Fax: +98 2122744393; Email: hoda\_rahimi@yahoo.com

Published online 26 December 2017



#### Introduction

Striae distensae (alba) is a relatively common skin disorder. It manifests as linear dermal atrophic scars and can cause significant distress to the affected individuals.<sup>1-4</sup> Striae distensae involves the skin which is susceptible to constant and dynamic stretching. Enlargement of the different parts of the body imposes progressive stress and stretch on the connective tissue. They often emerge on different parts of athletes' body, on the breasts and abdomen of pregnant women, in teenagers during the peak of their growth, and in over weighted people.<sup>5-8</sup>

Etiologic factors of striae have not been completely revealed. Skin stretch may result in explosive degranulation of mast cells with consequent destruction of elastin and collagen fibers.<sup>9</sup> Cushing syndrome or long term administration of topical/oral corticosteroids may cause the developing of striae.<sup>5,10-13</sup> Genetic susceptibility can definitely have a major role as well; however, the precise mechanism has not completely elucidated. Tung et al performed some accurate genome analysis and

Abstract

**Introduction:** In recent years, the positive effect of fractional CO<sub>2</sub> laser on increasing collagen fibers, and consequently its effect on treating striae has been suggested. The present study aims to assess the effectiveness of CO<sub>2</sub> fractional laser 10600-nm in the treatment of striae alba.

**Methods:** In this prospective clinical trial, 2 treatment sessions of fractional  $CO_2$  laser with 4-week interval was given to 30 patients with striae alba. Cutaneous resonance running time (CRRT) was measured at baseline and at week 4 and 3 months after the last session of laser therapy. The level of improvement was assessed by 2 independent dermatologists and patients after 3 months of follow up.

**Results:** 16.7% of patients had moderate improvement, 63.3% had minimal improvement, and 20% had no improvement. A statistical significant difference was found in median CRRT during the study (P<0.0001). The median CRRT levels were significantly higher in week 4 and 3 months after the last treatment compared to the baseline (both P<0.001). Likewise, a significant increase was observed in median CRRT level from week 4 till the end of study (P<0.001). Evaluation of participant satisfaction revealed that 10% were very satisfied, 10% satisfied, 3.3% slightly satisfied, and 76.7% unsatisfied.

**Conclusion:** Striae alba remain a challenging condition to treat. The treatment of striae alba with CO2 fractional laser results in minimal improvement with mild side effects. **Keywords:** Non-ablative laser; Stretch mark; Fractional laser; Striae.

demonstrated the collapse of elastic microfibrils as the etiology of some cases of striae distensae.<sup>14</sup>

Currently, even with the major progresses in topical medications and invention of different therapeutic devices, complete treatment of these skin lesions has remained an unachievable target.<sup>15</sup> Development of stretch marks may be prevented by avoidance of brisk weight gain or loss; particularly in high-risk groups e.g. adolescents, athletes, and pregnant women.<sup>16</sup> Application of topical retinols, fruit acids, vitamin C, and other medicaments have been recommended for the treatment of striae rubra in its early stages, but all have moderate efficacy.<sup>17,18</sup> Topical tretinoin improve the appearance of striae rubra significantly<sup>19-22</sup>; however, it is contraindicated in breastfeeding or pregnant women due to its probable teratogenic side effects.<sup>23,24</sup>

Several studies have reported the improvement of the clinical appearance of striae with 585-nm pulsed dye laser (PDL) via enhancement of the extracellular matrix collagen.<sup>25-28</sup> In addition, it has a modest efficacy in decreasing the erythema of striae rubra; however, it has

**Please cite this article as follows:** Tehranchinia Z, Mahboubianfar A, Rahimi H, Saedi N. Fractionated CO<sub>2</sub> laser in the treatment of striae alba in darker skinned patients - a prospective study. *J Lasers Med Sci.* 2018;9(1):15-18. doi:10.15171/jlms.2018.04.

no obvious advantage in striae alba.<sup>29-32</sup> More recently, there has been evidence that indicates the benefits of both fractionated non-ablative and ablative lasers in increasing collagen fibers, and improving the appearance of striae alba. Our study aimed to assess the effectiveness a fractionated  $CO_2$  in the treatment of striae alba, especially in darker skin types.

# **Patients and Methods**

In a prospective clinical trial, 30 patients with striae alba who were referred to our dermatology clinic were included in the study. The inclusion criteria consisted of striae for at least 1 year, skin type III to V, and informed consent to attend the study. The exclusion criteria included pregnancy or breast feeding, history of using immunosuppressive drugs, history of keloid formation, any treatment of striae in the last 6 months, and history of collagen or elastin disorders. Baseline characteristics (gender, age) and medical history (etiology of striae, skin type, and location of striae) were collected from the recorded hospital files. Photography was initially performed using canon SX-200 camera from standardized anterior position for each patient. Two photographs were taken of the straie of each patient, including one from the far view and another from up close view at baseline and also at the end of study period.

At baseline, cutaneous resonance running time (CRRT) was measured by a reviscometer (multi- probe adaptor system MPA5). This assessment was repeated at week 4 and 3 months after the last session of laser therapy. Prior to the treatment, local anesthesia was applied with a 2% lidocaine cream for 30 minutes. The lidocaine cream was wiped off, and the patients were treated with the fractionated 10600 nm CO2 laser (Ultra Pulse, Lumenis Ltd, Yokneam, Israel) at the following settings: Deep Fx:2, intensity:10 J/cm<sup>2</sup>, spot size: 12, and 2 passes. After the treatment, zinc oxide cream was applied to the treated areas. Each patient received 2 treatment sessions with 4-week intervals.

Patients were then followed-up for 3 months after the last treatment, and skin elasticity was measured again. Any side effects including erythema, burns, keloids and hyperpigmentation were recorded and scored as mild, moderate and severe. The appearance of any unintended complication was considered as a criterion for excluding. The level of improvement was assessed by 2 independent dermatologists by comparing photographs taken 3 months after the last treatment with baseline photographs. The level of patient satisfaction was also categorized as unchanged, good, moderate, excellent, and very excellent in each session and after 3 months of treatment.

All data analyses were performed using the statistical software SPSS 16.0.0. (SPSS Inc. Chicago, IL, USA). P values less than 0.05 were considered statistically significant. All tests were 2-sided. Continuous variables were reported as mean  $\pm$  standard deviation (SD) or as

medians with total and inter quartile ranges (25th-75th percentiles). Categorical data were summarized as number (percentage). The normality of continuous variables was assessed using the Shapiro-Wilk's W-test. Friedman test was used to evaluate the differences in CRRT values. For pair-wise comparisons, Wilcoxon signed-rank tests with Bonferroni corrections were conducted.

# Results

Thirty patients with striae alba (27 females and 3 males) were included in this study. Baseline demographics and clinical characteristics of the patients are summarized in Table 1.

Three months after the last treatment, 5 of the 30 participants (16.7%) had moderate improvement, 19 (63.3%) had minimal improvement, and 6 (20%) had no improvement (Figure 1). None of the participants showed worsening of their striae alba during the course of study. Evaluation of overall participant satisfaction 3 months after the treatment revealed that 3 of the 30 participants (10%) were very satisfied, 3 (10%) were satisfied, one (3.3%) was slightly satisfied, and 21 (76.7%) were unsatisfied.

A statistical significant difference was detected in median CRRT levels during the study (P < 0.0001, Friedman test). The median CRRT levels were significantly higher in fourth week and 3 months after the last treatment compared to the baseline (both P < 0.001, Wilcoxon signed-rank test). Furthermore, a significant increase was observed in median CRRT level from week 4 till the end of study (P < 0.001, Wilcoxon signed-rank test).

After the first laser session, mild-to-moderate posttreatment erythema was detected in approximately half of the patients and resolved during 2–10 days after treatment.

Also, post-therapy erythema was observed in 8 patients (26.6%) after the second sessions of laser therapy, which

 Table 1. Baseline Demographics and Clinical Characteristics of the Patients

 With Striae Alba

Variable	
Sex	
Female	27 (90%)
Male	3 (10%)
Age, years	
Mean ± SD	33.63±8.26
Median (range)	33 (21-45)
Fitzpatrick's skin type	
3	16 (53.3)
4	14 (46.7)
Cause of striae alba	
Weight change	16 (53.3)
Pregnancy	13 (43.3)
Corticosteroid use	1 (3.3)

Data are expressed as no. (%) unless otherwise stated.

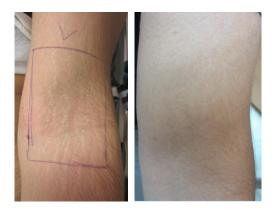

**Figure 1.** Steria Alba on the Arm (A) at Baseline and (B) 3 months After the Last Treatment by Fractional  $CO_2$  Laser (2 sessions) With 4-Week Interval.

disappeared within 1 week. Adverse events such as burns and post-inflammatory hyperpigmentation (PIH) were observed in 5 patients (17%) after the first session of laser therapy and resolved within 2 weeks. Additionally, transient PIH had developed in 3 patients (10%) after the second sessions.

#### Discussion

As previously described, laser treatments are now the most effective techniques for treating striae alba. Since the appearance of striae alba is the last stage of striae, response to various treatments is not ideal. In this regard, different laser-based treatments were tested in treating this condition, but the impact of laser fractional CO<sub>2</sub> (10600 nm) therapy was not assessed previously in darker skin patients. In this context, our study showed that almost two-thirds of treated patients had a mild response within 3 months of treatment, while 46.7% had a moderate response and 20% suffered from unchanged clinical condition. In addition, within the first 4 weeks, only 40% experienced mild response. Although adverse effects were reported in patients, these complications were all mild and self-limited. Regarding patients' satisfaction, only 20% had partial or complete satisfaction of the treatment method.

In previous studies, different response levels were achieved. In a study by

Naein and Soghrati, fractional photothermolysis with a fractional CO<sub>2</sub> laser for treatment of striae alba was more effective than conventional local methods.<sup>33</sup> In another study by Yang and Lee, both nonablative fractional and ablative CO2 fractional lasers showed significant clinical and histopathologic improvement of striae when compared to the pretreatment area; however, both treatments did not statistically differ.<sup>34</sup> Alexiades-Armenakas et al also indicated that following treatment with the 308-nm excimer laser, the percentage of pigment correction increased in direct correlation with the number of treatment sessions.<sup>35</sup> In a recent study, Wang et al compared the safety and efficacy of a 1540-nm and 1410-nm non- ablative fractional laser in treatment of striae, histologically and clinically. Both methods resulted in clinical and histological improvement. However, no significant difference was observed between these lasers.<sup>36</sup> In another study by Ostovari et al, the mexameter-based data analysis showed that the excimer laser had poor efficacy in the repigmentation of the striae lesions.<sup>37</sup> Malekzad et al similarly reported poor results after 8 sessions of treatment with 1540-nm non-ablative fractional laser.<sup>38</sup>

In this study, the 3 months follow up photos demonstrated 80% of patients had a poor or moderate improvement. It is possible that further treatment sessions are required to achieve considerable improvement. In particular it seems that concomitant laser fractional  $CO_2$  10600 nm treatment with additional topical treatments and other lasers may enhance the improvement rate. Moreover, striae alba continues to be a challenging condition to treat despite great advances in laser surgery.

# Conclusion

Striae alba remain a challenging condition to treat. The treatment of striae alba with  $CO_2$  fractional laser results in minimal improvement with mild side effects.

# **Conflict of Interests**

The authors declare that they have no conflict of interest.

# **Ethical Considerations**

All subjects gave an informed consent to join this study. The study has been approved by the Skin Research Center, Shahid Beheshti University of Medical Sciences.

#### References

- 1. Singh G, Kumar LP. Striae distensae. *Indian J Dermatol Venereol Leprol.* 2005;71(5):370-372.
- 2. Garcia Hidalgo L. Dermatological complications of obesity. *Am J Clin Dermatol.* 2002;3(7):497-506.
- Elsaie ML, Baumann LS, Elsaaiee LT. Striae distensae (stretch marks) and different modalities of therapy: an update. *Dermatol Surg.* 2009;35(4):563-573. doi:10.1111/ j.1524-4725.2009.01094.x
- Wollina U, Pabst F, Schonlebe J, et al. Side-effects of topical androgenic and anabolic substances and steroids. A short review. *Acta Dermatovenerol Alp Pannonica Adriat*. 2007;16(3):117-122.
- Nieman LK. Cushing's syndrome: update on signs, symptoms and biochemical screening. *Eur J Endocrinol.* 2015;173(4):M33-8. doi: 10.1530/EJE-15-0464.
- Al-Himdani S, Ud-Din S, Gilmore S, Bayat A. Striae distensae: a comprehensive review and evidence-based evaluation of prophylaxis and treatment. *Br J Dermatol.* 2014;170(3):527-547. doi:10.1111/bjd.12681.
- Tyler KH. Physiological skin changes during pregnancy. *Clin Obstet Gynecol.* 2015;58(1):119-124. doi:10.1097/ grf.000000000000077.
- Yosipovitch G, DeVore A, Dawn A. Obesity and the skin: skin physiology and skin manifestations of obesity. J Am Acad Dermatol. 2007;56(6):901-916. doi:10.1016/j.

jaad.2006.12.004.

- 9. Sheu HM, Yu HS, Chang CH. Mast cell degranulation and elastolysis in the early stage of striae distensae. *J Cutan Pathol.* 1991;18(6):410-416.
- Alves RO, Boin MF, Crocco EI. Striae after topical corticosteroid: Treatment with nonablative fractional laser 1540nm. *J Cosmet Laser Ther.* 2015;17(3):143-147. doi:10.3 109/14764172.2014.1003243.
- Neve S, Kirtschig G. Elastotic striae associated with striae distensae after application of very potent topical corticosteroids. *Clin Exp Dermatol.* 2006;31(3):461-462. doi:10.1111/j.1365-2230.2006.02090.x.
- Wheeler H, Black J, Webb S, Shen H. Dehiscence of corticosteroid-induced abdominal striae in a 14-yearold boy treated with bevacizumab for recurrent glioblastoma. J Child Neurol. 2012;27(7):927-929. doi:10.1177/0883073811428007.
- Pierard-Franchimont C, Peters S, Hermanns JF, Lesuisse M, Saint-Leger D, Pierard GE. [Striae distensae, colors and mechanobiology]. *Rev Med Liege*. 2014;69(3):151-154.
- Tung JY, Kiefer AK, Mullins M, Francke U, Eriksson N. Genome-wide association analysis implicates elastic microfibrils in the development of nonsyndromic striae distensae. *J Invest Dermatol.* 2013;133(11):2628-2631. doi:10.1038/jid.2013.196.
- Alexiades-Armenakas M, Sarnoff D, Gotkin R, Sadick N. Multi-center clinical study and review of fractional ablative CO2 laser resurfacing for the treatment of rhytides, photoaging, scars and striae. *J Drugs Dermatol.* 2011;10(4):352-362.
- Ud-Din S, McGeorge D, Bayat A. Topical management of striae distensae (stretch marks): prevention and therapy of striae rubrae and albae. *J Eur Acad Dermatol Venereol*. 2016;30(2):211-222. doi:10.1111/jdv.13223.
- Hinek A, Kim HJ, Wang Y, Wang A, Mitts TF. Sodium L-ascorbate enhances elastic fibers deposition by fibroblasts from normal and pathologic human skin. *J Dermatol Sci.* 2014;75(3):173-182. doi:10.1016/j.jdermsci.2014.05.011.
- Liu L, Ma H, Li Y. Interventions for the treatment of stretch marks: a systematic review. *Cutis*. 2014;94(2):66-72.
- Kang S, Kim KJ, Griffiths CE, et al. Topical tretinoin (retinoic acid) improves early stretch marks. *Arch Dermatol*. 1996;132(5):519-526.
- Rangel O, Arias I, Garcia E, Lopez-Padilla S. Topical tretinoin 0.1% for pregnancy-related abdominal striae: an open-label, multicenter, prospective study. *Adv Ther.* 2001;18(4):181-186.
- Ash K, Lord J, Zukowski M, McDaniel DH. Comparison of topical therapy for striae alba (20% glycolic acid/0.05% tretinoin versus 20% glycolic acid/10% L-ascorbic acid). *Dermatol Surg.* 1998;24(8):849-856.
- 22. Issa MC, de Britto Pereira Kassuga LE, Chevrand NS, et al. Transepidermal retinoic acid delivery using ablative fractional radiofrequency associated with acoustic pressure ultrasound for stretch marks treatment. *Lasers Surg Med.* 2013;45(2):81-88. doi:10.1002/lsm.22105.
- 23. Korgavkar K, Wang F. Stretch marks during pregnancy: a review of topical prevention. *Br J Dermatol.* 2015;172(3):606-615. doi:10.1111/bjd.13426.

- Kaplan YC, Ozsarfati J, Etwel F, Nickel C, Nulman I, Koren G. Pregnancy outcomes following first-trimester exposure to topical retinoids: a systematic review and meta-analysis. *Br J Dermatol.* 2015;173(5):1132-1141. doi:10.1111/bjd.14053.
- 25. Naeini FF, Nikyar Z, Mokhtari F, Bahrami A. Comparison of the fractional CO2 laser and the combined use of a pulsed dye laser with fractional CO2 laser in striae alba treatment. *Adv Biomed Res.* 2014;3:184. doi:10.4103/2277-9175.140090.
- 26. McDaniel DH. Laser therapy of stretch marks. *Dermatol Clin.* 2002;20(1):67-76.
- 27. Sardana K. Lasers for treating striae: an emergent need for better evidence. *Indian J Dermatol Venereol Leprol.* 2014;80(5):392-394. doi:10.4103/0378-6323.140288.
- Shokeir H, El Bedewi A, Sayed S, El Khalafawy G. Efficacy of pulsed dye laser versus intense pulsed light in the treatment of striae distensae. *Dermatol Surg.* 2014;40(6):632-640. doi:10.1111/dsu.000000000000007.
- 29. Bernstein EF. The pulsed-dye laser for treatment of cutaneous conditions. *G Ital Dermatol Venereol*. 2009;144(5):557-572.
- Karsai S, Roos S, Hammes S, Raulin C. Pulsed dye laser: what's new in non-vascular lesions? J Eur Acad Dermatol Venereol. 2007;21(7):877-890. doi:10.1111/j.1468-3083.2007.02297.x.
- Ud-Din S, Bayat A. New insights on keloids, hypertrophic scars, and striae. *Dermatol Clin.* 2014;32(2):193-209. doi:10.1016/j.det.2013.11.002
- 32. McDaniel DH, Ash K, Zukowski M. Treatment of stretch marks with the 585-nm flashlamp-pumped pulsed dye laser. *Dermatol Surg.* 1996;22(4):332-337.
- Naein FF, Soghrati M. Fractional CO2 laser as an effective modality in treatment of striae alba in skin types III and IV. *J Res Med Sci.* 2012;17(10):928-933.
- 34. Yang YJ, Lee GY. Treatment of Striae Distensae with Nonablative Fractional Laser versus Ablative CO(2) Fractional Laser: A Randomized Controlled Trial. *Ann Dermatol.* 2011;23(4):481-489. doi:10.5021/ ad.2011.23.4.481.
- 35. Alexiades-Armenakas MR, Bernstein LJ, Friedman PM, Geronemus RG. The safety and efficacy of the 308-nm excimer laser for pigment correction of hypopigmented scars and striae alba. *Arch Dermatol.* 2004;140(8):955-960. doi:10.1001/archderm.140.8.955.
- Wang K, Ross N, Osley K, Sahu J, Saedi N. Evaluation of a 1540-nm and a 1410-nm Nonablative Fractionated Laser for the Treatment of Striae. *Dermatol Surg.* 2016;42(2):225-231. doi:10.1097/dss.00000000000629.
- 37. Ostovari N, Saadat N, Nasiri S, Moravvej H, Toossi P. The 308-nm excimer laser in the darkening of the white lines of striae alba. *J Dermatolog Treat.* 2010;21(4):229-231. doi:10.3109/09546631003592044.
- Malekzad F, Shakoei S, Ayatollahi A, Hejazi S. The Safety and Efficacy of the 1540nm Non-Ablative Fractional XD Probe of Star Lux 500 Device in the Treatment of Striae Alba: Before-After Study. *J Lasers Med Sci.* 2014;5(4):194-198.