Scientific Report

Oesophageal and gastric gongylonemiasis in a donkey

Movassaghi, A. R.* and Razmi, G. R.

Department of Pathobiology, School of Veterinary Medicine, Ferdowsi University of Mashhad, Mashhad, Iran

*Correspondence: A. R. Movassaghi, Department of Pathobiology, School of Veterinary Medicine, Ferdowsi University of Mashhad, Mashhad, Iran. Email: armov@ferdowsi.um.ac.ir

(Received 18 Feb 2006; revised version 7 May 2006; accepted 25 Jun 2006)

Summary

Members of the genus *Gongylonema* are nematodes that commonly infect ruminants, particularly sheep and goats. An 11-year-old donkey mare was referred to the Veterinary Teaching Hospital, School of Veterinary Medicine, Ferdowsi University of Mashhad, Mashhad, northeastern Iran, with a history of acute colitis. At post-mortem examination, there were several white to pink zigzag tracks in the mucosa of the oesophagus and the stomach which contained long white worms. Microscopic examination of the parasite revealed that it was *Gongylonema pulchrum*.

Key words: Nematode, Gongylonema, Donkey

Introduction

Members of the genus *Gongylonema* are sparred nematodes that commonly infect ruminants throughout the world. They may be encountered in the stratified squamous mucosa of the upper alimentary tract including the oesophagus, in ruminants and swine (Baker et al., 1993). Gongylonema pulchrum occurs in the sheep, goat, cattle, pig, zebu, buffalo and less frequently the horse, camel, donkey and wild boar (Soulsby, 1982; Eslami and Farsad-Hamidi, 1992). It also occurs in deer, macaque, squirrel and marmoset (Yokohata and Suzuki, 1993; Uni et al., 1994; Brack, 1996; Craig et al., 1998). It has been also reported in human, particularly in the oral epithelium but also subcutaneously (Soulsby, 1982; Jelinek and Loscher, 1994; Eberhard and Busillo, 1999). In normal hosts, the worms invade the oesophageal epithelium, when they burrow stitch-like shallow tunnels (Schmidt and Roberts, 1989). This report the post-mortem histopathological findings in a donkey with oesophageal and gastric gongylonemiasis.

Case presentation

The carcass of an 11-year-old donkey mare, weighing 115 kg, was presented at the necropsy section of the School of Veterinary Medicine, Ferdowsi University of Mashhad, Mashhad, northeastern Iran. According to the owner, there was a history of acute colitis. A systemic necropsy was performed to determine the cause of death.

Post-mortem examination revealed blood-tinged hydroperitoneum, fibrinous clots and extensive adhesions between different parts of the viscera. Small intestine volvulus associated with perforation was further diagnosed after inspection. Examination of the upper alimentary tract showed another lesion that was not related to the previous findings directly. There were several white to pink zigzag tracks in the mucosa of the oesophagus and the stomach. Examination of these tracks revealed 6-13cm-long white threadlike worms embedded in the mucosa. The worms were sent to the diagnostic laboratory. The anterior end was covered with typical bosses (scutes) that were arranged in longitudinal rows (Fig. 1). The bosses began at the anterior end and extended posteriorly. The caudal alae were asymmetrical in shape and ornamented with numerous pedunculate papillae. The nematode was identified as *G. pulchrum* based on its morphological characteristics.

Histopathological examination revealed coiled sections of the parasite in the squamous epithelium of the oesophagus and the stomach (Fig. 2). There were minor to moderate mixed inflammatory infiltrates of the perioesophageal connective tissue and gastric submucosa.

Fig. 1: The anterior part of parasite with the cuticular bosses, $(\times 160)$

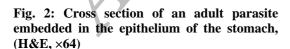

Discussion

Of the 25 or so species in the genus *Gongylonema*, *G. pulchrum* is probably the best known one. Primarily a parasite of ruminants and swine, the worm has also been reported from monkeys, hedgehogs, bears and humans. It has been demonstrated experimentally that the life cycle involves an insect intermediate host, either a dung beetle

or a cockroach. Although these would appear rather unpalatable fare for people, they have been ingested often enough and numerous cases of human gongylonemiasis have been reported (Illescas-Gomez et al., 1988; Schmidt and Roberts, 1989; Jelinek and Loscher, 1994; Eberhard and Busillo, 1999). Eggs containing first stage larvae are passed on the host's faeces and, if ingested by intermediate host, develop to the infective stage in about one month. The definitive host becomes infected ingesting the infected insect (Bowman, 1999). The route of migration is not known in all animals but in the guinea pig, Alicata found larvae embedded in the wall of the gastro-oesophageal region (Soulsby, 1982). In an abnormal host, such as humans, they behave similarly but do not mature and seem to wander further, being found often in the epithelium of the tongue, gums, or buccal cavity (Schmidt and Roberts, 1989). In a high percentage of these cases, the sensation of a moving worm is reported by the patient (Eberhard and Busillo, 1999). Treatment is surgical removal of worms that can be seen. is Chemotherapy seldom employed (Schmidt and Roberts, 1989). Gongylonema spp. are usually harmless and their presence is inconsequential to the host (Baker et al., 1993; Bowman, 1999), but humans become infected by accidental ingestion of infected insects (Eberhard and Busillo, 1999), so the possible human cases should be considered in an affected area. The authors believe this to be the first recorded case of equine gongylonemiasis in Iran.

Acknowledgements

The authors wish to thank Mr M. Mohammad Nejad and G.A. Azari for laboratory processing.

References

Baker, IK; Van Dreumel, AA and Palmer, N (1993). The alimentary system. In: Jubb, KVF; Kennedy, PC and Palmer, N (Eds.), *Pathology of domestic animals*. (4th. Edn.), San Diego, California, Academic Press, Inc., P: 39.

Bowman, DD (1999). *Georgi's parasitology for veterinarians*. 7th. Edn., Philadelphia,

- Pennsylvania, W. B. Saunders Co., P: 205.
- Brack, M (1996). Gongylonematiasis in the common marmoset (*Callithrix jacchus*). Lab. Anim. Sci., 46: 266-270.
- Craig, LE; Kinsella, JM; Lodwick, LJ; Cranfield, MR and Strandberg, JD (1998). Gongylonema macroguberanaculum in captive African squirrels (Funisciurus substriatus and Xerus erythropus) and liontailed macaques (Macaca silenus). J. Zoo Wildlife Med., 29: 331-337.
- Eberhard, ML and Busillo, C (1999). Human *Gongylonema* infection in a resident of New York city. Am. J. Trop. Med. Hyg., 61: 51-52.
- Eslami, A and Farsad-Hamidi, S (1992). Helminth parasites of wild boar, Sus scrofa, in Iran. J. Wildlife Dis., 28: 316-318.
- Illescas-Gomez, MP; Rodriguez Osorio, M; Gomez Garcia, V and Gomez Morales, MA (1988). Human *Gongylonema* infection in Spain. Am. J. Trop. Med. Hyg., 38: 363-365.

- Jelinek, T and Loscher, T (1994). Human infection with *Gongylonema pulchrum*: a case report. Trop. Med. Parasitol., 45: 329-330.
- Schmidt, GD and Roberts, LS (1989). Foundations of parasitology. 4th. Edn., Boston, Times Mirror/Mosby College Publishing. PP: 475-476.
- Soulsby, EJL (1982). *Helminths, Arthropods and Protozoa of domesticated animals*. 7th. Edn., London, Bailliere Tindall. P: 297.
- Uni, S; Kobayashi, S; Miyashita, M; Kimura, N; Kato, A; Aimi, M; Kimata, I; Iseki, M and Shoho, C (1994). Geographic distribution of *Gongylonema pulchrum* and *Gongylonema macrogubernaculum* from *Macaca fuscata* in Japan, Jpn. J. Parasitol., 1: 127-130.
- Yokohata, Y and Suzuki, Y (1993). The gullet nematode, *Gongylonema pulchrum* from Sika deer, *Cervus nipon* in Hyogo prefecture, Japan. Jpn. J. Parasitol., 42: 440-444.