

## Original Article

### Quantification of Mean Vessel Density in Retinoblastoma and Its Correlation with Local Tumor Invasion and Patients Survival

Fahimeh Asadi Amoli<sup>1</sup>, Faezeh Foroughi<sup>1</sup>, Hormoz Shams<sup>2</sup>, Issa Jahanzad<sup>1</sup>

1. Dept. of Pathology, School of Medicine, Tehran University of Medical Sciences, Tehran, Iran

2. Dept. of Ophthalmology, School of Medicine, Tehran University of Medical Sciences, Tehran, Iran

#### ABSTRACT

**Background and Objectives:** Retinoblastoma is the most common intraocular pediatric malignancy. Angiogenic factor expression such as VEGF (vascular endothelial growth factor) in retinoblastoma can be confirmatory angiogenic potential of this tumor. This study was performed to determine the role of angiogenesis in local invasion of retinoblastoma and its correlation with patients' survival.

**Materials and methods:** This clinicopathological analysis was performed on 60 paraffin-embedded eyes with adequate tumoral tissue, which were stained using a CD34 antibody. Microvessel count was carried out in three tumor areas with the richest vascularity (hot spots) at a high magnification ( $\times 400$ ). The obtained data were correlated with histopathological characteristics and 5-years survival. Statistical analysis of the data was performed using student t-test and ANOVA test ( $P < 0.05$ ).

**Results:** Tumor with local invasion to choroids, optic nerve, sclera and ciliary body showed statistically significant higher mean vessel density ( $P=0.00$ ,  $P=0.041$ ,  $P=0.008$  and  $P=0.002$ , respectively). In addition, a statistically significant correlation was detected between mean vascular density and 5-years survival ( $P=0.031$ ).

**Conclusion:** The results suggest that in retinoblastoma, mean vessel density has a significant role in local invasion of tumor growth and a significant correlation with patient survival. Therefore, in these patients an anti-angiogenic therapy and minute diagnostic and follow up programs should be considered to identify metastasis.

**Key words:** Angiogenesis, Retinoblastoma, Survival

---

Received: 20 April 2009

Accepted: 27 November 2009

Address communications to: Dr Fahimeh Asadi Amoli, Department of Pathology, Tehran University of Medical Sciences, Tehran, Iran

Email: path1383@yahoo.com

## Introduction

Retinoblastoma is the most common intraocular pediatric malignancy, after uveal malignant melanoma and metastatic carcinoma is most common intraocular malignancy of any age (1). The most common clinical manifestation of retinoblastoma are leukokoria and strabismus, the tumors also could be asymptomatic and small fundus lesion found on routine eye inspection (1). Macroscopically tumors usually are creamy white with chalky areas of calcification and necrotic yellowish regions (2). In microscopy, retinoblastoma composed of small round cells with large basophilic nuclei (3). Retinoblastoma therapy under going transition to globe conserving therapy with interest in combined systemic chemotherapy and focal laser tumor ablation, cause of this trend to chemotherapy is potential risk of primary radiotherapy for increasing of late secondary tumors (4). Most common route for scope tumor from eye is optic nerve (4). Effective histopathological factors on prognosis are consist of invasion of the optic nerve, massive choroid invasion (5) and neovascularization of iris (1).

The role of vessel density in neoplastic disease particularly solid tumors has studied (6). Imbalance between proangiogenic factor opposite antiangiogenic events (resulting of hypoxia and genetic disorders) causes angiogenic switch (7, 8). Several studies show that tumor neovascularization is important in development of lesion, patient survival, or response to chemotherapy (6, 9). Angiogenic factor expression such as VEGF (vascular endothelial growth factor) in retinoblastoma can be confirmatory angiogenic potential of this tumor (10, 11).

In this study quantity of vascular density in patient with different clinical and histopathological characteristic was determined to define the role of angiogenesis in local tumor invasion and its correlation with patients' survival.

## Materials and Methods

### Patients

Among patient with retinoblastoma that treated by enucleation from 1992 to 2003 at Farabi Hospital,

Tehran, Iran, 60 paraffin embedded eyes with adequate tumoral tissue to perform immunohistochemical staining were selected for the study. After histological review, suitable area for immunohistochemical analysis was determined.

### Immunohistochemistry

Four-micron section slides were prepared of paraffin blocks and stained using a CD34 antibody (Dako, Denmark) with avidin-biotin peroxidase method. In parallel, slides were stained with hematoxylin and eosin. For evaluation of vessel density, an Olympus CH 30 light microscope was used. Primary, three tumor areas with the richest vascularity, so called "hot spots", selected on low magnification ( $\times 40$ ). In each hot spot, CD 34 positive vessels were quantified with a square field of  $0.2 \text{ mm}^2$  at a high magnification ( $\times 400$ ). The means of three areas was recorded. Establishment of brown stain in each cell or cell cluster that clearly isolated from around micro vessels, tumor cells or connective component were accepted as a countable micro vessel. Vessel in necrotic area not scored.

### Statistical Analysis

Statistical analysis was performed using SPSS ver. 11.5 soft ware. Student *t*-test was used for two group comparison and ANOVA test for more than two groups. Level of significance of 0.05 applied in all calculation.

## Results

Patients consisted of 37 (61.7 %) males and 23 (38.3 %) females. The average age was 32.5 month (between 6 month to 8 year old), mean vessel stained with CD 34 was  $8.7/0.2 \text{ mm}^2$  (rang; 4-19) and mean diameter of tumors was 17.98 mm (rang; 4-30mm). In retinoblastoma, distribution of vessels showed no particular pattern, tumors with scattered and other with numerous vessels could be identified (Fig.1).



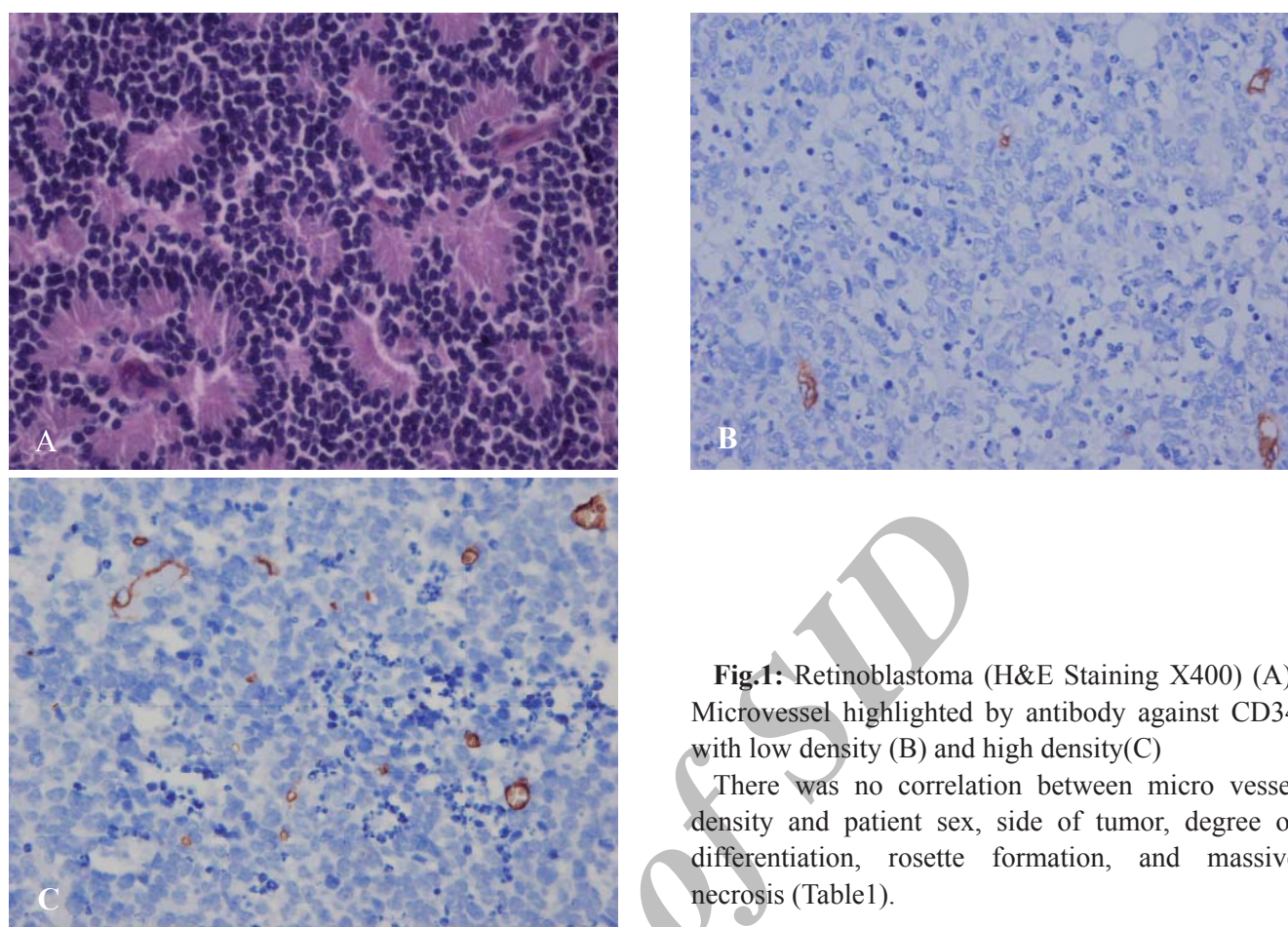

**Fig.1:** Retinoblastoma (H&E Staining X400) (A), Microvessel highlighted by antibody against CD34 with low density (B) and high density (C)

There was no correlation between micro vessel density and patient sex, side of tumor, degree of differentiation, rosette formation, and massive necrosis (Table1).

**Table 1:** CD 34 expression according to clinical and pathological variables

Variable		MVD/0.2 mm <sup>2</sup>	SD	SE	P
Sex	Male	8.86	3.15	0.52	0.935 <sup>t</sup>
	Female	8.76	3.56	0.74	
Side	Right	9.13	3.52	0.73	0.323 <sup>t</sup>
	Left	8.20	3.20	0.58	
Differentiation	Well	7.40	1.98	0.60	0.094 <sup>a</sup>
	Moderate	8.29	2.853	0.56	
	Poorly	9.81	3.95	0.82	
Optic nerve end	Free	8.36	3.19	0.44	0.041 <sup>t</sup>
	Tumor	11.26	3.26	1.23	
Optic nerve	Free	7.60	2.27	0.38	0.002 <sup>t</sup>
	Tumor	10.56	3.86	0.80	
Sclera	Free	7.92	2.70	0.39	0.008 <sup>t</sup>
	Tumor	11.63	3.67	1.11	
Choroid	Free	6.83	1.67	0.43	0.000 <sup>t</sup>
	Tumor	9.34	3.46	0.52	
Ciliary body	Free	7.54	2.16	0.34	0.002 <sup>t</sup>
	Tumor	11.05	3.90	0.92	
Necrosis	Focal	8.46	3.23	0.55	0.495 <sup>t</sup>
	Massive	9.06	3.39	0.68	
Rosette	+	7.65	2.41	0.54	0.075 <sup>t</sup>
	-	9.18	3.57	0.57	
5 year survival	+	7.52	3.05	0.53	0.031 <sup>t</sup>
	-	11.4	4.77	1.50	

MVD: mean vascular density, SD: standard deviation, SE: standard error

<sup>t</sup>: student *t*-test, <sup>a</sup>: ANONA test



Retinoblastoma that invade to choroid, ciliary body, head of optic nerve and optic nerve cut end with higher vessel density that this increase was statistically significant ( $P=0.00$ ,  $P=0.002$ ,  $P=0.041$  and  $P=0.002$  respectively). Also patient with 5 year survival comparison to dead patient in this period, have lower mean vessel density (MVD) that its difference was statistically significant ( $P=0.031$ ) (Table 1).

## Discussion

A statistically significant correlation was detected between vascular density and local invasion to choroids, optic nerve, sclera and ciliary body. In addition, analysis revealed angiogenesis parameters is a significant predictor for 5- year survival.

Three ways of vascular development are vasculogenesis, angiogenesis, and arteriogenesis. The vasculogenesis that mainly in embryonic period occur with differentiation of angioblasts to endothelial cells to form new vessels (12). Angiogenesis, the formation of new vessel from available ones, later in embryogenesis and in normal process such as female cycle reproduction and wound healing (12). Arteriogenesis is enlargement of the arterioles to sustain increase metabolic demand such as vascular stenosis or obstructive events (12). Tumors vessel formation mainly occurs by angiogenesis (13). In the vascular phase, shift to angiogenic factor, causes exponential tumor growth (14). New vessel formation is an important factor in metastasis because tumor cells via microvessels easily enter the circulation (15).

CD 34 marker was stained normal and neoplastic endothelial cells as well as a variety of soft tissue neoplasm (5). We used CD 34 marker, because this is highly sensitive for detection of microvessels, simplicity, and lowest background staining.

Recently, retinoblastoma has changed from almost fatal disease to one in which 95% of patients are cured (3). Metastatic risk factors for retinoblastoma increasingly studied, histological evidence of invasion of choroid, sclera, and optic nerve are predictive for metastasis and risk of death (16). After enucleation in retinoblastoma, clinician ask pathologist to determine metastatic risk. In the recent years, use of prophylactic therapy was based on histopathological evidence of tumor invasion to optic nerve and/

or choroids. Commonly patient with post- laminar optic nerve invasion is recommended to adjuvant or prophylactic therapy. Reports of local invasion or metastatic retinoblastoma without any risk factor remind that these factors are insensitive. In evaluation of histopathological risk factors seems to inadequate tissue sampling for histological examination is most important. For dissolving this problem, sampling the entire specimen can be done but not usable in routine practice. Therefore, a test that can perform in a single slide with prognostic information is suitable for usual use.

In this study, we did not find statistical difference in microvessel density with sex, side, or differentiation in retinoblastoma. Antiangiogenic therapy is a new treatment choice has tested in experimental model (17) and several tumors including retinoblastoma (12, 18,19). Concerning our findings vascular count is crucial for the tumor expansion, therefore tumors with higher vessel count benefit from addition of antiangiogenic therapy to chemotherapy.

## Conclusion

Result of our study show tumors with infiltration of optic nerve, choroid, sclera and ciliary body have higher vessel density, the second important issue is that intra tumoral vessels play a significant role for patient survival. Therefore, in such patient, minute diagnostic and follow up programs to identified metastasis should be considered.

## Acknowledgements

The authors declare that they have no conflicts of interest.

## References

1. Yanoff M, Fine B. Ocular Pathology. 5th ed. New York: Mosby; 2002.
2. Mills S, Cater D, Joel K, Oberman H, Reater V, Stoler M. Sternberg's Diagnostic Surgical Pathology. 4th ed. Philadelphia: Lippincott Williams &Wilkins; 2004.
3. Fletcher C. Diagnostic Histopathology of Tumor. 2nd ed. New York: Mosby; 2000.
4. Grossniklaus H, Brown H, Glasgow B, Murray T, Shetlar D, Wilson D. Ophthalmic Pathology and Intraocular Tumors. 4th ed. San Francisco: American academy of

ophthalmology; 2004.

5. Rosai J. Ackerman's Surgical Pathology. 9th ed. New York: Mosby; 2004.

6. Mazur G, Wrobel T, Dziegiel P, Jelen M, Kuliczowski K, Zabel M. Angiogenesis measured by expression of CD34 antigen in lymph nodes of patients with non-Hodgkin's lymphoma. *Folia Histochem Cytobiol* 2004;42(4):241-3.

7. de BS, Guillamo JS. [Angiogenesis and anti-angiogenic strategies for glioblastoma]. *Bull Cancer* 2005;92(4):360-72.

8. Reiss Y, Machein MR, Plate KH. The role of angiopoietins during angiogenesis in gliomas. *Brain Pathol* 2005;15(4):311-7.

9. Bottini A, Berruti A, Bersiga A, Brizzi MP, Allevi G, Bolsi G, *et al.* Changes in microvessel density as assessed by CD34 antibodies after primary chemotherapy in human breast cancer. *Clin Cancer Res* 2002;8(6):1816-21.

10. Jia RB, Zhang P, Zhou YX, Song X, Liu HY, Wang LZ, *et al.* VEGF-targeted RNA interference suppresses angiogenesis and tumor growth of retinoblastoma. *Ophthalmic Res* 2007;39(2):108-15.

11. Kvanta A, Steen B, Seregard S. Expression of vascular endothelial growth factor (VEGF) in retinoblastoma but not in posterior uveal melanoma. *Exp Eye Res* 1996;63(5):511-8.

12. Harrigan MR. Angiogenic factors in the central

nervous system. *Neurosurgery* 2003;53(3):639-60.

13. Jouanneau E. Angiogenesis and gliomas: current issues and development of surrogates markers. Congress of Neurological Surgeons 2009 Sep 20-25 Orlando, Florida. p. 31-52.

14. Yokota J. Tumor progression and metastasis. *Carcinogenesis* 2000;21(3):497-503.

15. Frontczak-Baniewicz M, Walski M, Sulejczak D. Diversity of immunophenotypes of endothelial cells participating in new vessel formation following surgical rat brain injury. *J Physiol Pharmacol* 2007;58 Suppl 5(Pt 1):193-203.

16. Rossler J, Dietrich T, Pavlakovic H, Schweigerer L, Havers W, Schuler A, *et al.* Higher vessel densities in retinoblastoma with local invasive growth and metastasis. *Am J Pathol* 2004;164(2):391-4.

17. Farin A, Suzuki SO, Weiker M, Goldman JE, Bruce JN, Canoll P. Transplanted glioma cells migrate and proliferate on host brain vasculature: a dynamic analysis. *Glia* 2006;53(8):799-808.

18. Rosenblatt MI, Azar DT. Anti-angiogenic therapy: Prospects for treatment of ocular tumors. *Semin Ophthalmol* 2006;21(3):151-60.

19. Rosen L. Antiangiogenic strategies and agents in clinical trials. *Oncologist* 2000;5 Suppl 1:20-7.