

<http://www.ijp.iranpath.org/>

## Protective Effects of Hydrocortisone, Vitamin C and E Alone or in Combination against Renal Ischemia-Reperfusion Injury in Rat

Omid Azari<sup>1</sup>, Reza Kheirandish<sup>2</sup>, Shahrzad Azizi<sup>2</sup>, Mohammad Farajli Abbasi<sup>3</sup>, Shahin Ghahramani Gareh Chaman<sup>3</sup>, Masoud Bidi<sup>3</sup>

1. Dept. of Clinical Sciences, Faculty of Veterinary Medicine, Shahid Bahonar University of Kerman, Kerman, Iran

2. Dept. of Pathobiology, Faculty of Veterinary Medicine, Shahid Bahonar University of Kerman, Kerman, Iran

3. Veterinary Medicine, Faculty of Veterinary Medicine, Shahid Bahonar University of Kerman, Kerman, Iran

### KEY WORDS

Kidney  
Ischemia  
Reperfusion  
Vitamin C  
Vitamin E  
Hydrocortisone

### ABSTRACT

**Background:** Renal ischemia reperfusion injury may occur in a variety of clinical situations, following a transient drop in total or regional blood flow to the kidney. This study was performed to investigate the protective effects of different antioxidants such as vitamin C, vitamin E, hydrocortisone and combination of these agents against experimental renal ischemia-reperfusion injury.

**Method:** Thirty male rats were divided into six groups. Group Sham, Group I/R: (45 min of ischemia followed by 1h of reperfusion), Group I/R+Vit C: (50 mg/kg Vit C, IV, immediately after reperfusion), Group I/R+Vit E: (20 mg/kg Vit E, IM, 15 min before reperfusion), Group I/R+Hydrocortisone: (50 mg/kg, IV, immediately after reperfusion), and Group Combination: Ischemia-reperfusion plus combination of Vit C, E and hydrocortisone. After the experiments, the left kidney was removed and the tissues were processed for histopathological examination.

**Result:** Severe injuries such as necrosis of tubules, atrophy of glomerulus, and hemorrhage were observed in group I/R. Histological scores indicating tissue injury significantly decreased in all treatment groups compared to the group I/R. The renal tissue in group treatment was preserved in comparison with the group I/R. Comparison between the treatment groups showed that group combination was more effective and group vit E was less effective in protecting of renal tissue against I/R injuries.

**Conclusion:** The results demonstrated simultaneous administration of combination of Vit C, E and hydrocortisone before reperfusion of blood flow to the ischemic tissue could show a synergy against deleterious effects of I/R injuries in kidney.

©Iran J Pathol. All rights reserved.

**Corresponding Information:** Dr. Omid Azari, Dept. of Clinical Sciences, Faculty of Veterinary Medicine, Shahid Bahonar University of Kerman, Kerman, Iran. E-mail: [omidazari@uk.ac.ir](mailto:omidazari@uk.ac.ir)

### Introduction

Any restriction in blood flow to tissues can rapidly damage metabolically active tissues; however, there is evidence that restoration of blood supply to the tissue can cause additional

damage known as ischemia-reperfusion injury (IRI) (1, 2). Renal I/R injury is considered as the main cause of acute renal failure in both native and grafted kidneys (3). A transient drop in total or regional blood flow to the kidney may result in ischemic acute renal failure syndrome. Both

vascular and tubular factors are involved in the pathophysiology of I/R injury (1). Ischemia leads to capillary permeability, which is primarily mediated, by the action of reactive oxygen agents (ROS) and polymorponuclear neutrophils (4-7). Different strategies have been recently applied to reduce the ischemia and reperfusion injury to the graft (8). "Thus, ameliorating I/R-induced microcirculatory disturbance may be achieved by various means, including scavenging peroxides, inhibiting adhesion molecule expression in leukocyte, platelet and vascular endothelium, impeding adhesion of leukocyte and platelet to vascular endothelium, alleviating mast cell degranulation and depressing release of inflammatory mediators" (9).

Vitamin C (ascorbic acid) is a multifunctional nutrient involved in numerous biologic functions including collagen formation, biosynthesis of neurotransmitter, reductive production of vitamin E, and copper and iron reduction. Scientists have taken an interest in vitamin C since it is demonstrated as an antioxidant neutralizing free radicals (10). By rapid electron transfer, vitamin C acts directly as a water-soluble endogenous antioxidant, which scavenges aqueous reactive oxygen species (11).

Vitamin E is a lipid-soluble micronutrient and is mostly associated with plasma lipoproteins. It is a potent antioxidant acting as a peroxyl radical scavenger via breaking the chain reaction of lipid peroxidation (12). Vitamin E, in addition to inhibition of oxidative modification of low-density lipoprotein, may protect vascular walls from deposition of atherogenic oxidized low-density lipoprotein and proliferation of smooth muscle cells. Vitamin E as well as any other free radical scavenger may act as a second line of defense (12).

Corticosteroids like Hydrocortisone are often considered as the gold standard anti-inflammatory drugs.

Corticosteroids may protect against I/R injury by reduced complement activation, diminished

pro-inflammatory (TNF- $\alpha$ , IL-1 $\beta$ , IL-6, and IL-8) and increased anti-inflammatory (IL-10) cytokine production, attenuated leukocyte activation and adhesion molecule expression, and sequestration (13).

This study has tried to use vitamin C, vitamin E, hydrocortisone and their combination for prevent the adverse effects of free radicals released from ischemic tissue after reperfusion in renal tissue.

## Materials and Methods

### Animals and experimental groups

The experimental protocols were approved by the Research Ethic Committee of the Shahid Bahonar University of Kerman, Iran .

Overall, 30 wistar strain male rats, weighing 280-300 gr were selected for the study. They were housed in plastic cage with filter tops under controlled conditions of 12-h light/12-h dark cycles 50% humidity at 28 °C. Animal were allowed a standard feed and water ad libitum. They were acclimatized to the environment for 1 week prior to experimental use. The animals were randomly divided into 6 groups (n=5 rats in each group) include: Sham, I/R injury, Vit C, Vit E, hydrocortisone, and Combination of Vit C & E and hydrocortisone.

To induce ischemia, after induction of anesthesia with Ketamine (90 mg/kg, IM) and Xylazine (90 mg/kg, IM), each rat was placed in dorsal recumbent position. After routine preparation for surgical site, a laparotomy was performed using a midline skin incision. The bowels were partly exteriorized outside the peritoneal cavity to expose the abdominal aorta. Renal ischemia was induced by clamping the abdominal aorta with a vascular clamp above the renal artery. The abdomen was temporarily closed and after 45 min, the clamp was removed to reperfuse the kidneys. One hour after reperfusion, the animals were sacrificed with

intracardiac injection of sodium thiopental, then the abdomen was reopened and the left kidney was removed. The animals in-group Vit C, received vitamin C (Daroupakhsh Co., Tehran, Iran) at dose of 50 mg/kg intravenously, at the same time with removing the clamp. The animals in group Vit E, received vitamin E (Osvah Co., Tehran, Iran) at dose of 20 mg/kg intramuscularly, 15 min before removing the clamp. The animals in group Hydrocortisone, received an intravenous injection of hydrocortisone (Rotex-medica, Trittau, Germany) at dose of 50 mg/kg intravenously, at the same time with removing the clamp. The animals in group Combination,

and intravenous injections of medications or normal saline (at the same volume) were carried out in each animal of all groups.

The left kidneys were collected at 60 minute after reperfusion time and processed for microscopic study. The tissues were fixed by dipping in 10% phosphate-buffered formalin, afterwards the samples were embedded in paraffin wax. Five-micrometer sections of the samples were cut and stained with hematoxyline and eosin, and then examined in a blinded fashion under light microscope.

Tubular degeneration, necrosis, tubule interstitial nephritis, and total histological scores

**Table 2**

Definition of scores for tubular degeneration (TD), necrosis (TN), tubule interstitial nephritis (TIN), and total histological scores (THS)

TD & TN	
Score 0	Absence of TD/TN
Score 1	Mild: small and a few focus TD/TN in immediately beneath the capsule (0%–10)
Score 2	Moderate: for a few focal focus TD/TN and along the tubular segment (10%–25)
Score 3	Severe: diffuse and significant TD/TN along the tubular segment (% 25–50)
Score 4	Very severe: TD/TN was greater than 50%
TIN	
Score 0	Absence of TIN
Score 1	Mild TIN: a few pieces of infiltration concentrated on perivascular area (0–5%)
Score 2	Moderate TIN: infiltrations involved in cortical interstitial and many focal areas (5–10%)
Score 3	Severe TIN: diffuse and significant infiltration areas (15–25%)
Score 4	Very severe TIN: TIN was greater than 50%
THS	
Score 0-2	Normal THS
Score 2-5	Mild THS
Score 5-8	Moderate THS
Score >8	Severe THS

received intravenous injection of vitamin C and hydrocortisone, and intramuscular injection of vitamin E at the mentioned time point and dose. The rats in group I/R underwent the same surgical procedure and did not receive any treatment. In the group sham, the abdominal cavity was opened; the kidneys and aorta were manipulated without applying the clamp, and the animals did not receive any treatment. Both intramuscular

were evaluated semi-quantitatively (14) (Table 1).

Tubular degeneration (TD): in the cytoplasm of the proximal tubule epithelial cells, stained bodies of various sizes and vacuolization containing acidophilus were considered as TD.

Tubular necrosis (TN) defined as loss of epithelial cells of the nucleus, dark acidophilic cytoplasm, loss of tubular epithelial cells into



tubular lumen, and acellular sections of tubules. Tubulointerstitial inflammation (TIN) defined as infiltration of inflammatory cells in perivascular and interstitial areas.

Total histologic score (THS):  $TD/2 + TN + TIN/2$ , respectively.

### Statistical analysis

Obtained data were expressed as median and range for all groups. Scored values were analyzed using nonparametric Mann–Whitney U test. The SPSS software version 16 (SPSS Inc., Chicago, IL, USA) was used in order to perform analyses.  $P < 0.05$  was considered significant.

### Results

The kidney sections from the group sham revealed the normal preserved kidney structure and showed normal tubular epithelial cells and glomeruli without any signs of degeneration and necrosis. All histopathologic scores in this group was considered zero.

Tubular damages related to ischemia/reperfusion were extensive in I/R group. Proximal and distal tubules showed severe vacuolar degeneration and necrosis. Degenerative changes demonstrated with cell swelling due to formation of cytoplasmic vacuoles. Epithelial cells detached from the basement membrane and loss their brush border in proximal tubules. Pyknotic and disappearing of nucleus was observed in the necrotic tubules. Glomeruli were atrophic and had dilated urinary space (Fig.1). A marked congestion and hemorrhage occurred in this group.

In contrast, renal sections obtained from animals treated with vitamin C exhibited a noticeable reduction in the severity of tubular injury. Group Vit C had minimal histopathologic alterations and only mild degenerative changes occurred in the epithelium of proximal tubules (Fig. 2). Tubular injury in both vitamin E and



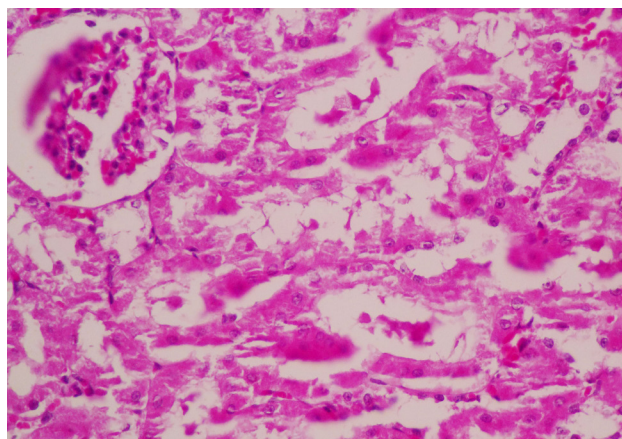

**Fig. 1**  
Group I/R. Severe vacuolar degeneration and necrosis (He-matoxylin and Eosin Staining  $\times 400$ )



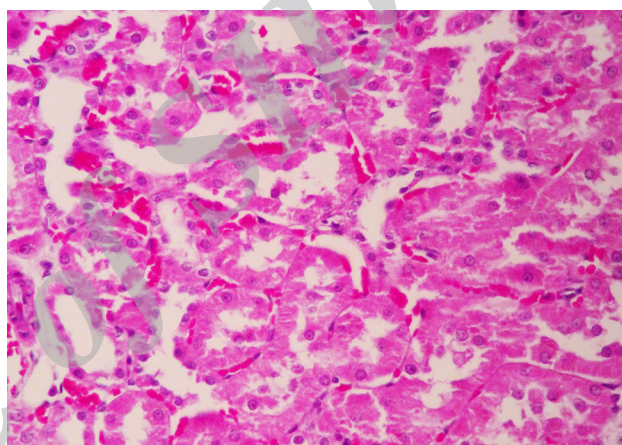

**Fig. 2**  
Group Vit C. Mild degenerative changes in the epithelium of proximal tubules (He-matoxylin and Eosin Staining  $\times 400$ )



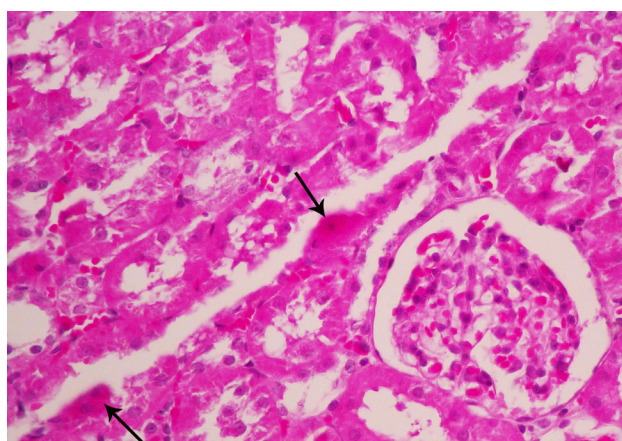

**Fig. 3**  
Group Vit E. The kidney section shows tubular degeneration and scarce cellular necrosis (arrows) (He-matoxylin and Eosin Staining  $\times 400$ )

hydrocortisone groups showed decrease renal damages in comparing with group I/R (Fig. 3, 4).

The protective effect of combination group was more than other experimental groups. The kidney showed histological structure similar to normal and sham groups. No signs of cell



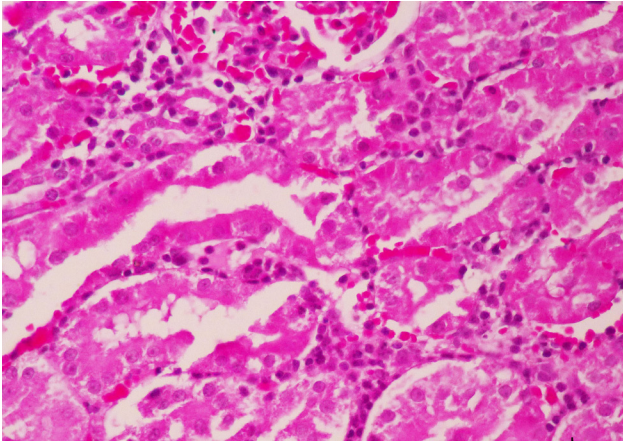

**Fig. 4**  
Group Hydrocortisone. Moderate vacuolar degeneration of tubular epithelium (He-matoxylin and Eosin Staining  $\times 400$ )



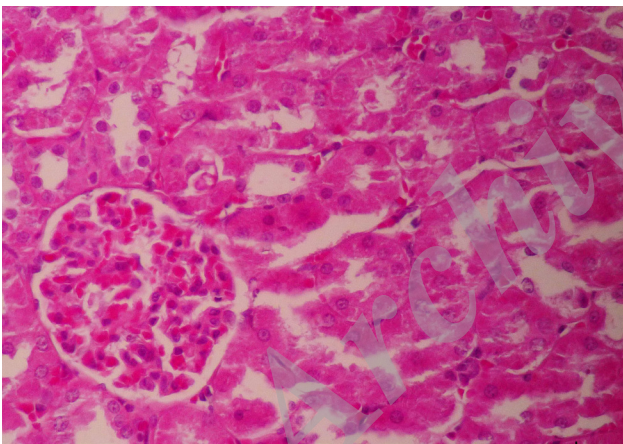

**Fig. 5**  
Group Combination. The kidney shows preserved normal histologic structure (He-matoxylin and Eosin Staining  $\times 400$ )

swelling and necrosis were observable (Fig. 5).

The histological scores (median and range) of tubular degeneration 3[3-4], tubular necrosis 3[2-3], tubulointerstitial inflammation 1[0-1] and total histological score 5[4-5.5] in group I/R significantly increased compared to the group

sham ( $P < 0.05$ ).

Score of tubular degeneration in groups Vit C 1 [1-2], Vit E 2[1-2], Hydrocortisone 1[1-3] and Combination 1[0-1] significantly decreased compared to the group I/R; and there were significant differences between them and sham groups.

The given scores for tubular necrosis showed that there was significant differences in groups Vit C 0[0-0], Vit E 1[0-1], Hydrocortisone 0[0-1] and Combination 0[0-0] compared to the group I/R. In addition, significant differences only observed in group Vit E in comparison with group sham.

There was no significant difference in tubulointerstitial inflammation score between all treatment groups and groups sham and I/R ( $P > 0.05$ ).

Analysis of total histological scores showed this parameter significantly decreased in groups Vit C 0.5[0.5-1], Vit E 1.5[1-2], Hydrocortisone 0.5[0.5-3] and Combination 0.5[0-1] compared

**Table 2**  
Histopathological evaluation of tubular degeneration (TD), necrosis (TN), tubule interstitial nephritis (TIN), and total histological scores (THS) in different groups

Groups	Histopathologic scores (median & range)			
	TD	TN	TIN	THS
Sham	0(0)	0(0)	0(0)	0(0)
I/R	3(3-4) <sup>a</sup>	3(2-3) <sup>a</sup>	1(0-1) <sup>a</sup>	5(4-5.5) <sup>a</sup>
Vit C	1(1-2) <sup>ab</sup>	0(0) <sup>b*</sup>	0(0-1)	0.5(0.5-1) <sup>ab*</sup>
Vit E	2(1-2) <sup>ab*</sup>	1(0-1) <sup>ba**</sup>	0(0-1)	1.5(1-2) <sup>ab**</sup>
Hydrocortisone	1(1-3) <sup>ab</sup>	0(0-1) <sup>b</sup>	0(0-1)	0.5(0.5-3) <sup>ab</sup>
Combination	1(0-1) <sup>ab*</sup>	0(0) <sup>b*</sup>	0(0-1)	0.5(0-1) <sup>ab*</sup>

to the group I/R; and there were significant differences between them and group sham.

Comparison of the recorded scores between the treatment groups showed score of tubular degeneration in group Vit E was significantly more than group combination, and tubular



necrosis and total histologic scores in group Vit E were significantly more than groups Vit C and combination.

Groups Combination and Vit C showed more effective and group Vit E showed less effective in protecting of renal tissue against the renal I/R injuries.

## Discussion

I/R injury result in damage to endothelial and parenchymal cells, both reactions of granulocytes and macrophages, including complement, coagulation factors, free radicals, and nitric oxide. The most important free radical in aerobic environment is ROS. These include superoxide anion  $O_2^-$ , singlet oxygen  $O^-$ , hydrogen peroxide  $H_2O_2$ , nitric oxide  $NO^-$ , its conjugate acid  $HOO^-$ , lipid and proteins, carbohydrates and nucleic acids. In addition, I/R injury, by activating macrophages, plays a role in the release of cytokines, which, in turn, affects leukocyte activation, transmigration, and target cell adhesion. The large amounts of leukocytes entering the extravascular space immediately after reperfusion produce enormous quantities of ROS (5, 15).

A rapid and extensive oxidative stress is resulted from renal I/R damage and subsequent acute renal failure. The secondary destruction following renal injury will be minimized by decreasing the degree of oxidative stress (16, 17). The cellular defensive response to overproduction of ROS following renal I/R indicates the increased antioxidant capacity and treatment with antioxidant agents (18).

Ascorbic acid is powerful protective antioxidants, which neutralize the deleterious effects of antioxidants like  $H_2O_2$  on endothelium, and prevents microvascular dysfunction (19-21). Vitamin C by inhibit reactive oxygen species via rapid aqueous-phase electron transfer, thereby reducing adhesion of neutrophils to endothelium so it decreases both the generation of oxygen

free radicals by neutrophils and subsequent lipid peroxidation. When the neutrophils are chemo attracted to the site of I/R injury, vitamin C pretreatment may decrease subsequent tissue damage (22). Vitamin C can effectively improve cardiovascular function after coronary artery bypass grafting surgery (23). Ascorbic acid has been used in rabbits to protect against corneal damage induced by free radicals. In addition, it has also been administered in pigs to improve the renal hemodynamics as well as reduce oxidative stress, inflammation and fibrosis in the ischemic kidney. Ascorbic acid is a water soluble and easily administered antioxidant that is available at a low price (24). The protective effects against increase of lipid peroxidation resulted from I/R were shown in rats treated with different dosages (range, 30-100 mg/kg) of vitamin C (25). As mentioned by Niki et al. (26), vitamin C has antioxidant effect of the superoxide and hydrophilic radicals. It also plays an important role in limiting lipid peroxidation and scavenges reactive oxidants produced immediately after reperfusion (27). The histopathology finding in the current study has showed that intravenous injection of single dose of vitamin C (50 mg/kg) immediately after reperfusion of blood flow noticeably reduce I/R injuries in renal tissue.

Corticosteroids are routinely and effectively used in treatment of various inflammatory and autoimmune disorders. Corticosteroids are synthetic analogues of the steroid hormones that are naturally produced in the adrenal cortex. Mineralocorticoids are primarily involved in electrolyte and water balance regulation by affecting ion transport in epithelia cells of the renal tubule. Glucocorticoids, on the other hand, are mainly involved in metabolism of carbohydrate, fat and protein, and have anti-inflammatory, anti-proliferative, immunosuppressive and vasoconstrictive effects (28).

Administration of corticosteroids is associated with improved cardiovascular performance and reduced perioperative morbidity in

precardiopulmonary bypass (29), and reported that pretreatment with steroids was protective against spinal cord ischemia in a canine model (30, 31), but the risk of increased infection and poor wound healing, besides the controversy regarding efficacy and dosing regimens, have limited the routine use of corticosteroids (32). The results of microscopic study in the present study showed that intravenous administration of hydrocortisone at the time of reperfusion significantly decreased the adverse effects of I/R injuries on the renal tissue.

Vitamin E and its analogs have been the subject of many studies and are shown to have potent oxygen scavenging properties as well as membrane peroxidation inhibitory activity, continued to be studied more for their role in the management of I/R injury (33). NF- $\kappa$ B is activated during the ischemic and subsequent reperfusion events (34). NF- $\kappa$ B is activate by the cellular cascade occurred during reperfusion, which is initiated by cytokine and ROS-dependent mechanism. In recent studies, vitamin E has been shown to inhibit the transcriptional activity of NF- $\kappa$ B and block the binding activity of NF- $\kappa$ B at the nuclear level. Vitamin E exerts its effects as an antioxidant as well as other biological effects (35); moreover, it is shown to decrease the occurrence of ventricular fibrillation during reperfusion (36).

Improved recovery of cardiac function following I/R, as measured by heart rate and left ventricular pressure, was also reported in rats when pretreated with vitamin E (37).

Muscle viability and blood flow 24 hours following reperfusion can be increased when treated with vitamin E (38). Vitamin C is not capable of scavenging the peroxy radical in the lipid phase; however, it is effective in regenerating vitamin E from the tocopheroxyl radical, and therefor necessary in recycling of vitamin E (39). According to the histopathologic evaluation, treatment with vitamin E has not considerably amelioration effects against tissue

injury following ischemia and reperfusion event in the kidney, in comparison with other medications used in the current study. In a study by Gunel, ascorbic acid showed more antioxidant effect on intestinal ischemia reperfusion injury in rabbit, compared with vitamin E (39). In the current study, single dose of Vit E (20 mg/kg) was administered intramuscularly fifteen minutes before reperfusion of blood flow to the kidney. The difference in effectiveness of vitamin E may be because of the different application manner in pretreatment and reperfusion therapy and because of the intramuscular administration of this drug.

## Conclusion

The results showed the combination of Vit C and E, and hydrocortisone may be sufficient to more efficiently prevent subsequent oxidative stress in renal I/R injury and improve their function after I/R. Simultaneous administration of this combination could show a synergy against deleterious effects of I/R injuries in kidney.

## Acknowledgements

This work was supported financially by a Grant for Scientific Research from Vice Chancellor of Research of Shahid Bahonar University of Kerman, Iran.

## Conflict of interest

The authors declare that there is no conflict of interests.

## Reference

1. Mejía-Vilet JM, Ramírez V, Cruz C, Uribe N, Gamba G, Bobadilla NA. Renal ischemia-reperfusion injury is prevented by the mineralocorticoid receptor blocker spironolactone. *Am J Physiol* 2007; 293: 78-86.
2. Lakshmanadoss U. Novel Strategies in Ischemic Heart Disease. Croatia:Tech Europ; 2012.

3. Kelly KJ, Molitoris BA. Acute renal failure in the new millennium: time to consider combination therapy. *Semin Nephrol* 2000; 20: 4-19.
4. Molina A, Ubeda M, Escribese MM, Bermejo LG, Sancho D, Pe´rez de Lema G, et al. Renal Ischemia/Reperfusion Injury: Functional Tissue Preservation by Anti-Activated \_ Integrin Therapy. *J Am Sci Nephrol* 2005; 16: 374–382.
5. Chan KL. Role of Nitric Oxide in Ischemia and Reperfusion Injury. *Current Medicinal Chemistry - Anti-Inflammatory & Anti-Allergy Agents*. 2002; 1(1):1-13.
6. Kosieradzki M, Rowiński W. Ischemia/reperfusion injury in kidney transplantation: mechanisms and prevention. *Transplant Proc* 2008; 3279-3288.
7. Oldenburg WA, Lau LL, Rodenberg TJ, Edmonds HJ, Burger CD. Acute Mesenteric Ischemia, A clinical review. *Arch Intern Med* 2004; 164: 1054-1062.
8. Thiernemann C, Patel NS, Kvale EO, Cockerill GW, Brown PA, Stewart KN, et al. High density lipoprotein (HDL) reduces renal ischemia/reperfusion injury. *J Am Sci Nephrol* 2003; 14: 1833–1843.
9. Huk I, Brovkovich V, Nanobashvili J, Neumayer C, Polterauer P, Prager M, et al. Prostaglandin E1 reduces ischemia/reperfusion injury by normalizing nitric oxide and superoxide release. *Shock* 2000; 14: 234–242.
10. Hathcock JN. *Vitamin and Mineral Safety*. 2nd ed. Washington, DC:CRN; 2004.
11. Lehr HA, Frei B, Olofsson AM, Carew TE, Arfors KE. Protection from oxidized LDL- induced leukocyte adhesion to microvascular and macrovascular endothelium in vivo by vitamin C but not by vitamin E. *Circulation* 1995; 91: 1525-1532.
12. Dhalla NS, Elmoselhi AB, Hata T, Makino N. Status of myocardial antioxidants in ischemia–reperfusion injury. *Cardiovasc Res* 2000; 47: 446–456.
13. Jansen NJ, Van Oeveren W, Van Vliet M, Stoutenbeek CP, Eysman L, Wildevuur CR. The role of different types of corticosteroids on the inflammatory mediators of cardiopulmonary bypass. *Euro J Cardiothoracic Surg* 1991; 5: 211–217.
14. Hur E, Garip A, Camyar A, Ilgun S, Ozisik M, Tuna S, et al. The effects of Vitamin D on Gentamicin-induced acute kidney injury in experimental rat model. *Int J Endocrin* 2013: 1-7.
15. Akinrinmade JF, Akinrinde AS. Effect of Oral Administration of Methanolic Extract of *Ocimum gratissimum* on Intestinal Ischemia-Reperfusion Injury in Rats. *Euro J Med Plants*. 2013; 3: 591-602.
16. Lerman L, Textor SC. Pathophysiology of ischemic nephropathy. *Urol Clin North Am* 2001; 28: 793-803.
17. Yazihan N, Ozceli Kavas G. Protective Effect of Erythropoietin in Renal Ischemia-Reperfusion Injury. *Open Drug Discovery J* 2010; 2: 3-7.
18. Ahmadiasl N, Banaei S, Alihemmati A, Baradaran B, Azimian E. The Anti-Inflammatory Effect of Erythropoietin and Melatonin on Renal Ischemia Reperfusion Injury in Male Rats. *Adv Pharm Bull* 2014; 4: 49-54.
19. Erkut B, Özyazıcıoğlu A, Karapolat BS, Koçoğullar CU, Keles S, Ateş A, et al. Effects of Ascorbic Acid, Alpha-Tocopherol and Allopurinol on Ischemia-Reperfusion Injury in Rabbit Skeletal Muscle: An Experimental Study. *Drug Target Insights* 2007; 2: 249–258.
20. Kearns SR, Daly AF, Sheehan K, Murray P, Kelly C, Bouchier-Hayes D. Oral vitamin C reduces the injury to skeletal muscle caused by compartment syndrome. *J Bone Joint Surg Br* 2004; 86: 906-911.
21. Armour J, Tynl K, Lidlington D, Wilson JX. Ascorbate prevents microvascular dysfunction in the skeletal muscle of the septic rat. *J Appl Physiol* 2001; 90: 795–803.
22. Kearns SR, Moneley D, Murray P, et al. Oral vitamin C attenuates acute ischemia-reperfusion injury in skeletal muscle. *J Bone Joint Surg Br* 2001; 83(8): 1202-1206.
23. Grace P, Mathie R. *Ischaemia-Reperfusion Injury*. London: Blackwell Science; 1999.
24. Derakhshanfar A, Oloumi MM, Esmailzadeh S, Abbasi L, Shamsoddin Saeed M, Amin Sadrabadi E. Histopathological evaluation on the effects of venesection and vitamin C on systemic renal and hepatic lesions after limb ischemia-reperfusion in rabbit. *Iran J Vet Surg* 2009; 4:95-102.
25. Seo MY, Lee SM. Protective effect of low dose of ascorbic acid on hepatobiliary function in hepatic ischemia/reperfusion in rats. *J Hepatol* 2002; 36: 72.



26. Niki E. Action of ascorbic acid as a scavenger of active and stable oxygen radicals. *Am J Clin Nutr* 199; 54(6 Suppl): 1119S-1124S.

27. Higa OH, Parra ER, Ab'Saber AM, Farhat C, Higa R, Capelozzi VL. Protective effects of ascorbic acid pretreatment in a rat model of intestinal ischemia-reperfusion injury: a histomorphometric study. *Clinics* 2007; 62: 315-320.

28. Liu D, Ahmet A, Ward L, Krishnamoorthy P, Mandelcorn ED, Leigh R, et al. A practical guide to the monitoring and management of the complications of systemic corticosteroid therapy. *Allergy Asthma Clin Immunol*. 2013 Aug 15;9(1):30.

29. Shernan SK. Perioperative myocardial ischemia reperfusion injury. *Anesth Clin North Am* 2003; 21: 465-485.

30. Laschinger JC, Cunningham JN, Cooper MM, Krieger K, Nathan IM, Spencer FC. Prevention of ischemic spinal cord injury following aortic cross-clamping: use of corticosteroids. *Ann Thorac Surg* 1984; 38: 500-507.

31. Tabayashi K. Spinal cord protection during thoracoabdominal aneurysm repair. *Surg Today* 2005; 35: 1-6.

32. Laffey J, Boylan J, Cheng D. The systemic inflammatory response to cardiac surgery: implications for the anesthesiologist. *Anesthesiology* 2002; 97: 215-52.

33. Ondiveeran HK, Fox-Robichaud A. New developments in the treatment of ischemia/reperfusion

injury. *Curr Opin Investig Drugs*. 2001;2(6):783-91.

34. May MJ, Ghosh S. Signal transduction through NF-kappa B. *Immunol Today* 1998; 19: 80-8.

35. Nakamura T, Goto M, Matsumoto A, Tanaka I. Inhibition of NF-κB transcriptional activity by α-tocopheryl succinate. *Biofactors* 1998; 7: 21-30.

36. Walker MK, Vergely C, Lecour S, Abadie C, Maupoil V, Rochette L. Vitamin E analogues reduce the incidence of ventricular fibrillations and scavenge free radicals. *Fundam Clin Pharmacol* 1998; 12: 164-172.

37. Venditti P, Masullo P, Di Meo S, Agnisola C. Protection against ischemia-reperfusion induced oxidative stress by vitamin E treatment. *Arch Physiol Biochem* 1999; 107: 27-34.

38. Bradley D, Bueno M, Bueno R, Chambers C, Neumeister MW. The Effect of Vitamin E Succinate on Ischemia Reperfusion Injury. *Hand* 2010; 5: 60-64.

39. Günel E, Çağlayan F, Çağlayan O, Dilsiz A, Duman S, Aktan M. Treatment of Intestinal Reperfusion Injury Using Antioxidative Agents. *J Pediatric Sur* 1998; 33: 1536-1539.

#### How to cite this article:

Azari O, Kheirandish R, Azizi Sh, Farajli Abbasi M, Ghahramani Gareh Chaman Sh, Bidi M. Protective Effects of Hydrocortisone, Vitamin C and E Alone or in Combination against Renal Ischemia-Reperfusion Injury in Rat. *Iran J Pathol*. 2015; 10(4): 272 - 280.