

4-Hydroxybutyric Aciduria as a Rare Presentation of Global Developmental Delay in Children: Case Report of Two Different Patients

Rahim Vakili¹, *Mehran Beiraghi Toosi², Asma Javid³, Nahid Donyadideh², Farnoosh Ebrahimzadeh⁴, Narges Hashemi², Somayeh Hashemian¹

¹Department of Pediatric Endocrinology, Emam Reza Hospital, Faculty of Medicine, Mashhad University of Medical Sciences, Mashhad, Iran.

²Department of Pediatric Neurology, Ghaem Hospital, Faculty of Medicine, Mashhad University of Medical Sciences, Mashhad, Iran.

³Department of Pediatrics, Faculty of Medicine, Mashhad University of Medical Sciences, Mashhad, Iran.

⁴Department of Internal Medicine, Faculty of Medicine, Mashhad University of Medical Sciences, Mashhad, Iran.

Abstract

Succinic semialdehyde dehydrogenase (SSADH) deficiency or 4-Hydroxybutyric Aciduria is an autosomal recessive inherited disorder of gamma-aminobutyric acid (GABA) degradation. It is characterized by developmental delay, infantile-onset hypotonia, cognitive impairment language deficit, and ataxia. Epilepsy, aggression, Hyperkinetic behavior, hallucinations, and sleep disturbances have been described in about half of the patients, more frequently in older individuals.

Its management is largely symptomatic, conducted at the treatment of seizures and neurobehavioral disorder. We present two girls with chief complaint of hypotonia and developmental delay how referred to department of Pediatrics (Ghaem hospital), Mashhad, Iran.

Key Words: Child, Developmental delay, 4-Hydroxybutyric Aciduria, Hypotonia.

*Please cite this article as: Vakili R, Beiraghi Toosi M, Javid A, Donyadideh N, Ebrahimzadeh F, Hashemi N, et al. 4-Hydroxybutyric Aciduria as a Rare Presentation of Global Developmental Delay in Children: Case Report of Two Different Patients. *Int J Pediatr* 2018; 6(7): 7861-65. DOI: **10.22038/ijp.2018.27462.2367**

Corresponding Author:

Mehran Beiraghi Toosi (M.D), Department of Pediatric neurology. Ghaem hospital, Faculty of Medicine, Mashhad University of Medical Sciences, Mashhad, Iran.

E-mail: beiragitoosimehran@gmail.com

Received date: Dec.18, 2017; Accepted date: Mar.12, 2018

1- INTRODUCTION

Succinic semialdehyde dehydrogenase (SSADH) deficiency or 4-Hydroxybutyric Aciduria is an autosomal recessive inherited disorder of GABA degradation (1). GABA converts to succinate by combination of SSADH and GABA transaminase. The absence of SSADH leads to the transformation of GABA to γ -Hydroxybutyric acid (GHB) (2-4). The incidence of this disorder is unknown. A study of 182 patients from 40 countries determine the incidence of SSADH deficiency, with the most number of patients noted from the USA (24%), Turkey (10%), China (7%), Saudi Arabia (6%), and Germany (5%) (5).

4-Hydroxybutyric Aciduria is characterized by developmental delay, infantile-onset hypotonia, cognitive impairment language deficit, and ataxia. Epilepsy, aggression, hyperkinetic behavior, hallucinations, and sleep disturbances have been described in about half of the patients, more frequently in older individuals. Basal ganglia signs including dystonia, choreoathetosis, and also myoclonus have been expressed in a minority of patients with earlier-onset and severe ones (6, 7).

SSADH deficiency is diagnosed by checking levels of organic acids in urine (increased concentrations of 4-hydroxybutyric acid (4-HBA) in urine (i.e., 4-hydroxybutyric aciduria), measurement the activity of the SSADH enzyme in white blood cells and molecular genetic testing (identification of biallelic pathogenic variants in aldehyde dehydrogenase 5 family member A1 [ALDH5A1]) (6, 8, 9). 4-Hydroxybutyric acid has been found in the urine of the all studied patients (10). The amounts excreted varied from 170 to 340 mmol/mol creatinine. Concentration in urine have ranged from 2 fold to 500 fold the normal level (11). Management is largely symptomatic, conducted at the treatment of

seizures and neurobehavioral disorder (12, 13).

2- CASE REPORTS

2-1. Case.1

N.K, an Iranian girl born to consanguineous parents (cousin), presented at 4.5 years of age for evaluation of failure to thrive and hypotonia since the age of 4 months (**Figure.1**). She had one sibling who was an eight-year old healthy girl and had no developmental problems. Her mother had an uncomplicated pregnancy. She was a full term baby with birth weight of 2,700gr, birth length of 45cm, birth head circumference of 33cm and normal Apgar score. She admitted at hospital in the third day of life with chief complaint of poor feeding but no remarkable abnormal studies. She also had one hypoglycemic attack one year ago. Developmentally, at 54 months, she could not say any words but babbling, and had head drop until 12 months of age. She could seat without support at 18 months and walk alone in 30 months. Physical examination revealed a weight of 16 kilograms, head circumference of 48cm and length of 103cm.

No organomegaly were noticed. Neurological examination results show mild hypotonia (low muscle tone), and decreased deep tendon reflexes. No ataxia was detected. She didn't have any history of seizure. The patient's plasma showed normal Ammoniac (67 μ mol/L), and lactate (12 mg/dl). Tandem mass spectrometry (MS/MS), high-performance liquid chromatography (HPLC) for serum amino acids and Urine sugar thin-layer chromatography (TLC) were normal. The concentration of Glycosaminoglycans (GAGs) or mucopolysaccharides in urine was 15.1 mg/mmol creat (normal range 5.2 to 10.6). The organic acids in her urine showed an elevated 4-Hydroxybutyric Acid (450 mmol/mol creatinine, normally

not detected). Electromyography (EMG) and nerve conduction velocity (NCV) tests, Auditory Brainstem Response (ABR) test and brain computed tomography scan were normal. Brain

Magnetic Resonance Imaging (MRI) shows unspecified hypersignality in white matter of right parietal lobe (**Figure.2**). Also, Electroencephalogram (EEG) showed unspecific changes.



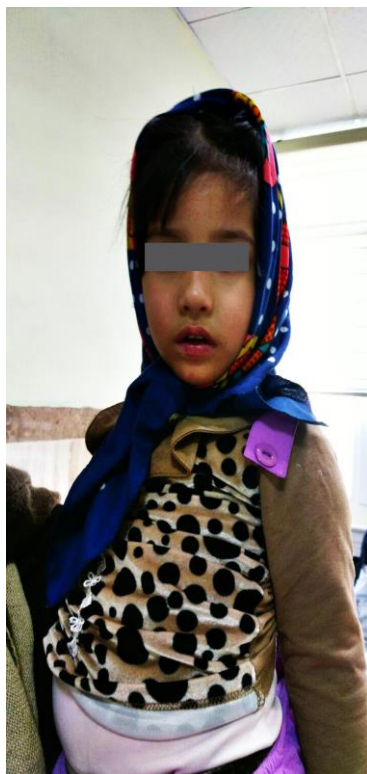

Fig.1: A 4.5-year-old with 4-Hydroxybutyric Aciduria.

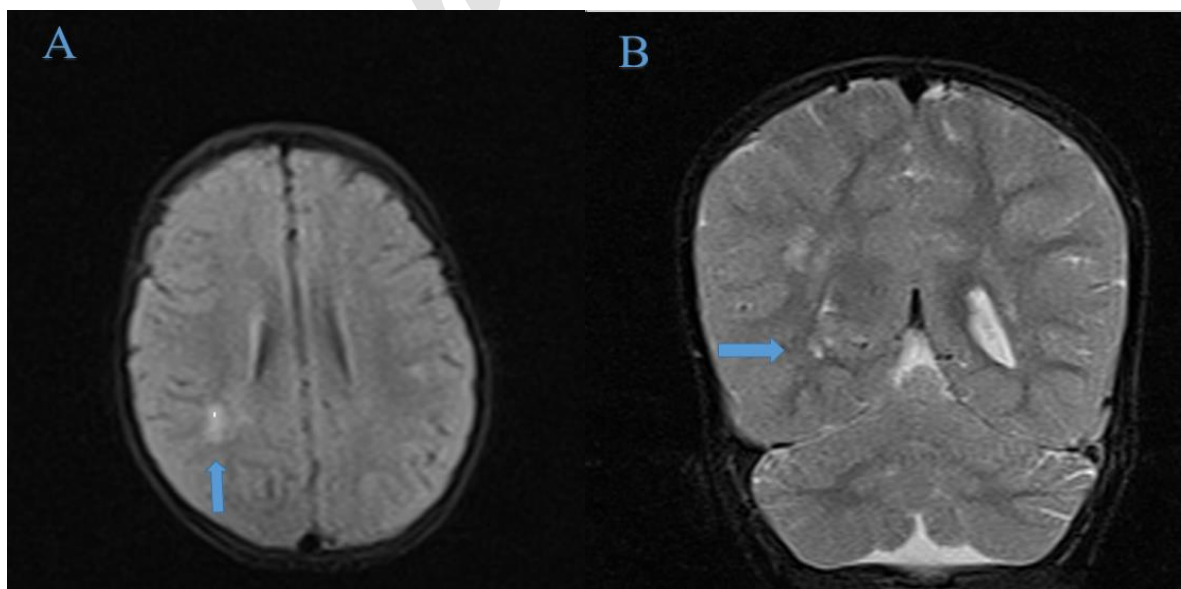

Fig.2: Brain Magnetic Resonance Imaging: unspecified hypersignality in white matter of right parietal lobe. (A) Axial view, Fluid Attenuated Inversion Recovery (flair) sequence (B) coronal view, T2 - weighted sequence.

2-2. Case.2

K.K. presented at 4 years of age for evaluation of developmental delay and hypotonia (**Figure.3**). She was the first child of consanguineous parents from Iran. She was a 32 weeks' preterm baby with birth weight of 1,560gr, birth length of 41cm and birth head circumference of 32cm. At birth she was admitted at neonatal intensive care unit (NICU) for 17 days, and discharged without any complication. At 12 months, the infant had a probable seizure and her motor development was retard. At examination in 4 years old, her weight was 13.5kg, height was 100 cm, and head circumference was 47 cm. She had autistic spectrum disorder and had bilateral ptosis, oculomotor apraxia, increased deep tendon reflexes,

mild dystonia and stereotypy. No organomegaly was detected. The patient's plasma showed normal Ammonia (89 $\mu\text{mol/L}$) and lactate (11.5 mg/dl). Tandem mass spectrometry (MS/MS), high-performance liquid chromatography (HPLC) for serum aminoacids and Urine sugar thin-layer chromatography (TLC) were normal. The organic acids in her urine showed an elevated Lactic acid (487 mmol/mcl creatinine, normal <158mmol/mcl creatinine), an elevated 3-Hydroxybutyric acid (83.9 mmol/mcl creatinine, normal < 5.8 mmol/mcl creatinine), and an elevated 4-Hydroxybutanoic Acid (41.9 mmol/mol creatinine, normally not detected). MRI was normal. She had mildly abnormal electroencephalogram (EEG).



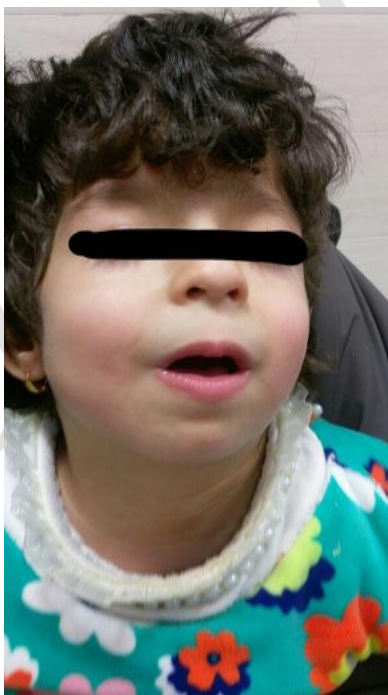

Fig.3: The index patient with 4-Hydroxybutyric Aciduria.

3- DISCUSSION

In this case report, we described two patients with 4-Hydroxybutyric Aciduria who initially presented with developmental delay and hypotonia. They had nonspecific clinical features which could astound the

correct diagnosis. Patients with 4-Hydroxybutyric Aciduria do not manifest the regular concomitant of an inborn error of metabolism. There was no hyperammonemia, metabolic acidosis, growth retardation, episodic vomiting or lethargy that often seen in other inborn

error of metabolism. Although urine mucopolysaccharides (MPS) in urine was elevated in the first girl, because it does not match with clinical signs the diagnosis was ruled out. So it is important to match the clinical and para clinical findings to get the true diagnosis and keep in mind that we must check levels of organic acids in urine in any child with hypotonia and developmental delay without any reason.

4- CONCLUSION

Our suggestion would be exact, quantitative, organic acid analysis be ordered for any patient presenting with hypotonia and motor, mental or language delay of unknown cause. We think that expansion the use of organic acid analysis will lead to increase the diagnosis of SSADH deficiency, which will afford a more definite representation of the disease frequency. As additional patients are diagnosed, we should have a better perceptive of both the metabolic and clinical profile of SSADH deficiency.

5- CONFLICT OF INTEREST: None.

6- REFERENCES

- Jakobs C, Jaeken J, Gibson K. Inherited disorders of GABA metabolism. *Journal of inherited metabolic disease*. 1993;16(4):704-15.
- Pearl PL, Novotny EJ, Acosta MT, Jakobs C, Gibson KM. Succinic semialdehyde dehydrogenase deficiency in children and adults. *Annals of neurology*. 2003;54(S6):S73-S80.
- Gibson KM, Sweetman L, Nyhan WL, Jakobs C, Rating D, Siemes H, et al. Succinic semialdehyde dehydrogenase deficiency: an inborn error of gamma-aminobutyric acid metabolism. *Clinica chimica acta*. 1983;133(1):33-42.
- Paggiaro P, Bacci E. Montelukast in asthma: a review of its efficacy and place in therapy. *Therapeutic advances in chronic disease*. 2010: 2040622310383343.
- Attri SV, Singhi P, Wiwattanadittakul N, Goswami JN, Sankhyan N, Salomons GS, et al. Incidence and Geographic Distribution of Succinic Semialdehyde Dehydrogenase (SSADH) Deficiency. *JIMD Rep*. 2017;34:111-115. doi: 10.1007/8904_2016_14. Epub 2016 Nov 5.
- Pearl PL, Novotny EJ, Acosta MT, Jakobs C, Gibson KM. Succinic semialdehyde dehydrogenase deficiency in children and adults. *Annals of neurology*. 2003 Jan 1;54(S6).
- Gordon N. Succinic semialdehyde dehydrogenase deficiency (SSADH) (4-hydroxybutyric aciduria, γ -hydroxybutyric aciduria). *European Journal of Paediatric Neurology*. 2004;8(5):261-5.
- Gibson KM, Christensen E, Jakobs C, Fowler B, Clarke MA, Hammersen G, et al. The clinical phenotype of succinic semialdehyde dehydrogenase deficiency (4-hydroxybutyric aciduria): case reports of 23 new patients. *Pediatrics*. 1997;99(4):567-74.
- Gibson K, Aramaki S, Sweetman L, Nyhan W, DeVivo D, Hodson A, et al. Stable isotope dilution analysis of 4- hydroxybutyric acid: An accurate method for quantification in physiological fluids and the prenatal diagnosis of 4- hydroxybutyric aciduria. *Biological Mass Spectrometry*. 1990;19(2):89-93.
- Kumari C, Varughese B, Ramji S, Kapoor S. Liquid-Liquid Extraction and Solid Phase Extraction for Urinary Organic Acids: A Comparative Study from a Resource Constraint Setting. *Indian Journal of Clinical Biochemistry*. 2016;31(4):414-22.
- Li X, Ding Y, Liu Y, Zhang Y, Song J, Wang Q, et al. Succinic semialdehyde dehydrogenase deficiency of four Chinese patients and prenatal diagnosis for three fetuses. *Gene*. 2015;574(1):41-7.
- Gibson KM, Gupta M, Pearl PL, Tuchman M, Vezina LG, Snead OC, et al. Significant behavioral disturbances in succinic semialdehyde dehydrogenase (SSADH) deficiency (gamma-hydroxybutyric aciduria). *Biological psychiatry*. 2003;54(7):763-8.
- Rahbeeni Z, Ozand P, Rashed M, Gascon G, Al Nasser M, Al Odaib A, et al. 4-Hydroxybutyric aciduria. *Brain and Development*. 1994;16:64-71.