



## Gastric varices: Endoscopic view

Mohsen Rajabnia<sup>1</sup>, Jalal Naghshbandi<sup>1</sup>

<sup>1</sup> Liver and Digestive Research Center, Research Institute for Health Development, Kurdistan University of Medical Sciences, Sanandaj, Iran

### Images in Clinical Medicine

**Date of submission:** 17 Sep. 2018, **Date of acceptance:** 22 Dec. 2018

A 60-year-old man was referred to our clinic with new-onset dyspepsia. Our patient was a known case of nonalcoholic fatty liver disease (NAFLD), hypertension, diabetes mellitus type II, and coronary artery disease (CAD). On physical examination, vital signs were normal, but mild splenomegaly was noted that was confirmed by abdominal ultrasound.

Due to unexplained dyspepsia and age over 40 years, the patient underwent upper gastrointestinal endoscopy. No abnormality was seen in the esophagus, but large gastric fundic varices were seen (Figure 1). Biopsy urease test was performed as diagnostic test



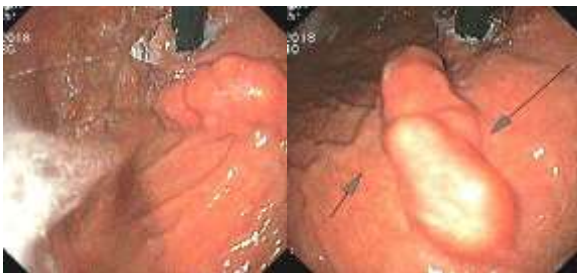

**Figure 1. Large gastric fundic varices**

for *Helicobacter pylori*, which was positive.<sup>1,2</sup>

Finally, the patient was discharged with propranolol (nonselective beta blocker) as a primary prophylaxis against variceal hemorrhage, and antibiotic regimen to treat *Helicobacter pylori*.<sup>1,2</sup>

NAFLD is a sinusoidal cause of non-cirrhotic portal hypertension; therefore, if these patients present with upper gastrointestinal symptoms such as dyspepsia or bleeding, gastric or esophageal varices should be considered.

### Conflict of Interests

Authors have no conflict of interests.

### References

1. Suzuki S, Esaki M, Kusano C, Ikehara H, Gotoda T. Development of *Helicobacter pylori* treatment: How do we manage a antimicrobial resistance? *World J Gastroenterol* 2019; 25(16): 1907-12.
2. Vine LJ, Subhani M, Acevedo JG. Update on management of gastric varices. *World J Hepatol* 2019; 11(3): 250-60.

**Citation:** Rajabnia M, Naghshbandi J. Gastric Varices: Endoscopic View. *Chron Dis J* 2019; 7(4): 293.

### Corresponding Author:

Mohsen Rajabnia

Email: dr.rajabnia@outlook.com