

Photoclinic



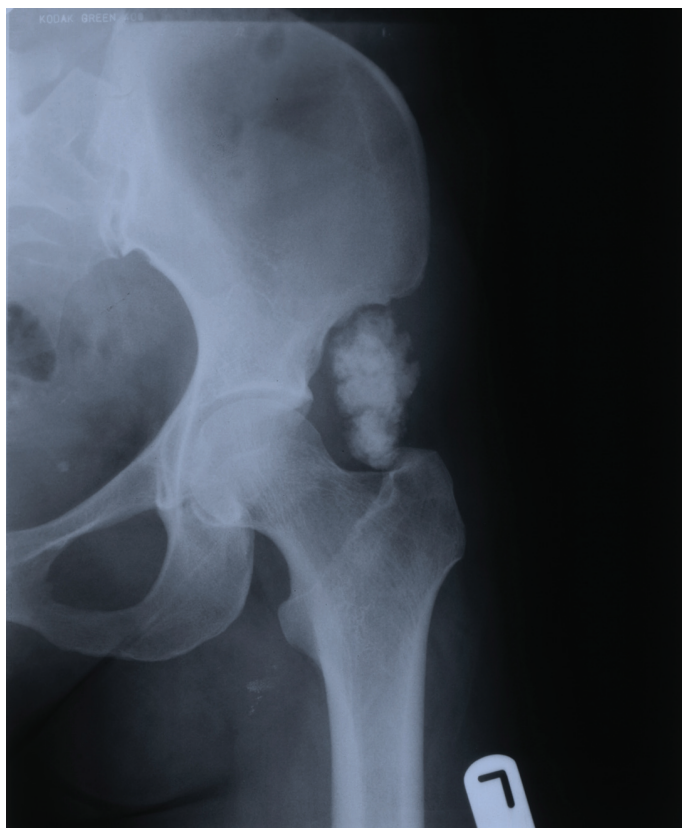

**Figure 1.** The radiography of the hip of a 42-year-old woman with history of left buttock pain

The above X-ray of the left hip of a 42-year-old woman with history of pain in the left buttock for six months as well as nonspecific complaints of chronic generalized body pain and bilateral breast discomfort (Figure 1).

Habib Noorani Khojasteh MD<sup>1</sup>

**Author's affiliation:** <sup>1</sup>Hematology Oncology Research Center, Nemazi Hospital, Shiraz University of Medical Sciences, Shiraz, Iran.

**Corresponding author and reprints:** Habib Noorani Khojasteh MD, Hematology Oncology Research Center, Nemazi Hospital, Shiraz University of Medical Sciences, Shiraz, Iran. E-mail: nooranih@sums.ac.ir

Accepted for publication: 27 April 2010

**Your diagnosis?**  
**See the page 560 for diagnosis**