Research Article

Wound Healing Activity of a Traditionally Used Poly Herbal Product in a Burn Wound Model in Rats

Shirin Fahimi,¹ Mohammad Abdollahi,² Seyed Alireza Mortazavi,³ Homa Hajimehdipoor,^{1,*} Amir Hossein Abdolghaffari,^{4,5} and Mohammad Amin Rezvanfar²

¹Traditional Medicine and Materia Medica Research Center and Department of Traditional Pharmacy, School of Traditional Medicine, Shahid Beheshti University of Medical Sciences, Tehran, IR Iran

Department of Toxicology and Pharmacology, Faculty of Pharmacy and Pharmaceutical Sciences Research Center, Tehran University of Medical Sciences, Tehran, IR Iran Department of Pharmaceutics, School of Pharmacy, Shahid Beheshti University of Medical Sciences, Tehran, IR Iran ⁴Medicinal Plants Research Center, Institute of Medicinal Plants, ACECR, Karaj, IR Iran

⁵International Campus, ICTUMS, Tehran University of Medical Sciences, Tehran, IR Iran

*Corresponding Author: Homa Hajimehdipoor, Traditional Medicine and Materia Medica Research Center and Department of Traditional Pharmacy, School of Traditional Medicine, Shahid Beheshti University of Medical Sciences, Tehran, IR Iran. Tel/Fax: +98-2188776027, Email:hmehdipoor@itmrc.org; hajimehd@sbmu.ac.ir

Received: May 4, 2014; Revised: May 25, 2015; Accepted: July 6, 2015

Background: Burns are known as one of the most common and destructive forms of injury with a vast spectrum of consequences. Despite the discovery of various antibacterial and antiseptic agents, burn wound healing still has remained a challenge to modern medicine. Plants, with a valuable traditional support, have been considered as potential agents for prevention and treatment of disorders in recent years. However, modern scientific methods should be applied to validate the claims about the therapeutic effects of the herbal products. Objectives: This study was conducted to evaluate the wound-healing activity of a poly herbal cream (PHC), retrieved from Iranian Traditional Medicine (ITM), in a rat burn wound model in Iran.

Materials and Methods: In this experimental study, PHC containing aqueous extracts of Malva sylvestris and Solanum nigrum leaves and oily extract of Rosa damascena petals was used. Second-degree burn wounds were induced in four groups of five rats each. Group 1 received no treatment while groups 2, 3 and 4 were given cream base, silver sulfadiazine (SS) 1% and PHC, respectively to compare the efficacy of PHC with the negative and positive control groups. The percentage of wound healing on days 2, 6, 10 and 14 and histopathological parameters of healed wounds on the 14th day were assessed. Antioxidant and antimicrobial activities of PHC were evaluated using 2, 2-diphenyl-1picrylhydrazyl (DPPH) and micro-dilution methods, respectively.

Results: There was a significant improvement in healing percentage of PHC-treated rats in comparison to the other groups at the end of the treatment period ($87.0\% \pm 2.1\%$ for PHC in comparison to $32.2\% \pm 1.6\%$, $57.0\% \pm 5.3\%$ and $70.8\% \pm 3.5\%$ for the control, cream base and SS groups, respectively). Moreover, the healed wounds in PHC-treated animals contained less inflammatory cells and had desirable reepithelialization with remarkable neovascularization. In addition to the antioxidant activity, PHC exhibited antibacterial effect against Staphylococcus aureus.

Conclusions: Poly herbal cream experimentally and histopathologically revealed a burn wound healing activity probably due to the antioxidant, anti-inflammatory and antimicrobial activities of its phytochemical contents. Therefore, this study confirms the use of M. sylvestris, S. nigrum and R. damascena in burn prescriptions in ITM.

Keywords: Burn Wound Healing; Iranian Traditional Medicine (ITM); Malva sylvestris; Rosa damascena; Solanum nigrum

1. Background

Burns, with their devastating consequences, are known as one of the most common forms of injury. The destructive outcomes of burns include physical disabilities as well as mental and emotional disorders (1, 2). Despite the discovery of a vast spectrum of antiseptics, burn healing still remains a challenge to modern medicine (3). Allergic reactions and skin irritations are the most important adverse effects of topical antibacterial agents and disinfectants, which reduce the rate of skin repair and increase the rehabilitation period (2). Herbal products could be extensively preferable due

to their widespread accessibility and the vast experiential data retrieved from traditional medicine. However, modern scientific methods should be applied to confirm the claims about the therapeutic effects of herbal compounds (4). In Iranian Traditional Medicine (ITM), plants have been used to combat various diseases and pathological conditions. Several ITM prescriptions have been recommended for burn healing; in one of them, combination of aqueous extracts of Malva sylvestris L. and Solanum nigrum L. leaves and oily extract of Rosa damascena Mill. petals has been used (5-7).

Copyright © 2015, Iranian Red Crescent Medical Journal. This is an open-access article distributed under the terms of the Creative Commons Attribution-NonCommercial 4.0 International License (http://creativecommons.org/licenses/by-nc/4.0/) which permits copy and redistribute the material just in noncommercial usages, provided the original work is properly cited.

Malva sylvestris L. (Malvaceae), has been traditionally used to treat skin disorders and injuries (8). It has been claimed that the leaves of the plant have powerful antiinflammatory, antioxidant and skin tissue integrator properties (9). According to ITM manuscripts, M. sylvestris leaves, with astringent, desiccant and swelling reliever activities, are useful for burn healing (10, 11). Solanum nigrum (Solanaceae) has been used for treatment of inflammation and edema in oriental medicine (12). In Egypt, the healing effect of the plant in burns and infections has been traditionally mentioned (13). Iranian Traditional Medicine scholars believed that aqueous extract of *S. nigrum* leaves, is astringent and restraint; so, it has been used as a swelling reliever in ITM burn prescriptions with M. sylvestris or other ingredients (5, 6.10.14).

Rosa damascena (Rosaceae) is one of the most important *Rosa* species in Iran (15). In addition to perfumery applications of the essential oil of *R. damascena*, the plant has medicinal properties such as analgesic and anti-inflammatory effects (15, 16) as well as antibacterial, antioxidant and skin wound healing activities (15). It has been claimed that the oily extract of *R. damascena* Mill. has a cooling effect, and desiccant, flesh-growing, antiseptic and analgesic properties (6, 14, 17).

2. Objectives

Regarding to the importance of burns and lack of efficient drugs for burn healing in modern medicine, research for finding new drugs especially with natural origin is necessary. In the present study, the healing effect of a poly herbal cream (PHC), retrieved from ITM, consisting of *M. sylvestris*, *S. nigrum* and *R. damascena* extracts has been evaluated in second-degree burn wound in rats. Moreover, antioxidant and antibacterial assessments were performed to declare the probable wound healing mechanism of PHC.

3. Materials and Methods

3.1. Plant Materials

The flowers of *Rosa damascena* Mill. were collected from Kashan, Isfahan Province, Iran, in April 2011 and the leaves of *Malva sylvestris* L. and *Solanum nigrum* L. were collected from Shahriyar, Tehran Province, Iran, in October 2011. The plants were authenticated in herbarium of Traditional Medicine and Materia Medica Research Center (TMRC), Shahid Beheshti University of Medical Sciences, Tehran, Iran. Voucher specimens of *Rosa damascena* Mill. (No. 3378), *Malva sylvestris* L. (No. 3377) and *Solanum nigrum* L. (No. 3375) have been deposited in the herbarium of TMRC.

3.2. Chemicals

Hide powder and 2, 2-diphenyl-1-picrylhydrazyl (DPPH) were prepared from Sigma-Aldrich, UK and Germany, respectively. Sesame oil was obtained from Henry Lamotte, Germany and silver sulfadiazine cream was prepared from Sinadaru, Iran. Other materials, reagents and solvents were purchased from Merck, Germany.

3.3. Preparation of Plant Extracts

The leaves powder of *M. sylvestris* and *S. nigrum* were extracted by using the decoction method for 30 minutes (1:20). The extracts were filtered and concentrated under reduced pressure (concentration ratio 100:5). The petal powder of *R. damascena* was extracted using sesame oil as solvent (1:5). The extraction procedure was done in an incubator at $40 \pm 1^{\circ}$ C for five weeks. Every week, the old herbal powder was replaced with the new one.

3.4. Preparation of a Topical Dosage Form of the *Extracts*

Based on ITM manuscripts, poly herbal cream was prepared by using 5% of each aqueous extracts of *M. sylvestris* and *S. nigrum* and 33% of *R. damascena* oily extract in a cream base including eucerin (25%), white petrolatum (28%) and white bees wax (4%).

3.5. Determination of Total Polyphenols and Tannins in Poly Herbal Cream

Phenolic compounds and tannin contents of PHC were determined using Folin-Ciocalteu reagent and hide powder according to BP with modifications (18). The colorimetric assay was performed on the aqueous fraction of PHC (1:4 w/v). Briefly, the appropriate dilution of the aqueous fraction was oxidized with Folin-Ciocalteu reagent and then the mixture was neutralized with aqueous solution of sodium carbonate (29% w/v). After 30 minutes, the absorbance of the resulting blue color was measured at 760 nm using water as compensation liquid to obtain total polyphenolic contents. Determination of tannins was conducted in continuation of the above- mentioned method by mixing the same dilution of the aqueous fraction with hide powder to separate tannins from other polyphenols. After shaking vigorously for 60 minutes, the mixture was filtrated and the above colorimetric procedure was conducted on the filtrate to determine the contents of polyphenols which were not adsorbed by hide powder. Tannin contents of the solution were calculated with the following equation:

(1) Content of the tannins = (Total phenolic content) - (Non-adsorbed polyphenolic content)

Quantification was done on the basis of the standard curve of pyrogallol. Results were presented as mg of pyrogallol equivalent per 1 g of PHC. All measurements were made at room temperature in triplicate.

3.6. 2,2-Diphenyl-1-Picrylhydrazyl (DPPH) Radical Scavenging Assay

DPPH radical scavenging assay is one of the most extensive methods which provide an easy and rapid way to evaluate the antiradical activities of herbal antioxidants. According to this colorimetric method, the antioxidant potential of a plant sample is associated with its scavenging activity of DPPH free radicals resulting in decolorization of the radical solution (19-21). In the current study, in order to determine DPPH radical scavenging activity of PHC, methanol fraction of the cream was utilized (1:2 w/v). Briefly, 100 μ L of DPPH methanol solution (0.004% w/v) was added to 100 μ L of serial dilutions (0.2 - 125 mg/mL) of PHC methanol fraction in a 96-well microplate. After shaking for 30 minutes, the absorbance of the solutions was measured at 517 nm. All solutions were kept in the dark place at room temperature during the experiment. Mixture of 100 μ L methanol with 100 μ L PHC methanol fraction was used as the blank, while the negative control consisted of 100 μ L DPPH solution plus 100 μ L methanol. Butylated hydroxy toluene (BHT) was used as a positive control. Antioxidant activity was calculated using the following equation:

(2) Scavenging capacity% = 100 -
$$\left[(A_S - A_B) \times \frac{100}{A_C} \right]$$

Where, A_S , A_B and A_C were the absorbance of the sample, blank and the negative control, respectively. The concentration of PHC methanol fraction providing 50% inhibition (IC₅₀) was calculated from the plot of inhibition percentage against the PHC methanol fraction concentration. The tests were performed in triplicate.

3.7. Antimicrobial Activity Assessment

3.7.1. Microorganisms

A Gram-positive bacterium (*Staphylococcus aureus* ATCC 6538) and a Gram-negative bacterium (*Pseudomonas aeru-ginosa* ATCC 9027) were used in the experiment.

3.7.2. Procedure

Antimicrobial activity of aqueous extracts of *Malva sylvestris* and *Solanum nigrum*, oily extract of *Rosa damascena*, PHC and silver sulfadiazine cream were determined using micro-dilution method. The assay was performed according to Soberón et al. (22) with modifications. The bacteria inocula were prepared by suspending cultures in the triptic soy broth (TSB) overnight and adjusted photometrically at 600 nm to a cell density equivalent to 0.5 McFarland standard (1.5×10^8 CFU/mL). Serial two-fold dilutions (7.81

- 1000 μ g/mL) of the extracts and creams were prepared in 96-well microplates. Stock solutions of test substances were prepared by dissolving material in Dimethylsulfoxide (DMSO) 10% v/v at concentration of 4 mg/mL. Similar two-fold serial dilutions of cephalexin (0.75- 125 µg/mL) and imipenem (0.09 - 12.5 μ g/mL) were used as positive controls against S. aureus and P. aeruginosa, respectively. Wells consisted of DMSO 10% were considered as negative controls. Fifty microliters of adjusted culture inoculums were added to the wells before incubating at 37°C for 24 hours. Sterility of the medium and samples were checked. After incubation, bacterial growth was indicated by the turbidity. The lack of turbidity, indicating the absence of bacterial growth, was interpreted as antibacterial activity. The MIC value was considered as the lowest concentration of the sample that caused complete inhibition (100%) of bacterial growth in experimental conditions (22).

3.8. Pharmacological Activity

3.8.1. Animals

The present investigation was an experimental study. Male Wistar rats (250 - 300 g) were used in the experiment. The rats were caged under controlled conditions of light (12 hours light/dark cycles), room temperature ($23 \pm 1^{\circ}$ C) and relative humidity ($50\% \pm 10\%$) with free access to food and water *ad libitum*. This study was undertaken according to the suggested international ethical guidelines for the care of laboratory animals under the audit of the commission of animal ethics, Shahid Beheshti University of Medical Sciences (ethical approval No.106, Oct 10, 2011).

3.8.2. Burn Induction

The back of the twenty rats were shaved under anesthesia (100/10 mg/kg ketamin/xaylazin, intra peritoneal (*ip*)). Then a deep circular 15 mm diameter burn wound (177 mm²) was created on their dorsal parts, using an electrical heater (110°C for 10 seconds). The underlying skin was cleaned with normal saline (23).

3.8.3. Experiment Protocol

In this experiment, the rats bearing second-degree burn wound were divided into 4 groups (n = 5): group 1 was the control group which received no medication, group 2 was treated with cream base, group 3 received silver sulfadiazine (SS) cream 1% as positive control and group 4 was treated with PHC. Silver sulfadiazine, cream base and PHC were used topically every day and the wounds were dressed up. Treatment procedure was started immediately after burn induction for 14 days.

3.8.4. Assessment of Burn Wounds

3.8.4.1. Rate of Wound Healing

The rate of wound healing was measured as the percent-

age of reduction in the original wound area every 4 days from second day of treatment, by taking picture with a digital camera. The captured images were examined by Image J software to evaluate the wound area. The percentage of wound healing was calculated using the following equation: (23)

(3) Wound healing % = 100 × [(1st day wound area - specific day wound area)/ 1st day wound area]

3.8.4.2. Histopathological Evaluation

Granulated tissues were collected from dorsal parts of the animals on the last day of the experiment and preserved in 10% buffered formalin. Series of 3 - 4 μ m thickness sections were prepared and stained with hematoxylin-eosin and photographed under 100 or 400 × magnification. The rate of re-epithelialization, collagenation, neovascularization (angiogenesis) and inflammatory cells were evaluated by a blind histopathologist.

3.8.5. Statistical Analysis

All values were expressed as mean \pm SD. Data were analyzed using one-way ANOVA, followed by Tukey's post hoc test. The results were considered significantly different at P < 0.05.

4. Results

4.1. Phenolic and Tannin Contents of Poly Herbal Cream (PHC)

A quantitative colorimetric assay using Folin-Ciocalteu

reagent and hide powder revealed the presence of phenolic compounds and tannins in PHC with the values of 0.73 \pm 0.025 and 0.16 \pm 0.009 mg per 1 g of the cream for total polyphenols and tannins, respectively.

4.2. 2,2-Diphenyl-1-Picrylhydrazyl (DPPH) Free Radical Scavenging Activity

Methanol fraction of PHC exhibited dose-dependent inhibition of the DPPH activity. The IC50 value for PHC methanol fraction was 6.54 ± 0.51 mg/mL.

4.3. Antimicrobial Activity Assay

Minimal inhibitory concentration (MIC) values of the plant extracts, PHC, SS cream and positive controls against *S. aureus* and *P. aeruginosa* have been shown in Table 1. All samples exhibited antibacterial activity against *S. aureus* with *R. damascena* oily extract, the most susceptible one.

4.4. Rate of Wound Healing

The rate of wound healing in PHC and other groups has been shown in Table 2. The percentage of wound healing has been increased in all groups of rats during 14 days. The wound area was found to decrease significantly in all treated groups compared to control on the day 10 and 14 (P < 0.05). On the 2nd day, the wound healing effect of SS was significantly greater than other groups (P < 0.05) while on day 6 there was no significant difference between SS and PHC. On day 10, cream base and SS showed no significant difference in the wound healing property. On the 14th day, a significant difference was observed between the wound healing activity of PHC with other groups (P < 0.05).

Table 1. Minimal Inhibitory Concentrations for Plant Extacts, Poly Herbal Cream, Silver Sulfadiazine Cream and Positive Controls (Commercial Antibiotics) Against *Staphylococcus aureus* and *Pseudomonas aeruginosa*, Determined by Micro-Dilution Assay ^a

Microorganisms	MIC, µg/mL							
	M. sylvestris	S. nigrum	R. damascena	PHC	Silver Sulfadiazine	Imipenem	Cephalexin	
S. aureus ATCC 6538	1000	500	15.625	500	250	-	0.75	
P. aeruginosa ATCC 9027	NIE	NIE	NIE	NIE	1000	6.25	-	
1								

^a Abbreviations: NIE, noninhibitory effect; MIC, minimal inhibitory concentration; PHC, poly herbal cream.

Table 2. Wound Healing Percentage in Experimental Rat Groups ^{a,b}

Group	Wound Healing, %					
	2nd day	6th day	10th day	14th day		
Control	12.8 ± 0.6 ^C	14.5 ± 1.6 ^C	22.2 ± 1.9 ^{c,d,e}	32.2 ± 1.6 ^{c,d,e}		
Cream base	16.8 ± 1.4 ^C	$24.5\pm2.5~^{\rm C}$	$40.0 \pm 5.0^{\text{ f}}$	$57.0\pm5.3~^{\rm f}$		
SS	26.2 ± 3.9 d,e,f	$38.2 \pm 4.9 d,f$	$53.8\pm4.2^{\rm ~f}$	$70.8 \pm 3.5 {}^{ m e,f}$		
РНС	15.7 ± 3.0 ^c	26.5 ± 2.2	$52.5\pm2.5^{\rm f}$	$87.0 \pm 2.1 {}^{ m c,d,f}$		

^a Abbreviations: SS, silver sulfadiazine; PHC, poly herbal cream.

^b Values are presented as Mean \pm S.D.

^c significantly different from SS, P < 0.05.

d significantly different from cream base, P < 0.05.

^e significantly different from PHC, P < 0.05.

f significantly different from control, P < 0.05.

4.5. Histopathological Study

Comparison of granulation tissue section from PHC-treated rats with the control group showed significant

improvement in the wound healing in the PHC-treated group. The microscopic views have been shown in Figure 1.

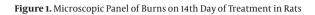

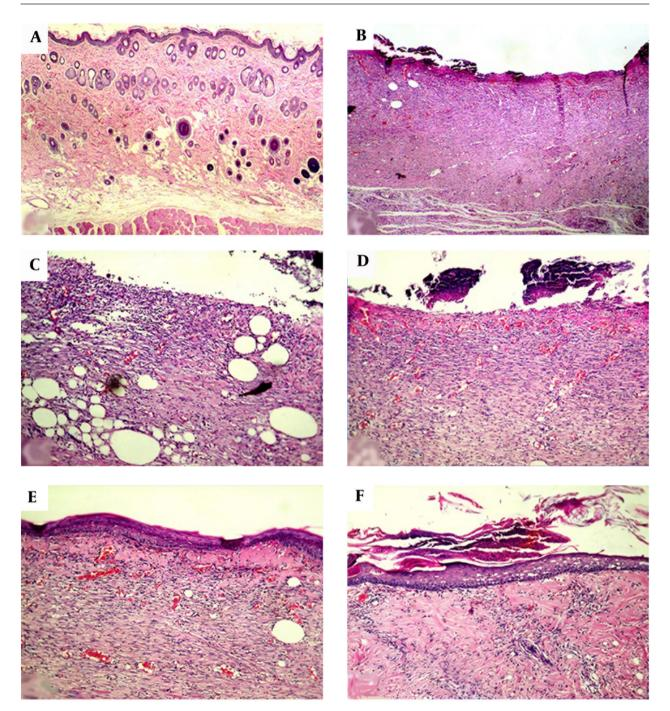

A) Healthy skin: normal layers of epidermis and dermis (\times 400). B) Control: Invasive inflammatory cells with no epithelial layer (\times 100). C) Control: invasive inflammatory cells with no epithelial layer (\times 400). D) Cream base: lack of epithelialization and massive inflammatory cell infiltration (\times 100). E) PHC: complete re-epithelialization and well-formed granulation tissue of epidermis with remarkable neovascularization and mild inflammatory cell infiltration (\times 100). F) SS: limited inflammatory cell infiltrations along with more collagenation and neovascularization (\times 100). SS, silver sulfadiazine; and PHC, poly herbal cream.

www.SID.ir

In the healthy skin, layers of skin were clearly identified; epidermis and dermis were normal. Significant numbers of fibrils, hair follicles, sebaceous or sweat glands were also observed (Figure 1 A). In the control group, invasive inflammatory cell infiltration without an epithelial layer was present and vacuolization of the dermal cells as well as adipose tissue substitution as indexes of immaturity were seen. Edema, hemorrhage and congested capillaries along with no appearance of hair follicles, sebaceous or sweat glands in dermis were clear (Figure 1 B and C). Microscopic views of the cream base group revealed that although active fibroblasts and increased number of new capillaries were seen at dermis, there was no clear wound healing indicated by lack of epithelialization and massive inflammatory cells infiltration (Figure 1 D). In the PHC group, significant wound healing with complete re-epithelialization and well-formed granulation tissue of epidermis and mild inflammatory cell infiltration mainly in perivascular site were seen. Increased number of new capillaries (neovascularization) and irregular myofibroblast distributions, collagen fibers and many fibroblasts were observed (Figure 1 E). In the SS group, limited inflammatory cell infiltrations, complete epithelialization along with more collagenation and neovascularization were present (Figure 1 F).

5. Discussion

Wound healing is a complicated process occurring in injured tissue to restore its construction and return the damaged tissue to its normal situation as soon as possible (24). There are three stages for wound healing: inflammation, proliferation and remodeling of the extra cellular matrix. The proliferative phase is defined by angiogenesis, collagen deposition, epithelialization and wound contraction (25). The aim of the healing process is to prevent pathogens invasion, confirm the integrity of damaged tissue, and reconstruct the skin physiological function (26).

Oxidants are inhibitory factors to wound healing due to their cell damage ability. Studies of the topical application of compounds with free radical scavenging properties on patients or animals have been shown significant improvement in wound healing and protection tissues from oxidative damage. Antioxidants could also have an important role in survival of ischemic skin flaps or promotion of wound healing (27).

Inflammation is a protective process conducted by the organism with the purpose of removing the harmful stimuli and initiating the operation of healing. However, the excessive and unbalanced inflammation could delay the healing period and enhance scarring which suggests a promising target for future therapeutic interventions or even predisposes tissue to cancer development (28-30). Therefore, anti-inflammatory compounds are considered as effective agents in wound healing (31).

Despite the natural progression of the burn healing

process, an infection can delay the process by several mechanisms such as decreasing blood supply, promoting disordered leukocyte function, prolonging inflammatory and debridement phases and producing proteolytic enzymes. So, infection is the major complication of burn injuries and antibacterial agents play an important role in the wound healing process (23, 29, 31-33).

Plants have an extensive potential for the management and treatment of wounds and burns with their antioxidant, anti-inflammatory and antimicrobial activities (25, 32). In the present study, the results of healing potential of PHC consisted of the leaves aqueous extracts of Malva sylvestris and Solanum nigrum and the oily extract of petals of Rosa damascena showed that despite the better wound healing effect of SS in the early days of the treatment, PHC had a significant potential for burn wound healing as compared to SS at the end of the treatment period. Moreover, histopathological assessment further confirmed the potential of PHC in burn wound healing showing complete re-epithelialization, well-formed granulation tissue, with neovascularization. Antioxidant and anti-bacterial activities of PHC against S. aureus, a common cause of skin and soft tissue infections, have been established in our study as well.

Many investigations have been performed on biological activities of the three herbal agents of PHC. The antioxidant and radical scavenging activities of *M. sylvestris* have been identified by several studies (8, 34, 35). Moreover, the plant has shown topical anti-inflammatory properties (35). Antibacterial activity of M. sylvestris against methicillin-resistant Staphylococcus aureus, Bacillus subtilis, Pseudomonas aeruginosa and Escherichia coli has been established (36, 37). Jimoh et al. (38) have shown that the acetone, methanol and water extracts of the leaves of S. nigrum have proton-donating potency and could be considered as primary antioxidants due to their free radical scavenging activity. The petal extract and essential oil of R. damascena demonstrated antioxidant activity through free radical scavenging and inhibition of the lipid oxidation cycle (39-41). Moreover, the hydroalcoholic extract of R. damascena has shown anti-inflammatory activity in the carrageenan model as well as analgesic effect in acetic acid and formalin tests (42).

Quantitative colorimetric assay in our study showed the presence of phenolic compounds and tannins in the PHC. Different aspects of plant polyphenols have been revealed by several studies. Phenolic compounds are natural sources of antioxidants which could act as reducing agents, hydrogen donators, and singlet oxygen quenchers. It has been proved that the antimicrobial efficacy of several plant extracts is associated with their specific phenolic composition (41, 43-47). Herbal products containing condensed tannins are known to have therapeutic uses in wound and burn healing because of their antioxidant, anti-inflammatory and antifungal activities (48). Tannins would promote the process of wound healing and prevent complex consequences of infection due to their antibacterial properties (4). Moreover, tannins can precipitate proteins in damaged tissues, resulting in rapid scab formation. This property enables them to decrease tissue edema and exudation along with reducing the permeability of capillaries in the wound (26, 49). It is believed that tannin extracts enhance the healing process of wounds, perhaps through their potent angiogenic property (26).

The healing effect of PHC might be due to several mechanisms such as increasing rate of re-epithelialization and neovascularization, scavenging of destructive free radicals, inflammation reduction and control of infection by the effects of antioxidant, anti-inflammatory and antimicrobial constituents of the plants used in the cream specially polyphenols and tannins as the main components. So, this study confirms the use of *Malva sylvestris*, *Solanum nigrum* and *Rosa damascena* in burn prescriptions in ITM.

Silver sulfadiazine cream is the most common topical product used for treatment of burn injuries. The antimicrobial efficacy of this agent is probably the main reason for its widespread use in burn wounds. However, delayed wound healing following treatment is the most important clinical adverse effect of silver topical agents which limits their long-term use, especially on broad wounds (2, 3). According to the current study, in order to achieve the best condition for wound healing in the shortest possible time, the concurrent use of PHC with SS is suggested during the early stages of burn treatment, while using PHC alone would be preferable for later stages of treatment period. Due to the angiogenic effect of the cream, diabetic ulcers and bed sore could be good candidates for future studies.

Acknowledgements

The authors wish to thank Tehran University of Medical Sciences and Traditional Medicine and Materia Medica Research Center, Shahid Beheshti University of Medical Sciences for laboratory support. The article was based on Ph.D. thesis of Traditional Pharmacy (Shirin Fahimi, No. 128), granted by School of Traditional Medicine, Shahid Beheshti University of Medical Sciences (No. 111).

Authors' Contributions

Shirin Fahimi performed the experimental procedures. Mohammad Abdollahi was pharmacology supervisor. Seyed Alireza Mortazavi was pharmaceutical consultant. Homa Hajimehdipoor was traditional medicine and pharmacognosy supervisor. Amir Hossein Abdolghaffari and Mohammad Amin Rezvanfar were pharmacology and histopathology coworkers, respectively.

References

- Ezzati A, Bayat M, Taheri S, Mohsenifar Z. Low-level laser therapy with pulsed infrared laser accelerates third-degree burn healing process in rats. J Rehabil Res Dev. 2009;46(4):543-54.
- 2. Upadhyay NK, Kumar R, Siddiqui MS, Gupta A. Mechanism of

Wound-Healing Activity of *Hippophae rhamnoides* L. Leaf Extract in Experimental Burns. *Evid Based Complement Alternat Med.* 2011;**2011**:659705.

- Khorasani G, Hosseinimehr SJ, Zamani P, Ghasemi M, Ahmadi A. The effect of saffron(*Crocus sativus*) extract for healing of seconddegree burn wounds in rats. *Keio J Med.* 2008;57(4):190–5.
- Chaudhari M, Mengi S. Evaluation of phytoconstituents of *Terminalia arjuna* for wound healing activity in rats. *Phytother Res.* 2006;20(9):799–805.
- 5. Avicenna. *The Canon of Medicine*. Beirut: Institute of Al-A'lami Li Al-Matbooat; 2005.
- Jorjani SE. Zakhirah-i Khvarazm'Shahi. Tehran: Bonyade Farhange Iran Press; 1976.
- Aghili Shirazi MH. Moalejat-e-Aghili. Tehran: Iran University of Medical Sciences, Research Institute for Islamic and Complementary Medicine; 2008.
- 8. Barros L, Carvalho AM, Ferreira IC. Leaves, flowers, immature fruits and leafy flowered stems of *Malva sylvestris*: a comparative study of the nutraceutical potential and composition. *Food Chem Toxicol*. 2010;**48**(6):1466-72.
- Gasparetto JC, Martins CA, Hayashi SS, Otuky MF, Pontarolo R. Ethnobotanical and scientific aspects of Malva sylvestris L.: a millennial herbal medicine. J Phanm Pharmacol. 2012;64(2):172–89.
- Aghili Shirazi MH. Makhzan-ul-Adviah. Tehran: Iran University of Medical Sciences, Research Institute for Islamic and Complementary Medicine; 2008.
- 11. Rhazes. *Al Havi (Liber Continent)* Tehran: Academy of Medical Sciences; 2005.
- Heo KS, Lee SJ, Lim KT. Cytotoxic effect of glycoprotein isolated from Solanum nigrum L. through the inhibition of hydroxyl radical-induced DNA-binding activities of NF-kappa B in HT-29 cells. Environ Toxicol Pharmacol. 2004;17(1):45–54.
- 13. Abas F, Lajis NH, Israf DA, Khozirah S, Umi Kalsom Y. Antioxidant and nitric oxide inhibition activities of selected Malay traditional vegetables. *Food Chem.* 2006;**95**(4):566–73.
- al-Baitar I. al-jāmi li-mufradāt al-adwiyawa al-aghdhiya. 1st edTehran: Iran University of Medical Sciences, Research Institute for Islamic and Complementary Medicine; 2008.
- Shamspur T, Mohamadi M, Mostafavi A. The effects of onion and salt treatments on essential oil content and composition of *Rosa* damascena Mill. Ind Crops Prod. 2012;37(1):451–6.
- Boskabady MH, Kiani S, Rakhshandah H. Relaxant effects of Rosa damascena on guinea pig tracheal chains and its possible mechanism(s). J Ethnopharmacol. 2006;106(3):377–82.
- 17. Aghili Shirazi MH. *Qarabadin-e-Kabir*. 1st ed. Qom: Rehabilitation Institute of Natural Medicine; 2011.
- 18. Britsh Pharmacopoeia. London: The Stationary Office; 2011.
- Hajimehdipoor H, Esmaeili S, Shekarchi M, Emrarian T, Naghibi F. Investigation of some biologic activities of Swertia longifolia Boiss. Res Pharm Sci. 2013;8(4):253–9.
- Bondet V, Brand-Williams W, Berset C. Kinetics and Mechanisms of Antioxidant Activity using the DPPH.Free Radical Method. *LWT* - Food Sci Technol. 1997;30(6):609–15.
- 21. Hajimehdipoor H, Naghibi F, Bandidarian A, Moazzeni Zehan H, Pirani A, Hamzeloo- Moghadam M. Evaluating the antioxidant and acetylcholinesterase inhibitory activity of three Centaurea species. *Res J Pharmacog.* 2014;**1**:33–7.
- Soberón JR, Sgariglia MA, Sampietro DA, Quiroga EN, Vattuone MA. Antibacterial activity of plant extracts from northwestern Argentina. J Appl Microbiol. 2007;102(6):1450–61.
- Kahkeshani N, Farahanikia B, Mahdaviani P, Abdolghaffari A, Hassanzadeh G, Abdollahi M, et al. Antioxidant and burn healing potential of *Galium odoratum* extracts. *Res Pharm Sci.* 2013;8(3):197-203.
- Ghosh S, Samanta A, Mandal NB, Bannerjee S, Chattopadhyay D. Evaluation of the wound healing activity of methanol extract of *Pedilanthus tithymaloides* (L.) Poit leaf and its isolated active constituents in topical formulation. *J Ethnopharmacol.* 2012;142(3):714-22.
- 25. Nayak BS, Pinto Pereira LM. *Catharanthus roseus* flower extract has wound-healing activity in Sprague Dawley rats. *BMC Complement Altern Med.* 2006;**6**:41.

www.SID.ir

- 26. Li A, Zhang Y, Lao L, Xin J, Ren K, Berman BM, et al. Serotonin Receptor 2A/C Is Involved in Electroacupuncture Inhibition of Pain in an Osteoarthritis Rat Model. *Evid Based Complement Alternat Med.* 2011;**2011**:619650.
- Thang PT, Patrick S, Teik LS, Yung CS. Anti-oxidant effects of the extracts from the leaves of *Chromolaena odorata* on human dermal fibroblasts and epidermal keratinocytes against hydrogen peroxide and hypoxanthine-xanthine oxidase induced damage. *Burns*. 2001;27(4):319–27.
- Oberyszyn TM. Inflammation and wound healing. Front Biosci. 2007;12(8-12):2993-9.
- Eming SA, Krieg T, Davidson JM. Inflammation in wound repair: molecular and cellular mechanisms. J Invest Dermatol. 2007;127(3):514–25.
- Nonato FR, Santana DG, de Melo FM, dos Santos GG, Brustolim D, Camargo EA, et al. Anti-inflammatory properties of rose oxide. Int Immunopharmacol. 2012;14(4):779–84.
- Chandran PK, Kuttan R. Effect of *Calendula officinalis* Flower Extract on Acute Phase Proteins, Antioxidant Defense Mechanism and Granuloma Formation During Thermal Burns. *J Clin Biochem Nutr.* 2008;43(2):58–64.
- Annan K, Houghton PJ. Antibacterial, antioxidant and fibroblast growth stimulation of aqueous extracts of *Ficus asperifolia* Miq. and *Gossypium arboreum* L., wound-healing plants of Ghana. J Ethnopharmacol. 2008;119(1):141-4.
- Kumari P, Yadav P, Verma PR, Kumar S, Arya A. A review on wound healing properties of Indian medicinal plants. *Ind J Fund Appl Life* Sci. 2013;3(1):220–32.
- 34. El SN, Karakaya S. Radical scavenging and iron-chelating activities of some greens used as traditional dishes in Mediterranean diet. *Int J Food Sci Nutr.* 2004;**55**(1):67–74.
- Conforti F, Sosa S, Marrelli M, Menichini F, Statti GA, Uzunov D, et al. *In vivo* anti-inflammatory and *in vitro* antioxidant activities of Mediterranean dietary plants. *J Ethnopharmacol*. 2008;**116**(1):144– 51.
- 36. Quave CL, Plano LR, Pantuso T, Bennett BC. Effects of extracts from Italian medicinal plants on planktonic growth, biofilm formation and adherence of methicillin-resistant *Staphylococcus aureus*. *J Ethnopharmacol*. 2008;**118**(3):418–28.
- de Souza GC, Haas AP, von Poser GL, Schapoval EE, Elisabetsky E. Ethnopharmacological studies of antimicrobial remedies in the south of Brazil. *J Ethnopharmacol.* 2004;**90**(1):135–43.
- Jimoh FO, Adedapo AA, Afolayan AJ. Comparison of the nutritional value and biological activities of the acetone, methanol

and water extracts of the leaves of Solanum nigrum and Leonotis leonorus. Food Chem Toxicol. 2010;48(3):964-71.

- Yassa N, Masoomi F, Rohani Rankouhi SE, Hadjiakhoondi A. Chemical Composition and Antioxidant Activity of the Extract and Essential oil of *Rosa damascena* from Iran, Population of Guilan. *DARU*. 2009;**17**(3):175-80.
- ozkan G. Note: Antioxidant and Antibacterial Activities of Rosa Damascena Flower Extracts. Food Sci Technol Int. 2004;10(4):277-81.
- Baydar NG, Baydar H. Phenolic compounds, antiradical activity and antioxidant capacity of oil-bearing rose (*Rosa damascena* Mill.) extracts. *Ind Crops Prod.* 2013;**41**:375–80.
- Hajhashemi V, Ghannadi A, Hajiloo M. Analgesic and Anti-inflammatory Effects of Rosa damascena Hydroalcoholic Extract and its Essential Oil in Animal Models. Iran J Pharm Res. 2010;9(2):163-8.
- Proestos C, Boziaris IS, Nychas GJE, Komaitis M. Analysis of flavonoids and phenolic acids in Greek aromatic plants: Investigation of their antioxidant capacity and antimicrobial activity. *Food Chem.* 2006;95(4):664–71.
- 44. Moreno S, Scheyer T, Romano CS, Vojnov AA. Antioxidant and antimicrobial activities of rosemary extracts linked to their polyphenol composition. *Free Radic Res.* 2006;**40**(2):223–31.
- 45. Seeram NP, Adams LS, Henning SM, Niu Y, Zhang Y, Nair MG, et al. *In vitro* antiproliferative, apoptotic and antioxidant activities of punicalagin, ellagic acid and a total pomegranate tannin extract are enhanced in combination with other polyphenols as found in pomegranate juice. *J Nutr Biochem.* 2005;16(6):360–7.
- Heinonen M. Antioxidant activity and antimicrobial effect of berry phenolics-a Finnish perspective. *Mol Nutr Food Res.* 2007;51(6):684-91.
- 47. Hajimehdipoor H, Adib N, Khanavi M, Mobli M, Amin GR, Hamzeloo Moghadam M. Comparative Study On The Effect Of Different Methods Of Drying On Phenolics Content And Antioxidant Activity of Some Edible Plants. *Indian J Pharm Sci Res.* 2012;**3**(10):Indian J Pharm Sci Res.
- Rivera-Arce E, Chavez-Soto MA, Herrera-Arellano A, Arzate S, Aguero J, Feria-Romero IA, et al. Therapeutic effectiveness of a *Mimosa tenuiflora* cortex extract in venous leg ulceration treatment. *J Ethnopharmacol.* 2007;**109**(3):523–8.
- Mendonca FA, Passarini Junior JR, Esquisatto MA, Mendonca JS, Franchini CC, Santos GM. Effects of the application of *Aloe vera* (L.) and microcurrent on the healing of wounds surgically induced in Wistar rats. *Acta Cir Bras.* 2009;24(2):150–5.