

# Combination Antioxidant Effect of Erythropoietin and Melatonin on Renal Ischemia-Reperfusion Injury in Rats

Nasser Ahmadiasl<sup>1</sup>, Shokofeh Banaei<sup>2\*</sup>, Alireza Alihemmati<sup>3</sup>

<sup>1</sup> Drug Applied Research Center, Tabriz University of Medical Sciences, Medical Faculty, Tabriz, Iran

<sup>2</sup> Department of Physiology, Tabriz University of Medical Sciences, Tabriz, Iran

<sup>3</sup> Department of Histology & Embryology, Tabriz University of Medical Sciences, Medical Faculty, Tabriz, Iran

## ARTICLE INFO

*Article type:*  
Original article

*Article history:*  
Received: May 10, 2013  
Accepted: Nov 2, 2013

*Keywords:*  
Antioxidant  
Erythropoietin  
Ischemia Reperfusion Injury  
Kidney  
Lipid Peroxidation  
Melatonin

## ABSTRACT

**Objective(s):** Renal ischemia reperfusion (IR) contributes to the development of acute renal failure (ARF). Oxygen free radicals are considered to be principal components involved in the pathophysiological tissue alterations observed during renal IR. The purpose of this study was to investigate the effect of co-administration of melatonin (MEL) and erythropoietin (EPO), potent antioxidant and anti-inflammatory agents, on IR-induced renal injury in rats.

**Materials and Methods:** Wistar albino rats were unilaterally nephrectomized and subjected to 45 min of renal pedicle occlusion followed by 24 hr reperfusion. MEL (10 mg/kg, IP) and EPO (5000 U/kg, IP) were administered prior to ischemia. After 24 hr reperfusion, following decapitation, renal samples were taken for the determination of malondialdehyde (MDA), superoxide dismutase (SOD), catalase (CAT), glutathione peroxidase (GPx) levels and histological evaluation. The level of urea was measured in serum samples.

**Results:** Ischemia reperfusion significantly increased urea, and MDA levels, and decreased CAT and SOD activities. Histopathological findings of the IR group confirmed that there was renal impairment in the tubular epithelium. Treatment with EPO and MEL markedly decreased urea level and increased SOD and GPx activities.

**Conclusion:** Treatment with EPO and MEL had a beneficial effect on renal IR injury. These results may show that the co-administration of MEL and EPO cannot exert more beneficial effects than either agent alone.

## ► Please cite this paper as:

Ahmadiasl N, Banaei Sh, Alihemmati A. Combination Antioxidant Effect of Erythropoietin and Melatonin on Renal Ischemia-Reperfusion Injury in Rats. Iran J Basic Med Sci; 2013; 16:1209-1216.

## Introduction

Ischemia (cessation of blood flow), followed by reperfusion (re-establishment of blood supply), causes serious damage to tissues and organs (1, 2). Ischemia compromises the continuous supply of oxygen required by tissues to survive and maintain their physiological function. Ischemia of kidney is a common problem during kidney transplantation, partial nephrectomy, cardiopulmonary bypass, or hydronephrosis leading to renal dysfunction and injury (3- 5). Also, when reperfusion is established, additional renal reperfusion injury occurs. This involves the development of oxidative stress via generation of superoxide anions ( $O_2^-$ ) (6). Generation of reactive oxygen species (ROS) such as  $O_2^-$  and hydroxyl radical (OH) as well as reactive nitrogen species (RNS) such as nitric oxide (NO) and peroxynitrite ( $OONO^-$ ) or the decline of antioxidant defense lead to oxidative stress, which plays a critical

role in the development of renal ischemia reperfusion (IR) injury and ischemic acute renal failure (ARF) (7).

The interaction of  $O_2^-$  with NO generates  $OONO^-$  that causes cellular injury via DNA strand breakage and nitration of tyrosine residues on proteins (8, 9).  $OONO^-$  can also nitrate and deactivate antioxidant enzymes such as superoxide dismutase (SOD), contributing to further renal IR injury by promoting oxidative stress (10, 11). Enzymatic antioxidant activity involves the removal of  $O_2^-$  and hydrogen peroxide ( $H_2O_2$ ) by catalase (CAT), glutathione peroxidase (GPx), and SOD. Excessive ROS generation and decreased antioxidant defense, or both, contribute to IR injury. ROS scavengers and antioxidants that remove ROS can protect against renal IR injury (12-15). ROS generated under physiological conditions are kept under control by

\*Corresponding author: Shokofeh Banaei. Department of physiology, Tabriz University of Medical Sciences, Tabriz, Iran. Tel: +98-411-3364664; email: S.banaei@arums.ac.ir

the action of antioxidant enzymes such as SOD, which rapidly dismutates  $O_2^-$ , as well as GPx, and CAT, which break down  $H_2O_2$ , the product of SOD, preventing the generation of damaging OH. However, during renal IR, accumulation of ROS and reductions in antioxidant enzyme expression and activities, lead to intensive damage to cellular components such as DNA, lipids and proteins. For example, endogenous SOD is rapidly depleted during renal IR, with the length of the ischemic period being the main factor (16-18). NO,  $OOONO^-$  and ROS, cause profound injury to renal cell structures, particularly those of the proximal tubular cell. A major result is ATP depletion, which contributes to renal cell dysfunction and damage. Cell death occurs via a combination of apoptosis or necrosis, depending on the level of oxidative stress (19). Furthermore, there is interdependency between lipid peroxidation and oxidative stress. Lipid peroxidation is a catalytic mechanism leading to oxidative destruction of cellular membranes. Lipid peroxidation related to IR injury-induced tissue damage and malondialdehyde (MDA) is an indicator of the rate of lipid peroxidation (20).

Erythropoietin (EPO) is a hypoxia-inducible hematopoietic factor, which is predominantly expressed in the kidney. It has multiple protective effects, such as antioxidant, antiapoptotic, angiogenic, and anti-inflammatory effects (21, 22). The biological effects of erythropoietin are mediated by binding to its specific cell surface receptor (EPOR), and the presence of functional EPOR in renal mesangial and tubular epithelial cells has pointed to a potential role for erythropoietin in the kidney (23, 24). One important effect of erythropoietin is reduction in apoptosis and oxidative stress (25). A recent research indicates that recombinant human EPO (rHuEPO) can provide impressive protection against IR injury of several tissues and organs including the brain, heart, liver, and lungs (26- 29). It is also revealed that renal EPO level was lowered after renal ischemia reperfusion (30).

Melatonin (N-acetyl-5-methoxytryptamine) is the major product of the pineal gland that functions as a regulator of sleep, circadian rhythm, and immune function. In addition, melatonin (MEL) has a potent ROS scavenging activity because of its capacity to act as an electron donor (31- 34). MEL and its metabolites have potent antioxidant/anti-inflammatory properties and have been proven to be highly effective in a variety of disorders linked to inflammation and oxidative stress (35- 37). MEL not only neutralizes RNS and ROS species, but also acts through stimulation of several antioxidant enzymatic systems and stabilizing cell membranes (38, 39). It activates several antioxidant enzymes including CAT, SOD, and GPx. In addition, it modulates the gene expression of several protective enzymes and reduces apoptosis and lipid peroxidation (32, 40).

Therefore, ROS were shown to contribute to the cellular damage induced by ischemia-reperfusion. The purpose of this study was to examine the co-administration effect of EPO and MEL in the reduction of injury induced by ROS in a rat model of renal ischemia-reperfusion using both biochemical and histological parameters.

## Materials and Methods

### Animals

In this study, 50 male Wistar Albino rats (weighing 200-300 g) were obtained from the Experimental Animal Research Center, Medical Faculty, Tabriz University, Tabriz, Iran. The rats were housed in a room with controlled temperature ( $21 \pm 2^\circ C$ ) and humidity ( $60 \pm 5\%$ ) in which a 12-12 hr light-dark cycle was maintained. They had free access to standard water and food. The study was approved by the University Ethics Committee.

### Surgery and experimental protocol

Under anesthesia (75 mg/kg ketamine hydrochloride and 8 mg/kg xylazine, IP), the rat was placed at right flank position. After minimal dissection under the last rib, right nephrectomy was performed and then, the incision was sutured. Before the ischemia, the mean arterial blood pressure (ABP) was recorded in rats using the tail-cuff method. Then, the rat was placed at left flank position, after minimal dissection under the last rib, left renal pedicle (artery and vein) was exposed. It was occluded by placing an atraumatic microvascular clamp for 45 min to induce ischemia and then subjected to reperfusion for 24 hr.

### Animal groups

The sham group (n=10) underwent only nephrectomy without occlusion. The other groups were as follows:

IR group	(ischemic control, n = 10)
MEL + IR group	(n = 10)
EPO + IR group	(n = 10)
EPO + MEL + IR group	(n = 10)

MEL (10 mg/kg; IP) or vehicle (1% alcohol in saline) was administered 10 min prior to ischemia. MEL (Sigma, St. Louis, MO, USA) was dissolved in absolute ethanol and then diluted in saline to give a final alcohol concentration of 1% ethanol. EPO (Neorecormon, Roche, Mannheim, Germany) was administered as a 5000 U/kg single dose IP, 20 min before ischemia.

### Biochemical analysis

Blood samples and left kidneys were obtained after 24 hr of reperfusion in each group. The left nephrectomy specimens were divided by a sagittal section into two halves. One part was frozen in liquid nitrogen and stored at  $-80^\circ C$  until assayed.

**Table 1.** Biochemical measurements after 24 hr of reperfusion

	Sham group	IR group	MEL+IR group	EPO+IR group	EPO+MEL+IR group
Urea(mg/dl)	62.11±20.95	143.00±57.58 <sup>a</sup>	102.37±17.91 <sup>b</sup>	97.37±21.93 <sup>b</sup>	115.00±22.87 <sup>c</sup>
MDA(nmol/mg protein)	5.51±1.26	7.51±0.75 <sup>a</sup>	6.52±0.92	6.17±1.08 <sup>b</sup>	5.73±0.75 <sup>be</sup>
SOD(U/mg protein)	3.94±0.49	3.25±0.35 <sup>c</sup>	4.32±0.19 <sup>d</sup>	4.10±0.40 <sup>d</sup>	4.20±0.41 <sup>de</sup>
GPx(U/mg protein)	0.76±0.08	0.70±0.08	0.84±0.05 <sup>d</sup>	0.82±0.06 <sup>d</sup>	0.83±0.08 <sup>de</sup>
CAT(k/mg protein)	0.23±0.07	0.11±0.06 <sup>c</sup>	0.11±0.03	0.18±0.06	0.17±0.09 <sup>e</sup>

<sup>a</sup>Significantly increased when compared with sham group,  $P < 0.05$

<sup>b</sup>Significantly decreased when compared with IR group,  $P < 0.05$ .

<sup>c</sup>Significantly decreased when compared with sham group,  $P < 0.05$

<sup>d</sup>Significantly increased when compared with IR group,  $P < 0.05$

<sup>e</sup>Not significant when compared with EPO+IR and MEL+IR groups,  $P > 0.05$

MDA: malondialdehyde; SOD: superoxide dismutase; GPx: glutathione peroxidase; CAT: catalase; EPO: erythropoietin; MEL: melatonin; IR: ischemia reperfusion

Afterwards, renal MDA levels, an end product of lipid peroxidation, GPx, CAT and SOD levels and antioxidant enzymes of these samples were measured. The blood samples were centrifuged at approximately 4000 g for 10 min. The urea level in the serum was determined to assess the renal function, using the Autoanalyser (Alcyon 300 USA).

#### Malondialdehyde assessment

MDA levels were measured using the thiobarbituric acid reactive substances (TBARS) method (41).

#### Glutathione peroxidase and Superoxide dismutase assessment

To measure cytosolic enzyme activity, the kidney samples were homogenized in 1.15% KCl solution. GPx activity was measured according to Paglia and Valentine using Randox (United Kingdom) (42). Tissue SOD was assayed by a spectrophotometric method based on the inhibition of a superoxide-induced reduced nicotinamide adenine dinucleotide (NADH) oxidation according to Paoletti *et al* (43).

#### Catalase

CAT activity was measured by the method of Aebi (44).

#### Histological evaluation

The other part of left renal tissues were fixed in 10% buffered-formalin solution, dehydrated in ascending grades of alcohol and embedded in paraffin. Sections of 5  $\mu$ m were taken, stained with hematoxylin-eosin (H-E), and examined under light microscope (Olympus BH-2, Tokyo, Japan) in a blinded manner by pathologist. Renal tissues were evaluated in terms of tubular lumen dilation, tubular

epithelial cell vacuolization, tubular epithelial cell degeneration, and interstitial inflammatory infiltration. Histological changes were scored on a 4-point scale: (-) none, (+) mild, (++) moderate, and (+++) severe damage.

#### Statistical analysis

All the data are presented as mean  $\pm$  standard deviation (SD). Evaluation of differences between groups was performed using one-way analysis of variance (ANOVA) with SPSS 19.0 software. A  $P$ -value of less than 0.05 was considered statistically significant.

#### Results

The effect of EPO and MEL on renal ischemia reperfusion injury was investigated in 45 min of renal ischemia followed by 24 hr reperfusion. Biochemical analysis results are outlined in Table 1 and the results of histological evaluation are shown in Table 2.

#### Effects of ischemia reperfusion

The urea level was significantly higher in the animals from IR group compared with those from sham group ( $P = 0.000$ ). The level of MDA in the IR group was significantly higher than that of the sham group ( $P = 0.002$ ). The level of SOD in the IR group was significantly lower than that of the sham group ( $P = 0.002$ ). The level of GPx in the IR group was lower than that of the sham group, but the difference was statistically insignificant ( $P > 0.05$ ). The level of CAT in the IR group was significantly lower than that of the sham group ( $P = 0.003$ ).

Histological examination of the kidneys showed that there were no histological changes in the sham group (Figure 1A). In the IR group, tubular lumen

**Table 2.** Tubulointerstitial changes in the kidney after 24 hr reperfusion (Hematoxylin and Eosin)

Groups	Tubular lumen dilation	Tubular epithelial cell vacuolization	Tubular epithelial cell degeneration	Interstitial inflammatory infiltration (mononuclear cell infiltration)
Sham	-	-	-	-
IR	+++	+++	+++	+++
MEL	+	-	+	-
EPO	++	++	++	+
EPO + MEL	+	-	+	-

A minimum of 10 fields for each kidney slide were examined and assigned for severity of changes using scores on a scale of: (-) none, (+) mild, (++) moderate, and (+++) severe damage. (n =7 for each group)





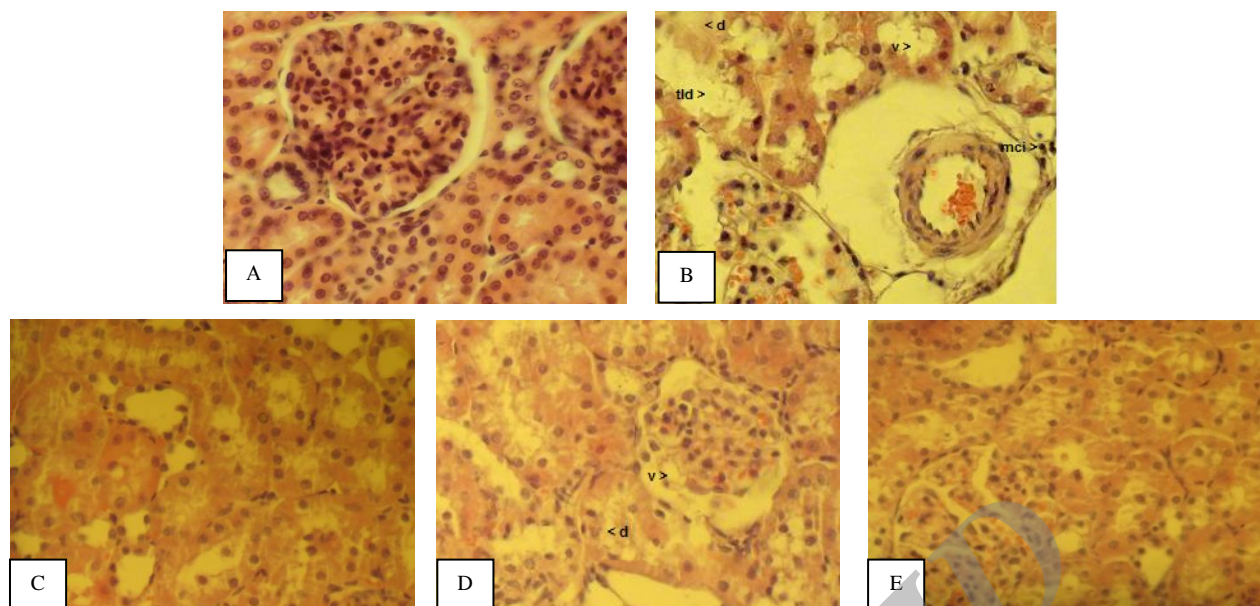

**Figure 1.** Histopathological evaluation of rat kidneys after 45 min ischemia followed by 24 hr reperfusion. Kidney sections are stained by hematoxylin and eosin (HE) and examined by a light microscope. (A) The normal renal tissue structure in the sham group. Healthy appearance of glomerular and tubular cells (40 × HE). (B) Tubular lumen dilation (tld), tubular epithelial cell vacuolization (v), tubular epithelial cell degeneration (d), and mononuclear cell infiltration (mci) in the IR group (40 × HE). (C) The normal renal tissue structure in the MEL group (40 × HE). (D) Vacuolization (v) and degeneration (d) in the EPO group (40 × HE). (E) The lower degree of vacuolization in the EPO + MEL group (40 × HE)

dilation, vacuolization, degeneration, and mononuclear cell infiltration were higher than those of the sham group (Figure 1B).

#### **Effects of melatonin on renal ischemia reperfusion**

Serum urea level in the MEL + IR group was significantly lower than that of the IR group ( $P < 0.05$ ). The level of MDA in the MEL + IR group was lower than that of the IR group, but the difference was statistically insignificant ( $P > 0.05$ ). The levels of SOD and GPx in the MEL + IR group were significantly higher than those of the IR group ( $P = 0.000$ ). The level of CAT in the MEL + IR group was slightly lower than that of the IR group, but the difference was statistically insignificant ( $P > 0.05$ ).

Melatonin pretreatment resulted in a marked attenuation of tubular lumen dilation, and tubular epithelial cell degeneration with absence of vacuolization and mononuclear cell infiltration induced by ischemia reperfusion (Figure 1C).

#### **Effects of erythropoietin on renal ischemia reperfusion**

Serum urea level in the EPO + IR group was significantly lower than that of the IR group ( $P = 0.007$ ). The level of MDA in the EPO + IR group was significantly lower than that in the IR group ( $P < 0.05$ ). The levels of SOD and GPx in the EPO + IR group were significantly higher than those of the IR group ( $P = 0.000$ ). The level of CAT in the EPO + IR group was higher than that of the IR group, but the difference was statistically insignificant ( $P = 0.05$ ). Erythropoietin pretreatment resulted in moderate tubular changes (Figure 1D).

#### **Effects of erythropoietin and melatonin on renal ischemia reperfusion**

In the EPO + MEL + IR group, the serum level of urea was lower than that of the IR group, but the difference was not statistically significant ( $P > 0.05$ ). The level of MDA in the EPO + MEL + IR group was significantly lower than that of the IR group ( $P = 0.003$ ). The levels of SOD and GPx in the EPO + MEL + IR group were significantly higher than those of the IR group ( $P = 0.000$ ). The level of CAT in the EPO + MEL + IR group was higher than that of the IR group, but the difference was not statistically significant ( $P > 0.05$ ).

EPO and MEL combination treatment resulted in a marked attenuation of tubular lumen dilation and tubular epithelial cell degeneration with absence of vacuolization and mononuclear cell infiltration induced by ischemia reperfusion. Therefore, combination therapy appears to have similar histological results as the melatonin treatment (Figure 1E).

#### **Discussion**

Renal IR is a common result of clinical procedures such as organ procurement, vascular surgery, or transplantation. Furthermore, renal IR injury is a leading cause of ARF, which is associated with high mortality rates. ARF is characterized by increased vascular resistance in the kidney, a low rate of filtration through the glomeruli, and tubular necrosis. These deleterious effects have been attributed to ROS generation during renal reperfusion (45, 46). The main sources of free radicals are nitric oxide synthase (NOS) and the

mitochondrial electron transport chain (47, 48). ROS alter the amount of mitochondrial oxidative phosphorylation, increase intracellular calcium, deplete ATP, and activate proteases, protein kinases, and phosphatases. Thus, ROS contribute to lethal cell damage. IR injury has been attributed to ROS-mediated lipid peroxidation, which can be measured by the level of its by-products such as MDA (49, 50).

Several experiments have revealed that renal ischemia is associated with lipid peroxidation, which is an autocatalytic mechanism causing oxidative destruction of cellular membranes, and this destruction can cause the production of reactive metabolites, toxicity and cell death (51). Lipid peroxidation, as a free radical generating system, has been proposed to be closely related to IR induced tissue injury and MDA is a good indicator of the degree of lipid peroxidation. In the present experiment, the levels of MDA are significantly increased by IR, which reflects increased lipid peroxidation due to increased oxidative stress. Erythropoietin significantly decreased the level of MDA, which shows that it decreased the amount of oxidative stress and subsequently lipid peroxidation. Consistent with our findings, Calapai *et al* (52) reported that EPO significantly decreased the level of MDA in brain tissue after cerebral IR in Mongolian gerbils. Ates *et al* (53) also demonstrated that EPO significantly decreased the level of MDA after right nephrectomy, clamping of the left renal pedicle, and reperfusion in rats. Our results show that melatonin causes a reduction in MDA production, indicating a reduction in lipid peroxidation and cellular damage. This protective effect of MEL may be in part mediated by scavenging the very reactive ONOO<sup>-</sup> and OH (54). We have found that the level of MDA was significantly decreased by EPO + MEL, which indicates that EPO and MEL co-administration decreased the magnitude of oxidative stress and lipid peroxidation, but this reduction was not significant compared with the other treated groups.

We have found that IR decreased the tissue levels of SOD, CAT, and GPx. Compatible with this finding, during IR and similar condition of oxidative stress, accumulation of ROS, reductions in antioxidant enzyme activities and expression or a combination of both cause profound injury to cellular components such as proteins, lipids and DNA. For example, endogenous SOD is rapidly depleted during renal IR, with the length of the ischemic period being a chief factor (16-18). Decreased tissue levels of SOD have been also reported in skeletal muscle damage induced by tourniquet IR method (55) and in cerebral IR damage (56). Atahan *et al* (55) proposed that overproduction of ROS during IR may cause a consumption and depletion of the endogenous antioxidant enzymes. Erythropoietin increased the tissue levels of SOD, GPx, and CAT. Consistent with our findings, Ates *et al*

(53) found that EPO increased the level of glutathione (GSH) after right nephrectomy, clamping of the left renal pedicle, and reperfusion in rats. Sakanaka *et al* (57) have also reported that EPO may increase the activity of antioxidant enzymes, such as CAT, GPx, and SOD in neurons. Our results show that MEL significantly increased the levels of SOD and GPx, exhibiting the ability of melatonin dual function as both a direct reactive oxygen species scavenger and an enhancer of antioxidative enzyme activities (58). MEL stimulates several antioxidative enzymes, such as GPx and SOD, which increase its efficiency as an antioxidant (38, 59). Furthermore, the metabolites of MEL, such as AFMK, 6-hydroxymelatonin, and N-acetyl-5-methoxykynuramine, are documented as efficient free radical scavengers (60-62). We have found that the levels of SOD, GPx and CAT increased by EPO + MEL, which indicates that EPO and MEL combination treatment stimulates antioxidative enzymes, but this stimulation was not significant compared with the other treatment groups.

Renal IR injury results in both glomerular and tubular dysfunctions (63). In our study, IR significantly increased urea level, suggesting an impaired glomerular function which was greatly reduced after EPO and MEL treatment. It is shown that the administration of EPO before ischemia attenuated the deterioration of renal function as a result of IR injury (53). Administration of a single dose of erythropoietin before the onset of ischemia produces a significant decrease in tubular damage, which was associated with a marked amelioration of kidney functional impairment as assessed by biochemical parameters (64). Also, it is shown that MEL affects cellular ion transportation and osmotic balance (65, 66). We explored that MEL highly improves the recovery of renal function and structure in this model, and the serum level of urea was decreased by EPO + MEL. Thus, it seems that EPO and MEL combination treatment has beneficial effects on IR-induced renal injury as indicated by lower level of urea, but this protective effect was reduced when compared with the other treatment groups.

In our study, histological evaluation showed that IR caused changes in tubules as shown by tubular lumen dilation, vacuolization, and degeneration. Renal IR also caused an increase in interstitial inflammatory infiltration. EPO treatment attenuated the histopathological changes associated with renal IR injury. Moreover, attenuating effect of EPO on the morphological changes in renal tissue caused by IR injury has been reported (67). Sener *et al* (68) reported that melatonin has protective effects on IR-induced renal injury and the histopathological changes are reversed by MEL treatment. Also, they proposed that melatonin appears to play a cytoprotective role in the kidney insulted by ischemia reperfusion. Supporting this proposal, we have found that MEL has protective effects on

tubular function. MEL severely attenuated the histopathological changes, nearly the normal renal tissue structure was preserved by melatonin pretreatment. This cytoprotective effect of MEL may be due to its powerful antioxidant properties. Also, EPO and MEL combination treatment reduced the histopathological changes in renal tissue caused by IR injury. Therefore, histological evaluation indicated that combination therapy appears to have similar histological results as the MEL treated group.

## Conclusion

In conclusion, ROS are considered to be the principal components involved in the pathophysiological tissue alterations observed during renal IR. Antioxidant defense systems including enzymatic antioxidant activities prevent ROS formation and scavenge ROS. The administration of EPO and MEL, which are known antioxidant agents, appears to have beneficial effects on IR-induced renal injury as indicated by lower degrees of the histopathological changes and renal dysfunction. However, combination therapy cannot exert more beneficial effects than either agent alone. It seems that MEL, with its potent antioxidant properties, merits consideration as a potential therapeutic agent in renal IR injury without any need to be used as a combination therapy. However, further studies are required to clarify the exact mechanisms mediating the effect of EPO and MEL combination therapy in renal IR injury.

## Acknowledgment

This study was financially supported by Drug Applied Research Center of Tabriz University of Medical Sciences, Tabriz, Iran. The paper was derived from PhD thesis of Shokofeh Banaei entitled "Effect of erythropoietin and melatonin on renal ischemia-reperfusion injury in rats".

## References

- Grace PA. Ischaemia-reperfusion injury. *Br J Surg*. 1994; 81:637-647.
- Anaya-Prado R, Toledo-Pereyra LH, Lentsch AB, Ward PA. Ischemia/reperfusion injury. *J Surg Res*. 2002; 105:248-258.
- McCombs PR, Roberts B. Acute renal failure following resection of abdominal aortic aneurysm. *Surg Gynecol Obstet*. 1979; 148:175-178.
- Troppmann C, Gillingham KJ, Benedetti E, Almond PS, Gruessner RW, Najarian JS, *et al*. Delayed graft function, acute rejection, and outcome after cadaver renal transplantation. The multivariate analysis. *Transplantation*. 1995; 59:962-968.
- Aronson S, Blumenthal R. Perioperative renal dysfunction and cardiovascular anesthesia: concerns and controversies. *J Cardio-thorac Vasc Anesth*. 1998; 12:567-586.
- Masztalesz M, Włodarczyk Z, Czuczejko J, Slupski M, Kedziora J. Superoxide anion as a marker of ischemia-reperfusion injury of the transplanted kidney. *Transplant Proc*. 2006; 38:46-48.
- Nath KA, Norby SM. Reactive oxygen species and acute renal failure. *Am J Med*. 2000; 109:655-678.
- Radi R, Beckman JS, Bush KM, Freeman BA. Peroxynitrite induced membrane lipid peroxidation: the cytotoxic potential of superoxide and nitric oxide. *Arch Biochem Biophys*. 1991; 288:481-487.
- Szabó C, Zingarelli B, O'Connor M, Salzman AL. DNA strand breakage, activation of poly-ADP ribosyl synthetase, and cellular energy depletion are involved in the cytotoxicity in macrophages and smooth muscle cells exposed to peroxynitrite. *Proc Natl Acad Sci USA*. 1996; 93:1753-1758.
- MacMillan-Crow LA, Crow J, Kerby J, Beckman JS, Thompson JA. Nitration and inactivation of manganese superoxide dismutase in chronic rejection of human renal allografts. *Proc Natl Acad Sci USA*. 1996; 93:11853-11858.
- Yamakura F, Taka H, Fujimura T, Murayama K. Inactivation of human manganese-superoxide dismutase by peroxynitrite is caused by exclusive nitration of tyrosine 34 to 3-nitrotyrosine. *J Biol Chem*. 1998; 273:14085-14089.
- Das DK, Maulik N. Antioxidant effectiveness in ischemia reperfusion tissue injury. *Methods Enzymol*. 1994; 233:601-610.
- Ikeda K, Negishi H, Yamori Y. Antioxidant nutrients and hypoxia/ischemia brain injury in rodents. *Toxicology*. 2003; 189:55-61.
- Rakotovo A, Berthonneche C, Guiraud A, de Lorgeril M, Salen P, de Leiris J, *et al*. Ethanol, wine, and experimental cardioprotection in ischemia/reperfusion: role of the prooxidant/antioxidant balance. *Antioxid Redox Signal*. 2004; 6:431-438.
- Glantzounis GK, Salacinski HJ, Yang W, Davidson BR, Seifalian AM. The contemporary role of antioxidant therapy in attenuating liver ischemia-reperfusion injury: a review. *Liver Transpl*. 2005; 11:1031-1047.
- Singh I, Gulati S, Orak JK, Singh AK. Expression of antioxidant enzymes in rat kidney during ischemia-reperfusion injury. *Mol Cell Biochem*. 1993; 125: 97-104.
- Davies SJ, Reichardt-Pascal SY, Vaughan D, Russell GI. Differential effect of ischaemia-reperfusion injury on anti-oxidant enzyme activity in the rat kidney. *Exp Nephrol*. 1995; 3:348-354.
- Conti M, Eschwege P, Ahmed M, Paradis V, Droupy S, Loric S, *et al*. Antioxidant enzymatic activities and renal warm ischemia: correlation with the duration of ischemia. *Transplant Proc*. 2000; 32:2740-2741.
- Chatterjee PK. Novel pharmacological approaches to the treatment of renal ischemia-reperfusion injury. *Naunyn Schmiedeberg's Arch Pharmacol*. 2007; 376:1-43.
- Kacmaz A, Polat A, User Y, Tilki M, Ozkan S, Sener G. Octreotide improves reperfusion-induced oxidative injury in acute abdominal hypertension in rats. *J Gastrointest Surg*. 2004; 8:113-119.
- Benjamin B, Ebert L, Bunn HF. Regulation of erythropoietin gene. *Blood*. 1999; 94: 1864-1877.
- Siren AL, Ehrenreich H. Erythropoietin - a novel concept for neuroprotection. *Eur Arch Psychiatry Clin Neurosci*. 2001; 251: 179-184.



23. Genc S, Koroglu TF, Genc K. Erythropoietin and the nervous system. *Brain Res.* 2004; 1000: 19–31.
24. Westenfelder C, Biddle DL, Baranowski RL. Human, rat and mouse kidney cells express functional erythropoietin receptors. *Kidney Int.* 1999; 55: 808–820.
25. Calo LA, Bertipaglia L, Pagnin E. Antioxidants, carnitine and erythropoietin. *G Ital Nefrol.* 2006; 34: 547–550.
26. Aluclu MU, Acar A, Guzel A, Bahceci S, Yaldiz M. Evaluation of erythropoietin effects on cerebral ischemia in rats. *Neuro Endocrinol Lett.* 2007; 28: 170–174.
27. Lipsic E, Schoemaker RG, van der Meer P, Voors AA, van Veldhuisen DJ, van Gilst WH. Protective effects of erythropoietin in cardiac ischemia: from bench to bedside. *J Am Coll Cardiol.* 2006; 48:2161–2167.
28. Sepodes B, Maio R, Pinto R, Sharples E, Oliveira P, McDonald M, et al. Recombinant human erythropoietin protects the liver from hepatic ischemia reperfusion injury in the rat. *Transpl Int.* 2006; 19:919–926.
29. Wu H, Ren B, Zhu J, Dong G, Xu B, Wang C, et al. Pretreatment with recombined human erythropoietin attenuates ischemia-reperfusion-induced lung injury in rats. *Eur J Cardiothorac Surg.* 2006; 29:902–907.
30. Plotnikov EY, Chupyrkina AA, Jankauskas SS, Pevzner IB, Silachev DN, Skulachev VP, et al. Mechanisms of nephroprotective effect of mitochondria-targeted antioxidants under rhabdomyolysis and ischemia/reperfusion. *Biochim Biophys Acta.* 2011; 1812: 77–86.
31. Poeggeler B, Saarela S, Reiter RJ, Tan DX, Chen LD, Manchester LC, et al. Melatonin: a highly potent endogenous radical scavenger and electron donor: new aspects of the oxidation chemistry of this indole accessed in vitro. *Ann NY Acad Sci.* 1994; 17: 419–420.
32. Reiter RJ, Tan DX, Osuna C, Gitto E. Actions of melatonin in the reduction of oxidative stress. A review. *J Biomed Sci.* 2000; 7: 444–458.
33. Reiter RJ, Tan DX, Pilar Terron M, Flores LJ, Czarnocki Z. Melatonin and its metabolites: new findings regarding their production and their radical scavenging actions. *Acta Biochim Pol.* 2007; 54: 1–9.
34. Tan DX, Chen LD, Poeggeler B, Manchester LC, Reiter RJ. Melatonin: a potent endogenous hydroxyl radical scavenger. *Endocr J.* 1993; 1: 57–60.
35. Carrillo-Vico A, Guerrero JM, Lardone PJ, Reiter RJ. A review of the multiple actions of melatonin on the immune system. *Endocrine.* 2005; 27:189–200.
36. Mayo JC, Sainz RM, Tan DX, Hardeland R, Leon J, Rodriguez C, et al. Anti-inflammatory actions of melatonin and its metabolites, N1-acetyl-N2-formyl-5-methoxykynuramine (AFMK) and N1-acetyl-5-methoxykynuramine (AMK), in macrophages. *J Neuroimmunol.* 2005; 165: 139–149.
37. Reiter RJ, Tan DX, Maldonado MD. Melatonin as an antioxidant: physiology versus pharmacology. *J Pineal Res.* 2005; 39: 215–216.
38. Rodriguez C, Mayo JC, Sainz RM, Antolin I, Herrera F, Martin V, et al. Regulation of antioxidant enzymes: a significant role for melatonin. *J Pineal Res.* 2004; 36:1–9.
39. Maldonado MD, Murillo-Cabezas F, Terron MP, Flores LJ, Tan DX, Manchester LC, et al. The potential of melatonin in reducing morbidity-mortality after craniocerebral trauma. *J Pineal Res.* 2007; 42:1–11.
40. Reiter RJ, Guerrero JM, Garcia JJ, Acuna-Castroviejo D. Reactive oxygen intermediates, molecular damage, and aging: relation to melatonin. *Ann NY Acad Sci.* 1998; 854: 410–424.
41. Kaya H, Sezik M, Ozkaya O, Dittrich R, Siebzehnruhl E, Wildt L. Lipid peroxidation at various estradiol concentrations in human circulation during ovarian stimulation with exogenous gonadotropins. *Horm Metab Res.* 2004; 36:693–695.
42. Paglia DE, Valentine WN. Studies on the quantitative and qualitative characterization of erythrocyte glutathione peroxidase. *J Lab Clin Med.* 1967; 70:158–169.
43. Paoletti F, Aldinucci D, Mocali A, Caparrini A. A sensitive spectrophotometric method for the determination of superoxide dismutase activity in tissue extracts. *Anal Biochem.* 1986; 154:536–541.
44. Aebi Y. Catalase *in vitro*. *Methods Enzymol.* 1984; 105:121–126.
45. Carden DL, Granger DN. Pathophysiology of ischemia reperfusion injury. *J Pathol.* 2000; 190:255–266.
46. Noiri E, Nakao A, Uchida K, Tsukahara H, Ohno M, Fujita T, et al. Oxidative and nitrosative stress in acute renal ischemia. *Am J Physiol Renal Physiol.* 2001; 281:F948–57.
47. Sekhon CS, Sekhon BK, Singh I, Orak JK, Singh AK. Attenuation of renal ischemia/reperfusion injury by a triple drug combination therapy. *J Nephrol.* 2003; 16:63–74.
48. Kevin LG, Novalija E, Stowe DF. Reactive oxygen species as mediators of cardiac injury and protection: The relevance to anesthesia practice. *Anesth Analg.* 2005; 101:1275–1287.
49. McCord JM. The evaluation of free radicals and oxidative stress. *Am J Med.* 2000; 108:652–659.
50. Hagiwara S, Koga H, Iwasaka H, Kudo K, Hasegawa A, Kusaka J, et al. ETS-GS, a New Antioxidant, Ameliorates Renal Ischemia-Reperfusion Injury in a Rodent Model. *J Surg Res.* 2011; 171:226–233.
51. Eschwege P, Paradis V, Conti M, Holstege A, Richet F, Detève J, et al. In situ detection of lipid peroxidation by-products as markers of renal ischemia injuries in rat kidneys. *J Urol.* 1999; 162:553–557.
52. Calapai G, Marciano MC, Corica F, Allegra A, Parisi A, Frisina N, et al. Erythropoietin protects against brain ischemic injury by inhibition of nitric oxide formation. *Eur J Pharmacol.* 2000; 401:349–356.
53. Ates E, Yalcin AU, Yilmaz S, Koken T, Tokyol C. Protective effect of erythropoietin on renal ischemia and reperfusion injury. *ANZ J Surg.* 2005; 75:1100–1115.
54. Reiter RJ, OH C-S, Fujimori O. Melatonin: its intracellular and genomic actions. *Trends Endocrinol Metab.* 1996; 7:22–27.
55. Atahan E, Ergun Y, Kurutas EB, Cetinus E, Guney Ergun U. Ischemia-reperfusion injury in rat skeletal muscle is attenuated by zinc aspartate. *J Surg Res.* 2007; 137:109–116.
56. Onem G, Aral E, Enli Y, Oguz EO, Coskun E, Aybek H, et al. Neuroprotective effects of L-carnitine and vitamin

- E alone or in combination against ischemia-reperfusion injury in rats. *J Surg Res.* 2006; 131:124-130.
57. Sakanaka M, Wen TC, Matsuda S, Masuda S, Morishita E, Nagao M, *et al.* *In vivo* evidence that erythropoietin protects neurons from ischemic damage. *Proc Natl Acad Sci USA.* 1998; 95:4635-40.
58. Li Z, Nickkholgh A, Yi X, Bruns H, Gross ML, Hoffmann K, *et al.* Melatonin protects kidney grafts from ischemia/reperfusion injury through inhibition of NF- $\kappa$ B and apoptosis after experimental kidney transplantation. *J Pineal Res.* 2009; 46:365-372.
59. Tomas-Zapico C, Coto-Montes A. A proposed mechanism to explain the stimulating effect of melatonin on antioxidative enzymes. *J Pineal Res.* 2005; 39:99-104.
60. Tan DX, Manchester LC, Burkhardt S, Sainz RM, Mayo JC, Kohen R, *et al.* N1-acetyl- N2-formyl-5-methoxykynuramine, a biogenic amine and melatonin metabolite, functions as a potent antioxidant. *FASEB J.* 2001; 15:2294-2296.
61. Guenther AL, Schmidt SI, Laatsch H, Fotso S, Ness H, Ressmeyer AR, *et al.* Reactions of the melatonin metabolite AMK (N1-acetyl-5-methoxykynuramine) with reactive nitrogen species: formation of novel compounds, 3-acetamidomethyl-6-methoxycinnoline and 3-nitro-AMK. *J Pineal Res.* 2005; 39:251-260.
62. Tan DX, Manchester LC, Terran MR. The molecule, many derivatives: a never-ending interaction of melatonin with reactive oxygen and nitrogen species. *J Pineal Res.* 2007; 42: 28-42.
63. Paller MS. Pathophysiologic mechanisms of acute renal failure. In: *Mechanisms of Injury in Renal Disease and Toxicity.* Goldstein RS. ed. Ann Arbor. CRC Press. 1994; pp. 3-13.
64. Spandou E, Tsouchnikas I, Karkavelas G, Dounousi E, Simeonidou C, Guiba-Tziampiri O, *et al.* Erythropoietin attenuates renal injury in experimental acute renal failure ischaemic/reperfusion model. *Nephrol Dial Transplant.* 2006; 21: 330-336.
65. Ramírez-Rodríguez G, Meza I, Hernández ME, Castillo A, Benítez-King G. Melatonin induced cyclic modulation of vectorial water transport in kidney-derived MDCK cells. *Kidney Int.* 2003; 63:1356-1364.
66. Burg MB. Molecular basis of osmotic regulation. *Am J Physiol.* 1995; 268:F983-996.
67. Sharples EJ, Patel N, Brown P, Stewart K, Mota-Philipe H, Sheaff M, *et al.* Erythropoietin protects the kidney against the injury and dysfunction caused by ischemia-reperfusion. *J Am Soc Nephrol.* 2004; 15:2115-2124.
68. Sener G, Sehirli AO, Keyer-Uysal M, Arbak S, Ersoy Y, Yegen BC. The protective effect of melatonin on renal ischemia-reperfusion injury in the rat. *J. Pineal Res.* 2002; 32:120-126.

Archive of SID