



Comparison of Phase Sensitive Inversion Recovery MRI with T2W-TSE and STIR in the Detection of Cervical Multiple Sclerosis Lesions

Hamed Naghibi¹, Babak Shekarchi^{1*}, Hamed Bagheri¹, Amir Reza Azimi² and Madjid Shakiba³

¹AJA Radiation Sciences Research Center, AJA University of Medical Sciences, Tehran, Iran

²MS Research Center, Neuroscience Institute, Tehran University of Medical Sciences, Tehran, Iran

³Advanced Diagnostic and Interventional Radiology Research Center, Tehran University of Medical Sciences, Tehran, Iran

*Corresponding author: AJA Radiation Sciences Research Center, AJA University of Medical Sciences, Tehran, Iran. Email: shekarchi.babak@yahoo.com

Received 2018 September 08; Revised 2019 February 16; Accepted 2019 April 07.

Abstract

Background: Multiple sclerosis (MS) is a chronic inflammatory disease of the central nervous system that causes demyelination or loss of myelin in the white and gray matter of the brain and spinal cord.

Objectives: In the current study, the phase sensitive inversion recovery (PSIR) sequence was compared with the other sequences (T2-weighted (T2W), short tau inversion recovery (STIR)) to represent the number and conspicuity of the lesions.

Patients and Methods: In this study, 35 MS patients were referred to the imaging center for MRI of the cervical spine. In the sagittal view, T2 weighted turbo spin echo (T2TSE), STIR, and PSIR and in the axial view, T2 TSE, and PSIR sequences were compared. The sequences were compared regarding the number of lesions and conspicuity. P value < 0.05 was considered statistically significant.

Results: In sagittal view MRIs, mean plaque number in T2TSE, STIR and PSIR were 1.7 ± 1.1 , 3.5 ± 1.4 , and 3.4 ± 1.4 , respectively (P < 0.001; PSIR and STIR were greater than T2TSE but their difference was not statistically significant). Regarding comparison of imaging conspicuity, most of the plaques in PSIR showed good resolution (75%). In fact, the highest conspicuity of plaques was detected in PSIR (P < 0.001). In axial view MRIs, comparing mean plaque count and conspicuity of lesions, PSIR showed better results than T2TSE (P < 0.001).

Conclusion: PSIR sequence showed high sensitivity and precision in the detection of plaques in the cervical spine. PSIR sequence is efficient as a complementary sequence in evaluating the cervical lesions of MS patients. It could increase the diagnostic accuracy in these patients.

Keywords: Multiple Sclerosis, Cervical, MRI, PSIR

1. Background

Multiple sclerosis (MS) is a chronic inflammatory disease of the nervous system that causes demyelination of the white and grey matter in both the brain and the spinal cord. This is the most common reason of neurological deficit of the nervous system in young people around the world. MS comprises 1.14% of the reported nervous system diseases (1-3).

Lesions in the cervical spine are usually together with brain lesions. In 15 to 20 percent of the cases, without observing brain lesions, the lesion could be seen in the cervical spine. According to McDonald criteria, it is important to observe cervical plaques in MS patients because this rules out other diseases. Besides, there is a direct relationship between cervical lesions and patient disability. Therefore, both for accurate MS detection and prognosis of the disease period, delineation of the cervical lesions is crucial (3, 4).

According to epidemiologic studies were done, in 70% of MS patients, the cervical spine is involved. Spinal (cervical, thoracic or lumbar) MS lesions show low enhancement in MRI with contrast and rarely demonstrate high enhancement compared to brain plaques. Therefore, sequences without contrast have an important role in the diagnosis of these lesions (1, 5).

Magnetic resonance imaging is a valuable tool to provide information about the lesions including number, location, and inflammation. Multiple MRI sequences have been developed to improve visualization of MS lesions (6, 7). Common sequences for detection of plaques in the cervical spine include T2 weighted (T2W) and short tau inversion recovery (STIR) that usually have high sensitivity for delineation of inflammatory lesions. Based on the similarity between MS plaques and other inflammatory lesions, and the fact that artifacts in the cervical are more likely to happen especially due to motion artifact from heart move-

ment, breathing, swallowing and also blood circulation in the large vessels in the neck region. Therefore, using optimized and advanced sequences to increase the conspicuity of images and improve the diagnostic accuracy is necessary (8, 9).

Recent studies that have been carried out on phase sensitive inversion recovery (PSIR) sequence in depicting lesions in the cortex and white brain matter show the impressive role of PSIR sequence in exposing more plaques and brain involvement in MS patients compared to routine sequences (10-12). So far, there have not been many studies that have evaluated the role of PSIR sequence in the assessment of MS lesions of the cervical spine. Regarding the characteristics of PSIR sequence in differentiating between lesions and the normal brain and spine parenchyma (13), it seems that utilizing this sequence may be beneficial in detecting MS plaques in the cervical spine.

2. Objectives

In this study, PSIR sequence was compared with other conventional sequences (T2W, STIR) regarding the number and conspicuity of the lesions. Whether PSIR sequence could improve the diagnostic accuracy for cervical plaques in MS patients was assessed.

3. Patients and Methods

3.1. Study Population

Thirty five (eight male and 27 female) MS patients (age, 18 - 50 years; mean, 35 years) who were randomly introduced by a neurologist to the MRI center for cervical MRI scans were enrolled in the study. Twenty-two of these patients were relapsing-remitting multiple sclerosis (RRMS), 10 were secondary-progressive MS (SPMS) and three were primary-progressive MS (PPMS). We excluded patients with contraindications to MRI examination (e.g., aneurysmal clips and cardiac pacemakers), claustrophobic patients, and patients whom their final diagnosis was not multiple sclerosis. Cases with technical problems in image acquisition that would ruin the whole image quality were excluded from the study.

3.2. Ethics Issues

All steps of the imaging procedure and the role of this complementary and important sequence were explained to the patients. Written informed consent was obtained from all patients. The ethics committee approved the study and we took the institutional review board approval before the study.

3.3. MRI Imaging Acquisition

All MRI studies were performed on a 1.5T MR imaging scanner (symphony; Siemens, Erlangen, Germany). The imaging protocol included sagittal (T2W TSE, STIR, PSIR) and axial (T2W TSE, PSIR) images. Image parameters are demonstrated in Table 1. No contrast injection and sedation or anesthesia was required. The patients were examined in supine, head-first position with a special head-neck coil. In order to prevent movement of the patient's head and neck, special stabilizer pads were used. First, routine imaging of the cervical spine and then axial and sagittal planes with T2 weighted Turbo spin echo (T2W TSE), STIR and PSIR sequences were performed. All sequence steps were similar and characteristic parameters including field of view (FOV), matrix, voxel size and thickness was done equal slices.

According to the inherent characteristic of PSIR sequence that is based on sensitivity to phase protons to produce images. As a result, its grayscale criteria has a bigger amplitude. This means that a bigger amplitude of black, white and grey colors is assigned to each pixel according to the received signal intensity. Therefore, differences between the signals of every pixel finally lead to reconstruction of images and increases their resolution and contrast (14).

3.4. Image Analysis

All images were analyzed by a neuroradiologist. The reader was blinded to any image identification, and to the patients' clinical data. Patients' names were covered. In addition, we randomly ordered the image assessments; i.e., different sequences of patients were not assessed successively. For example, the reviewer assessed the STIR of patient 10, then assessed the PSIR of patient 16.

In the sagittal plane, T2W TSE, STIR, and PSIR, and in the axial plane, T2W TSE and PSIR were compared. All plaques that existed between vertebrae C2 and T3 were evaluated.

3.4.1. Number of Lesions

In each sequence, the number of plaques were defined for each patient and then the sequences were compared in order to determine which sequence shows a higher plaque count.

3.4.2. Lesion Conspicuity

Assessing the resolution of the lesion is considered as detecting the lesion and differentiating it from the surrounding normal tissue that could be assessed qualitatively by a neuroradiologist. For assessment of sequence imaging quality, we asked the neuroradiologist to rate the conspicuity of each lesion subjectively based on his previous experience in a three level scale of good, moderate and

Table 1. Sequence Description and Parameters Used in This Study

Sequence	Plane	FOV, mm	Matrix	Thickness, mm	Phase direction	TR, ms	TE, ms	TI, ms	No. of signals acquired	Acquisition time, min:sec
PSIR	Sagittal	240	320 × 256	3	A-P	2200	10	400	2	2:53
STIR	Sagittal	240	320 × 256	3	A-P	3000	13	150	2	1:39
T2W TSE	Sagittal	240	320 × 256	3	A-P	2800	120	-	3	2:03
PSIR	Axial	220	320 × 256	4	A-P	2900	10	400	2	3:40
T2W TSE	Axial	220	320 × 256	4	A-P	3500	120	-	3	2:37

Abbreviations: A, anterior; FOV, field of view; P, posterior; PSIR, phase sensitive inversion recovery; STIR, short tau inversion recovery; TE, echo time; TI, inversion time; TR, repetition time; TSE, turbo spin echo

poor. If all the patient's lesions showed good conspicuity, the imaging conspicuity was rated as good and if at least one lesion was rated as moderate or poor, then the imaging conspicuity was rated as moderate or poor, respectively.

3.5. Statistical Analysis

Non parametric dependent methods (Friedman & Wilcoxon tests) were used for comparing the number of plaques and contrast of the plaques between different sequences. These were calculated separately in both sagittal and axial planes and were expressed as singular-value decomposition (SVD), Mean and Median. The Statistical Package for Social Sciences version 24 (IBM Corp. Released 2016. IBM SPSS Statistics for Windows, Version 24.0. Armonk, NY: IBM Corp) was used for statistical analysis. P value less than 0.05 was considered significant.

4. Results

Totally, 35 patients were enrolled in the study. The mean age of the patients was 35 years (range: 18 - 50) and 30 (85%) were female. For all patients, sagittal and axial views were obtained. The STIR sequence was not conducted in axial view images. To compare the sequences, we performed the analyses in sagittal and axial views separately (in patients with axial view, we had the data on T2W TSE and PSIR sequences and the comparisons were done between these two sequences, but in sagittal view MRIs, all three sequences were compared).

4.1. Sagittal View

In sagittal view MRIs, the mean plaque number in T2W TSE, STIR and PSIR were 1.7 ± 1.1 (range: 0 - 4), 3.5 ± 1.4 (range: 1 - 8), and 3.4 ± 1.4 (range: 1 - 7), respectively ($P < 0.001$). Among 35 patients, two had a similar plaque number in PSIR and T2W TSE (5.7%), while the other 33 patients showed more plaques in PSIR compared to T2W TSE (94.3%; mean difference of plaque number, 1.7 ± 0.8 ; range,

0 - 3). Comparing STIR and T2W TSE showed a similar profile in which two had a similar plaque number in STIR and T2W TSE (4.7%), while the other 33 patients showed more plaques in STIR compared to T2W TSE (94.3%; mean difference of plaque number, 1.9 ± 1 ; range, 0 - 5). Comparing two sequences of PSIR and STIR showed 17 patients had an equal plaque number in two sequences (48.6%), 12 showed more plaques in STIR (34.3%) (Figure 1) and six showed more plaques in PSIR (17.1%) (Figure 2). The mean difference of plaque number was 0.2 ± 0.9 (range -2 - 2) (Table 2). Pairwise comparison between these three sequences showed statistically higher plaques in STIR and PSIR sequences in comparison to T2W TSE (both $P_s < 0.001$), while the difference between PSIR and STIR was not statistically significant ($P = 0.3$) (Table 2). Intra-class correlation coefficient (ICC) of three sequences for plaque number was 0.89 (95% confidence interval [CI] = 0.81 - 0.94, $P < 0.001$).

Regarding comparison of imaging conspicuity of plaques between these three sequences in the sagittal view, as we could not show any plaque in T2W TSE in three patients, there were 32 patients to simultaneously compare these three sequences between. We classified the plaque conspicuity in three situations of poor, moderate and good and encoded them as 1 - 3 in an ordinal variable. Statistical analysis of conspicuity showed a significant difference between these three sequences ($P < 0.001$). Comparing two sequences of PSIR and T2W TSE showed that two patients had similar imaging conspicuity (6.3%). These two patients showed similar plaque number in these two sequences, while the other 30 patients showed better imaging conspicuity in PSIR than T2W TSE (93.7%). Comparing two sequences of STIR and T2W TSE showed one patient had better conspicuity in T2W TSE (3.1%), four patients showed similar imaging conspicuity (12.5%), and 27 patients showed better conspicuity in STIR than T2W TSE (84.4%). Comparing the image conspicuity between PSIR and STIR showed two patients had better conspicuity in STIR (6.3%), 10 patients showed similar conspicuity in both sequences (31.3%), and 20 patients had better conspicuity in

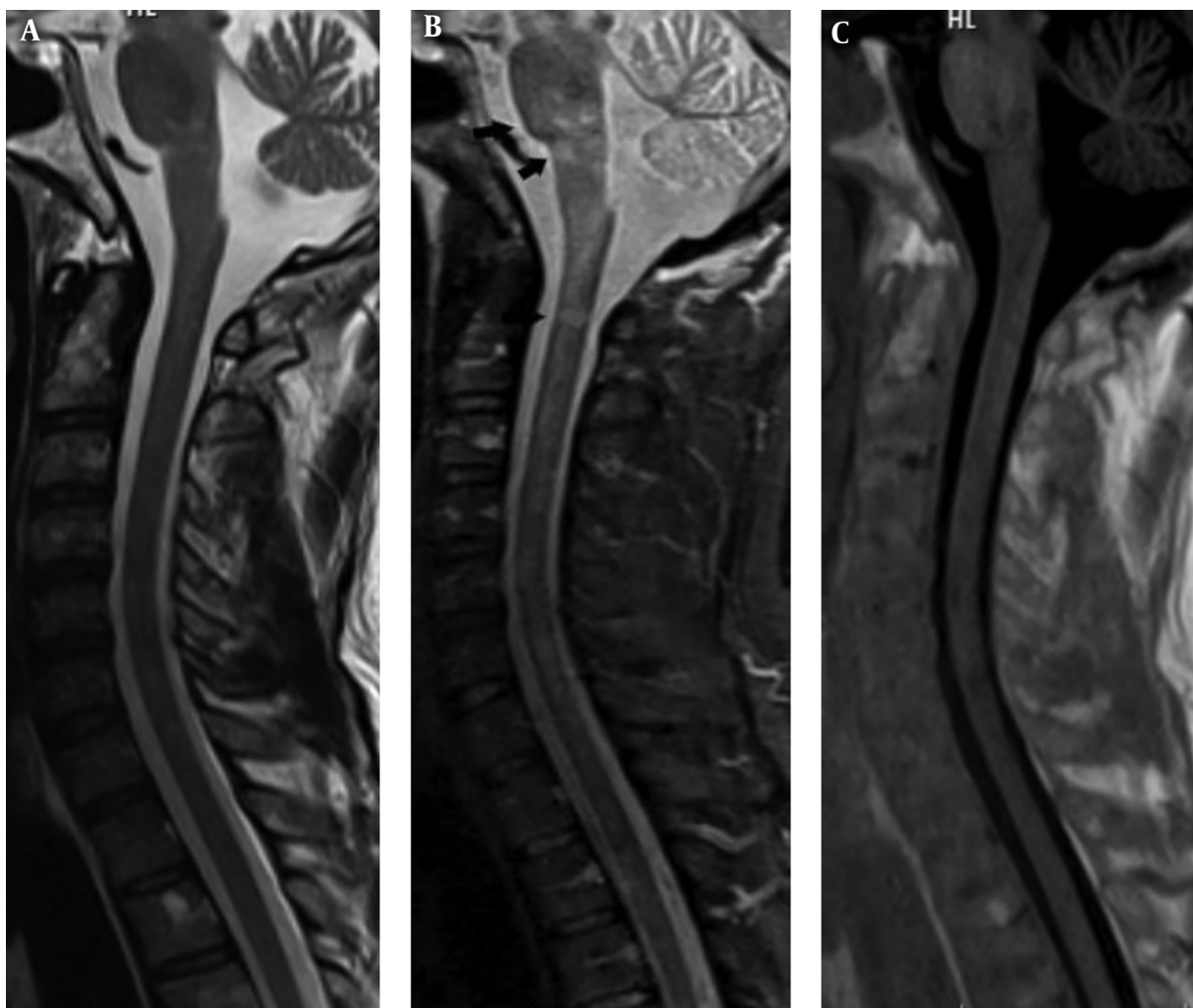

Figure 1. A 32-year-old woman with relapsing remitting multiple sclerosis (RRMS) who had a neurological attack. Sagittal images in T2 weighted turbo spin echo (T2W TSE) (A), short tau inversion recovery (STIR) (B) and phase sensitive inversion recovery (PSIR) (C) sequences have been shown. The patient has plaques in the pons, medulla oblongata and at the level of C2 that are not visible on PSIR and T2W TSE images, while it is delineated in STIR sequence (black arrows). Note the better lesion count in STIR compared to other sequences in this case.

PSIR than STIR (62.5%). The best imaging conspicuity was seen in PSIR and the lowest conspicuity was seen in T2W TSE (Figure 3). The imaging conspicuity of STIR sequence was better than T2W TSE, while it was lower than PSIR in all pairwise comparisons. P values were ≤ 0.001 (Table 3).

4.2. Axial View

In axial view MRIs, the mean plaque number in T2W TSE and PSIR were 2.4 ± 2.1 (range: 1 - 10) and 3.7 ± 2.5 (range: 1 - 12) respectively ($P < 0.001$). Totally, 26 patients showed more plaque in PSIR than T2W TSE (74.3%) (Figure 4) while the other 9 patients showed similar plaques in T2W TSE and PSIR sequences (25.7%) (mean difference of plaque number was 1.3 ± 1 ; range 0 - 3). Regarding comparison of image

conspicuity between these two sequences, the conspicuity of PSIR was better than T2W TSE ($P < 0.001$) (Figure 5) and in fact, in 30 patients the conspicuity of PSIR was better (85.7%) while in 5 patients, qualities were similar in both sequences (14.3%) (Table 4). Intra-class correlation coefficient (ICC) of two sequences for plaque number was -0.14 (95% CI = $-1.3 - 0.42$, $P = 0.65$).

All statistical analyses were repeated in RR and SP MS subtypes. There were no differences in the statistical difference pattern in various MS subtypes. Analysis in PP subgroup was not performed because the sample size in this subgroup was three, which was too small for statistical analysis.

Table 2. Comparison of Three MRI Sequences Regarding Plaque Number in Sagittal View

Plaque number	Mean \pm SD of plaque No.	Range	Total plaque counts in all patients	Comparison of plaque number						
				All three sequences	PSIR vs. T2W TSE		STIR vs. T2W TSE		PSIR vs. STIR	
					P	Mean difference	P	Mean difference	P	Mean difference	P
T2WTSE	1.7 \pm 1.1	0 - 4	59	< 0.001	1.7	< 0.001	1.9	< 0.001	0.2	0.3
STIR	3.5 \pm 1.4	1 - 8	124							
PSIR	3.4 \pm 1.4	1 - 7	118							

Abbreviations: PSIR, phase sensitive inversion recovery; SD, standard deviation; STIR, short tau inversion recovery; TSE, turbo spin echo.

Table 3. Comparison of Three MRI Sequences Regarding Image Conspicuity in Sagittal View^a

Imaging conspicuity	No. (%)	Comparison of plaque imaging conspicuity (P values)			
		All three sequences	PSIR vs. T2W TSE	STIR vs. T2W TSE	PSIR vs. STIR
T2WTSE		< 0.001	< 0.001	< 0.001	< 0.001
Poor	29 (90.6)				
Moderate	3 (9.4)				
Good	0				
STIR					
Poor	3 (9.4)				
Moderate	23 (71.9)				
Good	6 (18.8)				
PSIR					
Poor	1 (3.1)				
Moderate	7 (21.9)				
Good	24 (75)				

Abbreviations: PSIR, phase sensitive inversion recovery; SD, standard deviation; STIR, short tau inversion recovery; TSE, turbo spin echo.

^aPSIR conspicuity better than STIR and T2W TSE, STIR conspicuity better than T2W TSE

Table 4. Comparison of Two MRI Sequences Regarding Plaque Number and Imaging Conspicuity in Axial View

	Plaque number					Imaging conspicuity, No. (%)			
	Mean \pm SD	Range	Total plaque counts in all patients	Mean difference	P value	Poor	Moderate	Good	P value
T2WTSE	2.4 \pm 2.1	1 - 10	83	1.3 \pm 1	0.004	23 (65.7)	12 (34.3)	0	< 0.001 ^a
PSIR	3.7 \pm 2.5	1 - 12	126			0	13 (37.1)	22 (62.9)	

Abbreviations: PSIR, phase sensitive inversion recovery; SD, standard deviation; TSE, turbo spin echo.

^aPSIR conspicuity better than T2W TSE.

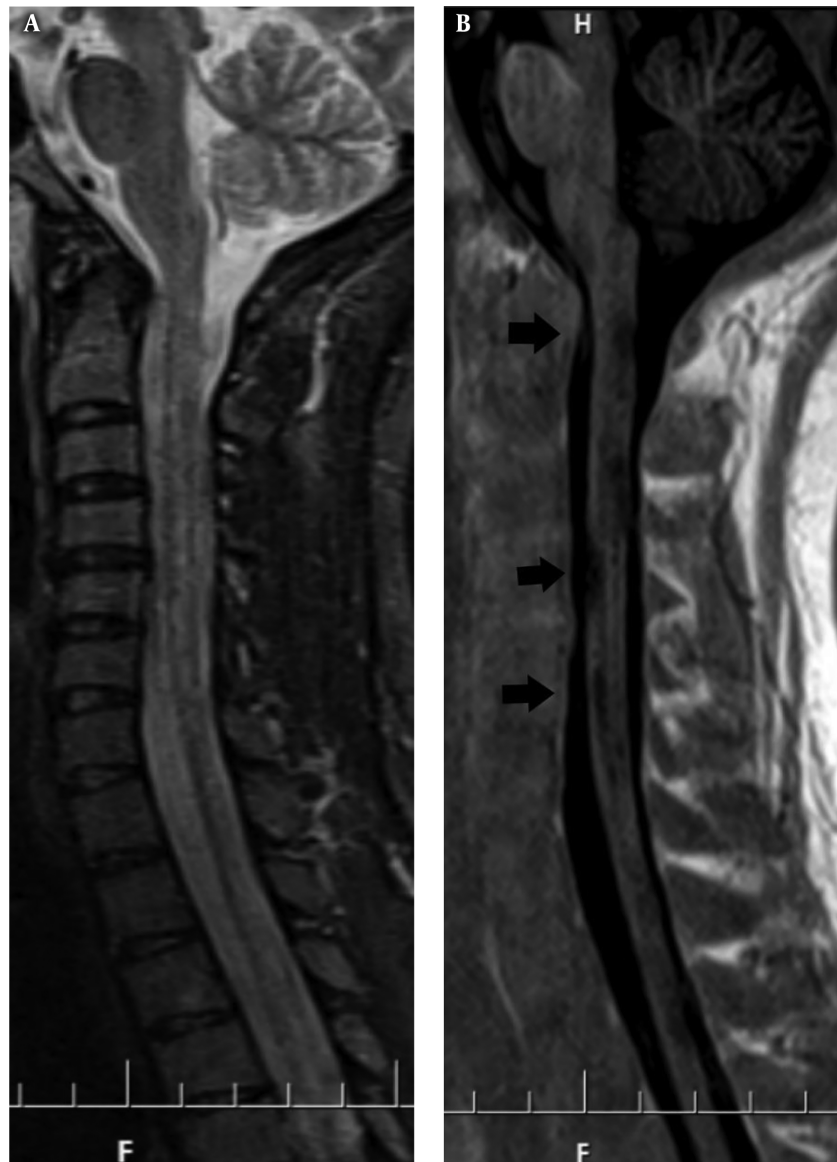

Figure 2. A 28-year-old female patient who is a known case of relapsing remitting multiple sclerosis (RRMS) on follow up. Sagittal short tau inversion recovery (STIR) image shows subtle high signal intensity (dirty white matter) without delineation local lesions at the cord (A). Sagittal phase sensitive inversion recovery (PSIR) shows multiple local hypointense lesions at the level of C2 - T2 (black arrows) (B). The lesions could be seen in a poor conspicuity in STIR, while in PSIR, it is better detected.

5. Discussion

Nowadays, despite development of MRI diagnostic techniques including magnetic resonance spectroscopy (MRS) and diffusion tensor imaging (DTI) in MS patients, routine MRI sequences have the key role in the diagnosis of MS and clinically isolated syndrome (CIS) (15).

STIR sequence is more sensitive in representing cervical plaques compared to routine sequences because of the steady fat signal suppression. The new MRI imaging se-

quence (PSIR) that acts based on reconstruction of phase sensitivity that eliminates cerebrospinal fluid (CSF) signals has been mentioned in new studies as a highly sensitive technique for delineation of cervical lesions in MS patients (16, 17).

Demyelinating diseases refer to a group of disorders of the nervous system that are significant as a result of the high prevalence and severe disability of this disease. Multiple sclerosis disease as the most common disease in this group leads to decrease in the patient's ability and causes

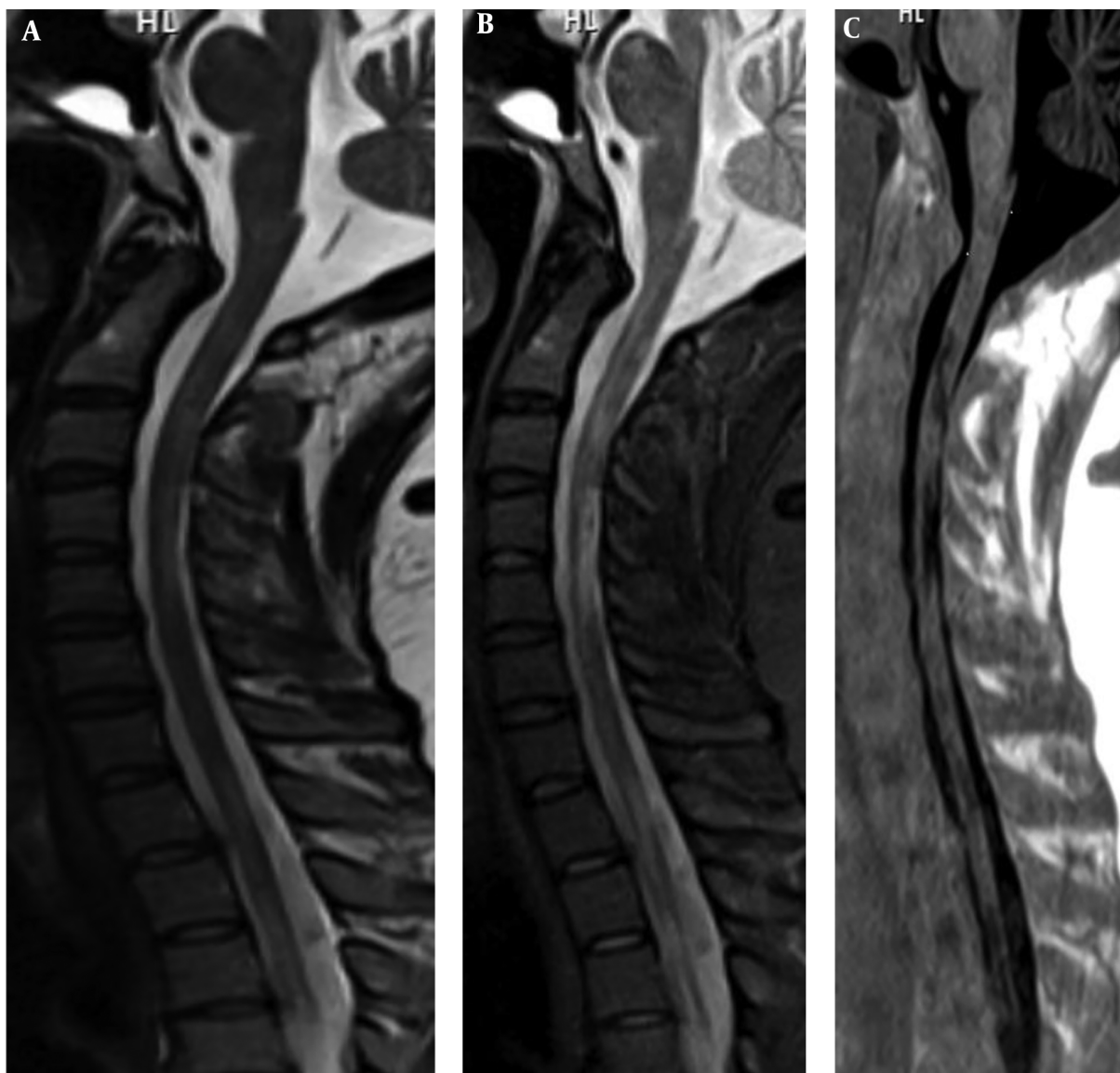

Figure 3. A 32-year-old male patient with secondary progressive multiple sclerosis (SPMS) who presented with tingling, numbness and weakness of both lower limbs. Sagittal T2 weighted turbo spin echo (T2W TSE) (A), short tau inversion recovery (STIR) (B) and phase sensitive inversion recovery (PSIR) (C) images show multiple MS plaques extending from C2 to T3. They display bright signal intensity (SI) on T2W TSE and STIR and low SI on PSIR. Note that lesions have more conspicuity in PSIR than STIR and T2 W images.

other problems for the patient. Early diagnosis and treatment of the disease is important. MRI as the diagnostic tool has a significant role in the early diagnosis of this disease (18, 19).

In the past, MRI was only performed on the brain of MS patients. Therefore, in many cases with neurological disorders, the brain was normal and no plaques were detected. Consequently, the spine, specifically the cervical spine was evaluated in suspicious patients with clinical symptoms. It was concluded that in many patients, the neurological

deficit was related to cervical lesions. Cervical lesions are mostly difficult to detect because of their small size and the low contrast between the lesion and the surrounding normal tissue. Cervical plaques have direct correlation with motor and sensory activity of the upper and lower extremity and also the speed of processing and transforming orders from the brain to other organs of the body (1, 20). So, the number and size of the detected plaques could be used as a marker for assessing the progress and activity of the disease.

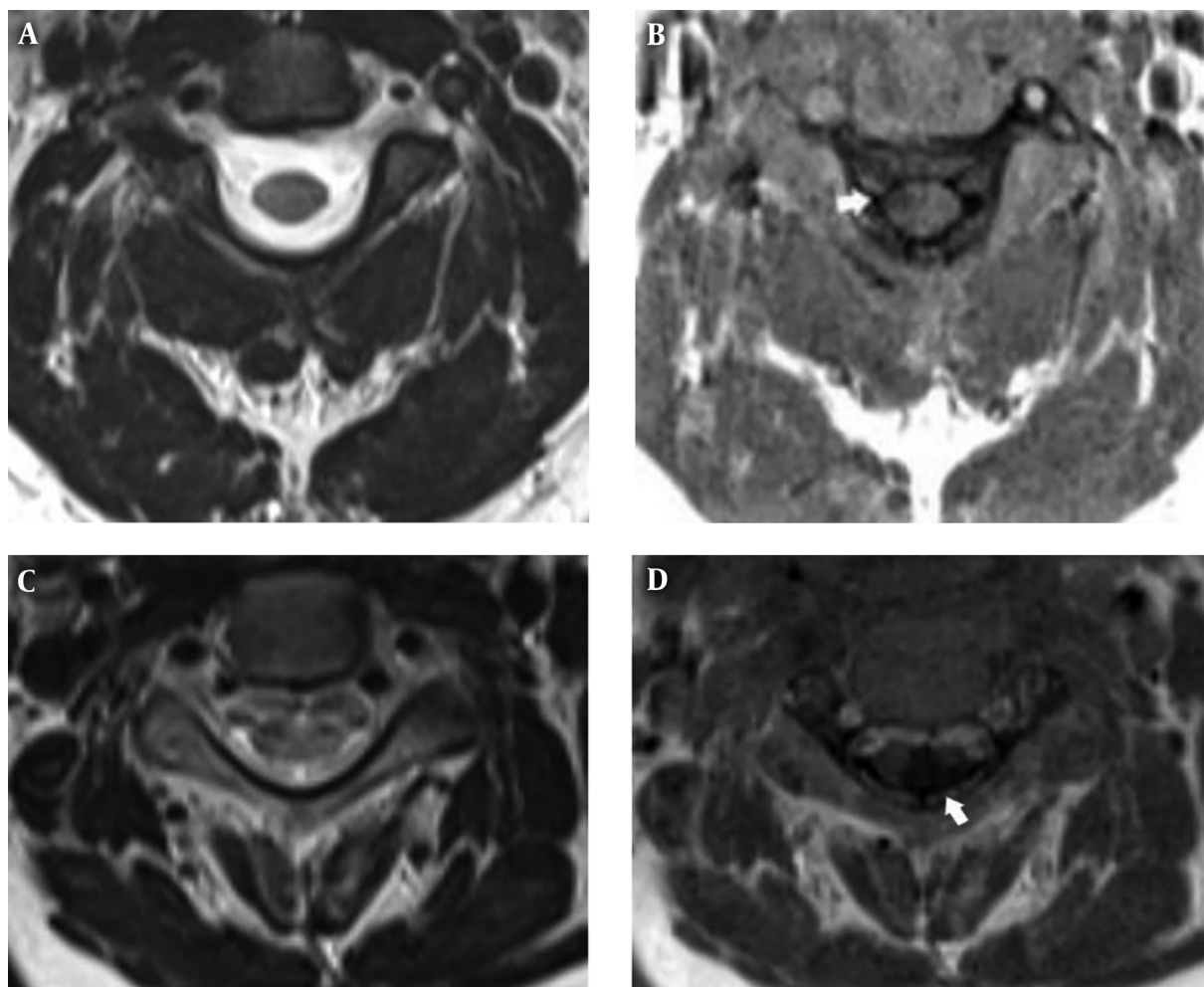

Figure 4. A 36-year-old woman with relapsing-remitting multiple sclerosis (RRMS) and upper extremity weakness (A and B). A 32-year-old man with secondary-progressive MS (SPMS) and upper and lower extremity paresthesia (C and D). Axial T2 weighted turbo spin echo (T2W TSE) (A and C). Axial phase sensitive inversion recovery (PSIR) (B and D). MS plaques are seen in PSIR sequence (white arrows) (B and D). No sign of plaques is detected in T2W TSE (A and C).

Current MRI sequences that are used to evaluate lesions in the cervical spine include STIR, T2W and T1W before and after injection. These sequences were not able to diagnose and define all lesions (20). A lot of effort was made to improve and develop sequences. Recently, T1W PSIR has been suggested for detection of cervical spine lesions and studies have been carried out on this issue (16, 17).

In this study, cervical imaging was performed with PSIR, STIR, and T2W TSE sequences and comparison between the number of plaques and conspicuity of the plaques was calculated and analyzed separately for all patients in every sequence. This study was carried out in two planes; sagittal and axial, with comparison and analysis for each plane separately.

In this study, in the STIR sequence, we observed more

plaques in the cervical region in the sagittal plane compared to PSIR, and T2W TSE. These findings were similar to the study conducted by Leon et al. In their study, in detecting cervical and thoracic plaques in MS patients, the STIR sequence had a higher level of sensitivity compared to T1 PSIR and T2 fast spin echo (FSE) (16).

In our study, in the sagittal plane, STIR and PSIR sequences demonstrated higher sensitivity and accuracy compared to T2W TSE regarding the number of plaques. In the axial plane, PSIR sequence also represented more plaques compared to T2W TSE with a statistically significant difference.

In a similar study conducted by Fahmy and Ashamallah for assessing cervical lesions of MS patients, 39 patients who were MS patients with cervical spine lesions were as-

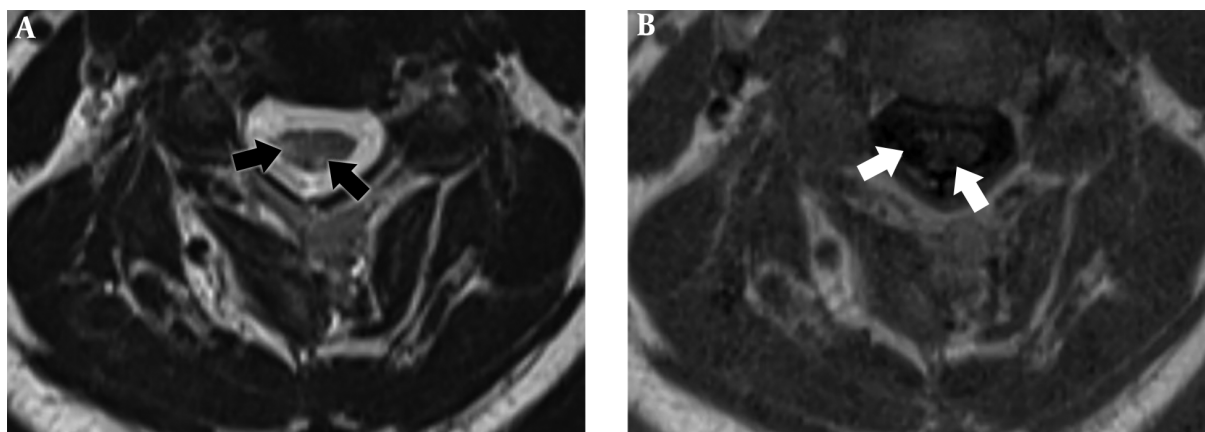

Figure 5. A 42-year-old patient with relapsing remitting multiple sclerosis (RRMS). Axial T2 weighted turbo spin echo (T2W TSE) (A). Axial phase sensitive inversion recovery (PSIR) (B). In both images, two plaques are seen in the cervical/spine. The lesion is clearer, the border is clear and differentiation between the lesion and the normal tissue is better in the PSIR sequence (white arrows) compared to T2W TSE (black arrows).

essed by sagittal STIR and PSIR images, regarding the number of lesions and lesion contrast. The findings showed that PSIR sequences demonstrated better conspicuity, but were not statistically significant (17).

In another study performed by Harel et al. in which PSIR and DIR sequences were compared regarding their diagnostic accuracy and sensitivity in detecting lesions in the brain cortex of MS patients. In the mentioned study, it was concluded that using PSIR sequences not only increases the number of detected lesions, but also improves the resolution of the lesions (21).

In our study, comparing lesions in all patients in both sagittal and axial planes, between sequences, the PSIR sequence had higher conspicuity and sensitivity in showing lesions and better differentiation between the lesion and the normal tissue in comparison to two other sequences.

In 2008, Poonawalla et al. conducted a study on 12 MS patients to find the contrast to noise ratio (CNR) of PSIR sequence, STIR and T2FSE in lesions of the cervical spine. The results of this study showed that PSIR sequence demonstrates a higher contrast between lesions and the surrounding normal tissue in comparison to other sequences (3). In another study that was performed to find the size of spinal lesions in both white and grey matter in MS patients, the significance and diagnostic accuracy of PSIR sequence was emphasized. Two sequences in the axial plane were used including three-dimensional fast field echo (3D-FFE) and 3D PSIR. After comparison of all findings and statistical analysis, 3D PSIR sequence had higher resolution and sensitivity and it was helpful in the assessment of spinal atrophy (4).

This study showed that PSIR sequence had more advantages compared to routine sequence T2W TSE in repre-

senting the total number of plaques, but there was no specific priority compared to STIR sequence. Regarding resolution and contrast between the lesions and the normal tissue, a statistically significant difference was found between PSIR and the other two routine sequences (STIR and T2W TSE) in two sagittal and axial planes. In fact, increasing the image resolution is helpful in finding the location of the plaque and it also increases the diagnostic accuracy, especially when the plaques are small.

In comparison to observation and the affections of artifacts in images, especially artifacts in cervical imaging including truncation and flow, PSIR sequence images showed none or minimum artifact because of its short time echo and its contrast that suppressed the cerebrospinal fluid signal. On the other hand, in the other two routine sequences, artifacts were obvious and interfered with the diagnostic procedure.

Our study had two limitations;

1. Pulse sequence inversion recovery needs high scan times; therefore, the imaging time increases. The high number of patients and the crowded MRI unit did not allow the researchers to assess more patients.

2. Inaccessibility of 3D sequences. 3D sequence has a higher spatial resolution and a higher signal to noise ratio and also the ability to have equal voxel size and reconstruction of images compared to 2D. Three dimensional images have a significant role in the conspicuity and resolution of MS lesions. Unfortunately, 3D STIR and 3D PSIR were not available in the MRI machine that we used for the study.

In conclusion, according to achieved results in this study and related researches, it can be concluded that using PSIR sequence as a complementary sequence for assessing cervical lesions of MS patients, is efficient and may in-

crease the diagnostic accuracy in these patients.

Acknowledgments

This study was conducted at MS Research Center of Sina Hospital, affiliated to Tehran University of Medical Sciences. This study was approved by the institutional ethics committee of AJA University of Medical Sciences, and written informed consent was obtained from all the subjects.

Footnotes

Authors' Contributions: Hamed Naghibi: conception and idea development, study design, acquisition of data, drafting the paper and critical revising of the paper for important intellectual content, final approval of the version to be published. Babak Shekarchi: assessment, interpretation and acquisition of imaging data, critical revising of the paper for important intellectual content, final approval of the version to be published. Hamed Bagheri: study design, acquisition of data, critical revising of the paper for important intellectual content, final approval of the version to be published. Amir Reza Azimi: acquisition of data, critical revising of the paper for important intellectual content, final approval of the version to be published. Madjid Shakiba: study design, statistical data analysis, drafting the paper and critical revising of the paper for important intellectual content, final approval of the version to be published.

Conflict of Interests: The authors of this manuscript declare no relationships with any companies, whose products or services may be related to the subject matter of the article.

Ethical Approval: This study was approved by the institutional ethics committee of AJA University of Medical Sciences, and written informed consent was obtained from all the subjects.

Funding/Support: The grant of this study was supported by AJA University of Medical Sciences and no funding was received from any commercial company or research centers.

References

- Gass A, Rocca MA, Agosta F, Ciccarelli O, Chard D, Valsasina P, et al. MRI monitoring of pathological changes in the spinal cord in patients with multiple sclerosis. *Lancet Neurol*. 2015;**14**(4):443-54. doi: [10.1016/S1474-4422\(14\)70294-7](https://doi.org/10.1016/S1474-4422(14)70294-7). [PubMed: 25748099].
- Filippi M, Rocca MA, Ciccarelli O, De Stefano N, Evangelou N, Kappos L, et al. MRI criteria for the diagnosis of multiple sclerosis: MAGNIMS consensus guidelines. *Lancet Neurol*. 2016;**15**(3):292-303. doi: [10.1016/S1474-4422\(15\)00393-2](https://doi.org/10.1016/S1474-4422(15)00393-2). [PubMed: 26822746]. [PubMed Central: PMC4760851].
- Poonawalla AH, Hou P, Nelson FA, Wolinsky JS, Narayana PA. Cervical spinal cord lesions in multiple sclerosis: T1-weighted inversion-recovery MR imaging with phase-sensitive reconstruction. *Radiology*. 2008;**246**(1):258-64. doi: [10.1148/radiol.2463061900](https://doi.org/10.1148/radiol.2463061900). [PubMed: 17991786].
- Kearney H, Miszkil KA, Yiannakas MC, Ciccarelli O, Miller DH. A pilot MRI study of white and grey matter involvement by multiple sclerosis spinal cord lesions. *Mult Scler Relat Disord*. 2013;**2**(2):103-8. doi: [10.1016/j.msard.2012.09.005](https://doi.org/10.1016/j.msard.2012.09.005). [PubMed: 25877631].
- Nair G, Absinta M, Reich DS. Optimized T1-MPRAGE sequence for better visualization of spinal cord multiple sclerosis lesions at 3T. *AJNR Am J Neuroradiol*. 2013;**34**(11):2215-22. doi: [10.3174/ajnr.A3637](https://doi.org/10.3174/ajnr.A3637). [PubMed: 23764721]. [PubMed Central: PMC4278432].
- Ozturk A, Aygun N, Smith SA, Caffo B, Calabresi PA, Reich DS. Axial 3D gradient-echo imaging for improved multiple sclerosis lesion detection in the cervical spinal cord at 3T. *Neuroradiology*. 2013;**55**(4):431-9. doi: [10.1007/s00234-012-1118-5](https://doi.org/10.1007/s00234-012-1118-5). [PubMed: 23208410]. [PubMed Central: PMC3602327].
- Finkenzerler T, Wendl CM, Lenhart S, Stroszczynski C, Schuierer G, Fellner C. BLADE sequences in transverse T2-weighted MR imaging of the cervical spine. Cut-off for artefacts? *Rofo*. 2015;**36**(2):102-8. doi: [10.1055/s-0034-1385179](https://doi.org/10.1055/s-0034-1385179). [PubMed: 25912327].
- Liu W, Nair G, Vuolo L, Bakshi A, Massoud R, Reich DS, et al. In vivo imaging of spinal cord atrophy in neuroinflammatory diseases. *Ann Neurol*. 2014;**76**(3):370-8. doi: [10.1002/ana.24213](https://doi.org/10.1002/ana.24213). [PubMed: 25042583]. [PubMed Central: PMC4165784].
- Nayak NB, Salah R, Huang JC, Hathout GM. A comparison of sagittal short T1 inversion recovery and T2-weighted FSE sequences for detection of multiple sclerosis spinal cord lesions. *Acta Neurol Scand*. 2014;**129**(3):198-203. doi: [10.1111/ane.12168](https://doi.org/10.1111/ane.12168). [PubMed: 23980614].
- Sethi V, Yousry TA, Muhlert N, Ron M, Golay X, Wheeler-Kingshott C, et al. Improved detection of cortical MS lesions with phase-sensitive inversion recovery MRI. *J Neurol Neurosurg Psychiatry*. 2012;**83**(9):877-82. doi: [10.1136/jnnp-2012-303023](https://doi.org/10.1136/jnnp-2012-303023). [PubMed: 22807559].
- Nelson F, Poonawalla A, Datta S, Wolinsky J, Narayana P. Is 3D MPRAGE better than the combination DIR/PSIR for cortical lesion detection at 3T MRI? *Mult Scler Relat Disord*. 2014;**3**(2):253-7. doi: [10.1016/j.msard.2013.10.002](https://doi.org/10.1016/j.msard.2013.10.002). [PubMed: 25878013].
- Nelson F, Poonawalla AH, Hou P, Huang F, Wolinsky JS, Narayana PA. Improved identification of intracortical lesions in multiple sclerosis with phase-sensitive inversion recovery in combination with fast double inversion recovery MR imaging. *AJNR Am J Neuroradiol*. 2007;**28**(9):1645-9. doi: [10.3174/ajnr.A0645](https://doi.org/10.3174/ajnr.A0645). [PubMed: 17885241].
- Hou P, Hasan KM, Sitton CW, Wolinsky JS, Narayana PA. Phase-sensitive T1 inversion recovery imaging: A time-efficient interleaved technique for improved tissue contrast in neuroimaging. *AJNR Am J Neuroradiol*. 2005;**26**(6):1432-8. [PubMed: 15956512].
- Schraa B. T1-weighted phase sensitive inversion recovery for imaging multiple sclerosis lesions in the cervical spinal cord. *Clin Neurol*. 2013;**5**:64-8.
- Kollia K, Maderwald S, Putzki N, Schlamann M, Theysohn JM, Kraff O, et al. First clinical study on ultra-high-field MR imaging in patients with multiple sclerosis: comparison of 1.5T and 7T. *AJNR Am J Neuroradiol*. 2009;**30**(4):699-702. doi: [10.3174/ajnr.A1434](https://doi.org/10.3174/ajnr.A1434). [PubMed: 19147714].
- Alcaide-Leon P, Pauranik A, Alshafai L, Rawal S, Oh J, Montanera W, et al. Comparison of sagittal FSE T2, STIR, and T1-weighted phase-sensitive inversion recovery in the detection of spinal cord lesions in MS at 3T. *AJNR Am J Neuroradiol*. 2016;**37**(5):970-5. doi: [10.3174/ajnr.A4656](https://doi.org/10.3174/ajnr.A4656). [PubMed: 26797141].
- Fahmy DM, Ashamallah GA. Diagnostic reliability and interobserver agreement in T1-weighted phase sensitive inversion recovery sequence for detection of cervical cord demyelinating plaques. *Egypt J Radiol Nucl Med*. 2018;**49**(1):176-80. doi: [10.1016/j.ejrm.2017.12.001](https://doi.org/10.1016/j.ejrm.2017.12.001).
- Tornatore C, Phillips JT, Khan O, Miller A, Ally A. Consensus opinion of US neurologists on practice patterns in radiologically and clinically isolated syndrome and relapsing-remitting MS. *Multiple Sclerosis J*. 2014;**20**:198-9.

19. Preziosa P, Rocca MA, Pagani E, Stromillo ML, Enzinger C, Gallo A, et al. Structural MRI correlates of cognitive impairment in patients with multiple sclerosis: A multicenter study. *Hum Brain Mapp.* 2016;**37**(4):1627–44. doi: [10.1002/hbm.23125](https://doi.org/10.1002/hbm.23125). [PubMed: [26833969](https://pubmed.ncbi.nlm.nih.gov/26833969/)].
20. Kim G, Khalid F, Oommen VV, Tauhid S, Chu R, Horsfield MA, et al. T1- vs. T2-based MRI measures of spinal cord volume in healthy subjects and patients with multiple sclerosis. *BMC Neurol.* 2015;**15**:124. doi: [10.1186/s12883-015-0387-0](https://doi.org/10.1186/s12883-015-0387-0). [PubMed: [26227960](https://pubmed.ncbi.nlm.nih.gov/26227960/)]. [PubMed Central: [PMC4521382](https://pubmed.ncbi.nlm.nih.gov/PMC4521382/)].
21. Harel A, Ceccarelli A, Farrell C, Fabian M, Howard J, Riley C, et al. Phase-sensitive inversion-recovery MRI improves longitudinal cortical lesion detection in progressive MS. *PLoS One.* 2016;**11**(3). e0152180. doi: [10.1371/journal.pone.0152180](https://doi.org/10.1371/journal.pone.0152180). [PubMed: [27002529](https://pubmed.ncbi.nlm.nih.gov/27002529/)]. [PubMed Central: [PMC4803340](https://pubmed.ncbi.nlm.nih.gov/PMC4803340/)].

Archive of SID