

Letter to Editor

Does HTLV-1 Infection Lead to Increased Intima-Media Thickness (IMT)? “Evidences form Human Clinical Studies”

Keikha M^{1,2*}

1. Student Research Committee, Mashhad University of Medical Sciences, Mashhad, Iran
2. Department of Microbiology and Virology, Faculty of Medicine, Mashhad University of Medical Sciences, Mashhad, Iran

Dear Editor. Coronary artery disease (CAD) is on the list of top causes of human death, with 30% (nearly 7.6 million cases) of coronary heart disease (CHD) occurring annually [1]. Atherosclerosis is the most important risk factor for cardiovascular diseases. Atherosclerosis is a chronic inflammatory disease that results in damaging the intima of the arteries and the formation of fatty plaques on the walls of the arteries, and it accounts for one-fifth of deaths worldwide [2-3]. There are several factors involved in the atherosclerosis immunopathogenesis, among which the role of viral infection is quite prominent [4]. It was first observed in the late 1970s that the atherosclerotic lesions in chickens infected with the Marek's disease virus (as a herpes virus) is very similar to the human atherosclerosis [5]. The researchers then indicated the role of cytomegalovirus (CMV), herpes simplex virus type I (HSV-1), hepatitis C virus (HCV), human immunodeficiency virus (HIV), and Epstein-Barr virus (EBV) in inducing atherosclerosis in humans. [4,6]. It has recently been suggested that HTLV-1 infection may also induce and exacerbate the process of atherosclerosis in humans [7]. HTLV-1 is an RNA of the human oncogenic virus that was first isolated and introduced by Gallo et al. in 1980 from the skin lymphoma

[8]. HTLV-1 has infected about 15-20 million people worldwide and is endemic in Japan, Caribbean Islands, Latin America, Saharan Africa, Australia and Iran [8-9]. The virus is considered as the cause of adult etiological T-cell leukemia / lymphoma (ATLL), HTLV-1-associated myelopathy / tropical spastic (HAM / TSP), infectious dermatitis (ID), uveitis, alveolitis, Sjogren's syndrome, autoimmunity thyroiditis, Behcet autoimmunity disease and cardiovascular disorders such as arthropathy and polymyositis [10]. HTLV-1 can infect vascular endothelial cells. Moreover, there are several evidences indicating that HTLV-1 may play a role in the pathogenesis of cardiovascular disorders. For instance, HTLV-1 leads to carotid intima-media thickness. Moreover, cardiovascular conflicts, myocardial calcification, and cardiac valves conflicts in the lymphoma patients, and also cardiovascular autonomic dysfunction in the patients infected with HTLV-1, and cardiac symptoms in people infected with HTLV-1 are about 3 times more than in the healthy individuals [4,6]. Intima-media thickness is one of the most reliable indicators of atherosclerosis diagnosis [11]. In this study, we assessed the possible role of HTLV-1 infection and increased intima-media thickness, for the first time, to provide a novel document for the possible role of HTLV-1 in atherosclerosis development in human.

*Corresponding author: Masoud Keikha. Department of Microbiology and Virology, Faculty of Medicine, Mashhad University of Medical Sciences, Mashhad, Iran; masoud.keykha90@gmail.com.

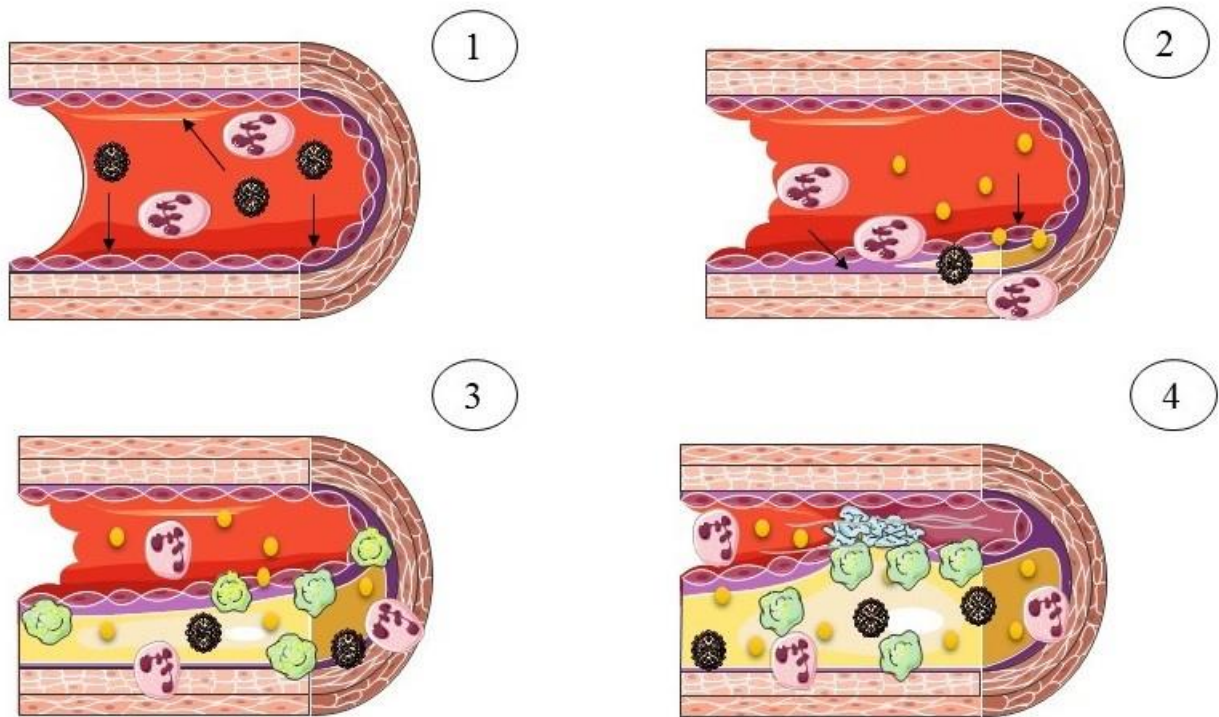

Fig. 1. the schematic scheme of the crucial role of HTLV-1 infection in atherosclerosis pathogenesis; 1) HTLV-1 entered into endothelial cells and triggered innate immunity; 2) intima is disrupted after HTLV-1 infection and LDL particles are precipitate in sub-endothelial layers; 3) LDL particles converted to oxidized-LDL caused by innate immunity and lead to formation of foam cells; 4) maturation of atherosclerotic plaques and thrombosis.

For this purpose, all the studies related to the effect of HTLV-1 infection on intima-media thickness changes were investigated and retrieved using the keywords "HTLV-1", "Intima-media thickness", "Atherosclerosis" and "Coronary artery disease" in PubMed databases, Scopus and Google scholar. The search was done up to April 2020 with no date limitation. However, the duplicates were excluded from the study. Then, the titles and abstracts of all the identified records were evaluated, and studies that supported our purpose were included in our analysis. Possible relationship of the infection with HTLV-1 and changes in intima-media thickness were measured using the odds ratio statistical index. The statistical analysis was performed using Comprehensive Meta-Analysis (CMA) software (Ver. 2.2 -Biostat, Englewood, NJ). The studies with low heterogeneity were used by applying the fixed effect models, and the

high heterogeneity cases (I^2 index > 25%; Cochrane Q statistic $p < 0.005$) were used by applying the random effect models [12]. The Egger's regression method index was also used to determine the publication bias.

Seven studies were included in the present meta-analysis. The included studies, fulfilled within 2010-2020, were conducted in Iran ($n = 3$), Japan ($n = 3$) and Brazil ($n = 1$). In the present study, the data from 5,818 people were evaluated. About 63.2% of the study population were women and the rest were men. Also, the mean age of the study population was about 64.7 ± 2 years. The included studies were of the case-control, cross-sectional, and prospective type. The other key data of the included were listed in Table 1 (Table 1).

Based on the results of statistical analysis, we observed a significant relationship between HTLV-1 infection (HTLV-1 infection) and the increased intima-media thickness (OR: 2.26; 1.17-4.35 with 95% CIs; I^2 : 24.52%; df (Q): 6; Q-value: 7.95; p-value: 0.014). Based on the symmetric nature of the funnel-plot and the Egger's intercept (bias studies), the publication bias was not observed in the included studies (Egger's intercept: 1.164).

Thus, we have shown that HTLV-1 infection with the increased intima-media thickness (IMT) causes the onset of atherosclerosis and

Table 1. Characteristics of included study

First author	Publication year	Location	Female/Male Age	Type of study	HTLV-1 infected	Intima-media thickness			Ref
						HTLV-1	Control	P-value	
Layegh et al	2014	Iran	77/36 42.9 ± 1	Case-control	58	0.57 ± 0.16 mm	0.48 ± 0.12 mm	p = 0.005	13
Yamanashi et al	2018	Japan	1374/810 72.5	Case-control	401	0.74 ± 0.14 mm	0.72 ± 0.13 mm	P = .020	14
Dória et al	2015	Brazil	NA NA	Prospective	54	9	45	NA	15
Mozayeni et al	2020	Iran	21/21 63.5	Case-control	42	29	13	NA	16
Mohammadi et al	2019	Iran	NA 65.64 ± 7	Case-control	22	14	8	NA	17
Shimizu et al	2019	Japan	1223/702 79	cross-sectional	163	1.17 ± 0	0.84 ± 0	NA	18

is considered a risk factor for the cardiovascular diseases. According to the review of the literature, the role of intima disruption in atherosclerosis pathogenesis is critical, such that the circulating low-density lipoprotein (LDL) is dissociated after the disruption of the intima vascular layer in the sub-endothelial layer of arteries, and the innate immune response converts LDL to oxidized-LDL (oxLDL) [20]. OxLDL formation leads to the increased expression of adhesion molecules at the level of arteries, which leads to the recruitment of macrophages in the endothelial layer of arteries [21-22]. Foamy cells are formed following phagocytosis of oxLDL particles and the atherosclerotic plaque gradually expands and matures by the deposition of circulating cholesterol crystals to this lesion [23-24]. HTLV-1 can play a direct role in increasing the mass of the atherosclerotic plaques directly (infecting endothelial cells of the vascular wall and disruption of intima) or indirectly (recurrent of innate immune cells and launching chronic inflammation in the vascular wall) and develop into atherosclerosis (Fig. 1).

Briefly, based on the previous evidence and the results of the present study, it seems that infection with HTLV-1 by destruction of sub-layers of arteries, especially the intima layer, leads to disruption of the integrity of sub-layers of arteries and through various mechanisms,

causing the sub-layer's destruction, increasing the intima-media thickness, changing the lipid profile, and development of atherosclerotic plaques, both directly and indirectly.

Acknowledgment

The authors would like to thanks from Mashhad University of Medical Sciences.

Conflict of interest

The authors have no conflict of interest.

Funding

There is no financial funded was received for this work.

References

1. Merz CN, Johnson BD, Sharaf BL, Bittner V, Berga SL, Braunstein GD, et al. Hypoestrogenemia of hypothalamic origin and coronary artery disease in premenopausal women: a report from the NHLBI-sponsored WISE study. *Journal of the American College of Cardiology*. 2003;41(3):413-9.
2. Pearson TA, Mensah GA, Alexander RW, Anderson JL, Cannon III RO, Criqui M, et al. Markers of inflammation and cardiovascular disease: application to clinical and public health practice: a statement for healthcare professionals from the Centers for Disease Control and Prevention and the American Heart Association. *circulation*. 2003;107(3):499-511.

3. Yahagi K, Kolodgie FD, Otsuka F, Finn AV, Davis HR, Joner M, et al. Pathophysiology of native coronary, vein graft, and in-stent atherosclerosis. *Nature Reviews Cardiology*. 2016;13(2):79.
4. Hemmat N, Ebadi A, Badalzadeh R, Memar MY, Baghi HB. Viral infection and atherosclerosis. *European Journal of Clinical Microbiology & Infectious Diseases*. 2018;37(12):2225-33.
5. Fabricant CG, Fabricant J. Atherosclerosis induced by infection with Marek's disease herpesvirus in chickens. *American heart journal*. 1999;138(5):S465-8.
6. Abolbashari S, Ghayour-Mobarhan M, Ebrahimi M, Meshkat Z. The role of human T-lymphotropic virus (HTLV) in cardiovascular diseases: A review of literature. *ARYA atherosclerosis*. 2018;14(4):183.
7. Mohammadi FS, Mosavat A, Sabet F, Mozayani F, Jabbari Azad F, Rezaee SA, et al. Evaluation of lipid profile and Tax mRNA expression in HTLV-1-infected patients with cardiovascular disease. *medical journal of mashhad university of medical sciences*. 2019;61(6):1279-87.
8. Keikha M, Marcondes Fonseca LA, Casseb J. The relevance of HTLV-1-associated myelopathy/tropical spastic paraparesis in Iran: a review study. *Reviews in Clinical Medicine*. 2019;6(2):60-5.
9. Keikha M, Ghazvini K, Eslami M, Yousefi B, Casseb J, Yousefi M, et al. Molecular targeting of PD-1 signaling pathway as a novel therapeutic approach in HTLV-1 infection. *Microbial Pathogenesis*. 2020:104198.
10. Proietti FA, Carneiro-Proietti AB, Catalan-Soares BC, Murphy EL. Global epidemiology of HTLV-I infection and associated diseases. *Oncogene*. 2005;24(39):6058-68.
11. De Groot E, Van Leuven SI, Duivenvoorden R, Meuwese MC, Akdim F, Bots ML, et al. Measurement of carotid intima-media thickness to assess progression and regression of atherosclerosis. *Nature clinical practice Cardiovascular medicine*. 2008;5(5):280-8.
12. Youssefi M, Ghazvini K, Farsiani H, Tafaghoudi M, Keikha M. A systematic review and meta-analysis of outcomes of infection with *Helicobacter pylori* dupA+ strains in Iranian patients. *Gene Reports*. 2020:100650.
13. Layegh P, Shoeibi A, Nikkhhah K, Juibary AG, Raftari S, Darbarpanah S, et al. Can HTLV-1 infection be a potential risk factor for atherosclerosis?. *Intervirology*. 2014;57(6):365-8.
14. Yamanashi H, Koyamatsu J, Nagayoshi M, Shimizu Y, Kawashiri SY, Kondo H, et al. Human T-cell leukemia virus-1 infection is associated with atherosclerosis as measured by carotid intima-media thickness in Japanese community-dwelling older people. *Clinical Infectious Diseases*. 2018;67(2):291-4.
15. de Aragão Dória GM, Gallazzi VO, Boa-Sorte N, Grassi MF, Galvão-Castro B. No evidence of association between Atherosclerosis, risk factors for cardiovascular disease and human T-cell lymphotropic virus type 1 (HTLV-1) infection. *Retrovirology*. 2015;12(S1):P30.
16. Mozayeni F, Rezaee SA, Jabbari Azad F, Shabestari M, Faridhosseini R, Rafatpanah H, et al. High proviral load of human T cell lymphotropic virus type-1 facilitates coronary artery diseases. *Iranian Journal of Basic Medical Sciences*. 2020;23(4):500-6.
17. Mohammadi FS, Mosavat A, Shabestari M, Ghezeldasht SA, Shabestari M, Mozayani F, et al. HTLV-1-host interactions facilitate the manifestations of cardiovascular disease. *Microbial pathogenesis*. 2019;134:103578.
18. Shimizu Y, Yamanashi H, Kitamura M, Furugen R, Iwasaki T, Fukuda H, et al. Association between human T cell leukemia virus type-1 (HTLV-1) infection and advanced periodontitis in relation to atherosclerosis among elderly Japanese: a cross-sectional study. *Environmental Health and Preventive Medicine*. 2019;24(1):1-9.
19. Takeoka H, Furusyo N, Toyoda K, Murata M, Ohnishi H, Maeda S, et al. P182 Human T-lymphotropic virus type1 infection as a risk factor for atherosclerosis. *Atherosclerosis Supplements*. 2010;11(2):54.
20. Weber C, Noels H. Atherosclerosis: current pathogenesis and therapeutic options. *Nature medicine*. 2011;17(11):1410.
21. Bhaskar S, Sudhakaran PR, Helen A. Quercetin attenuates atherosclerotic inflammation and adhesion molecule expression by modulating TLR-NF- κ B signaling pathway. *Cellular immunology*. 2016;310:131-40.
22. Hansson GK, Libby P. The immune response in atherosclerosis: a double-edged sword. *Nature reviews immunology*. 2006;6(7):508-19.
23. Moore KJ, Sheedy FJ, Fisher EA. Macrophages in atherosclerosis: a dynamic balance. *Nature Reviews Immunology*. 2013;13(10):709-21.
24. Antonov AS, Kolodgie FD, Munn DH, Gerrity RG. Regulation of macrophage foam cell formation by α v β 3 integrin: potential role in human atherosclerosis. *The American journal of pathology*. 2004;165(1):247-58.