



MD

MD

MD

MD

*

MD

()

/ / :

/ / :

SID

()

(% /)

(%)

(% /)

(% /)

% /

% /

:

(% /)

(% /)

(%)

(%)

(%)

(%)

(%)

(%) .

(/) (%)

(%)

(%)

()

*

Email: aghileheydari@yahoo.com



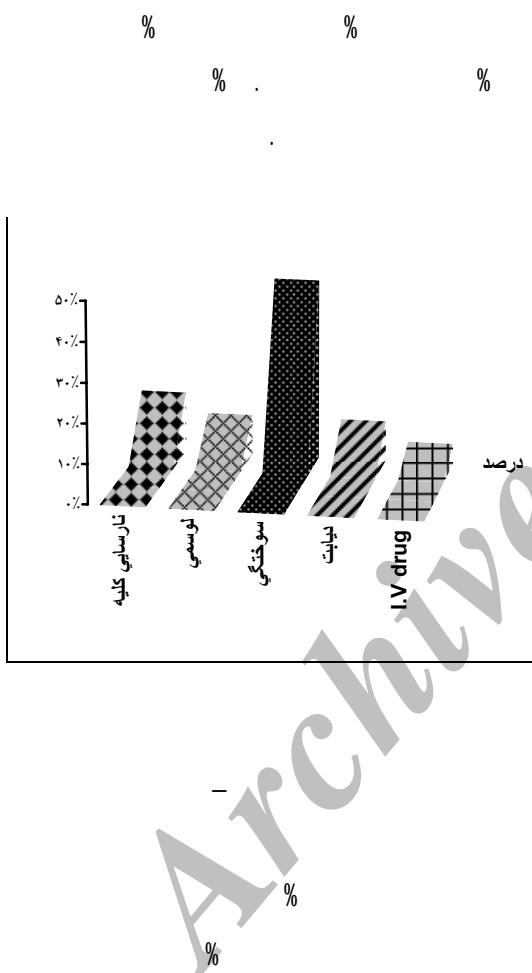

NICU





.()

(ESBLs)

.()

.()

.()



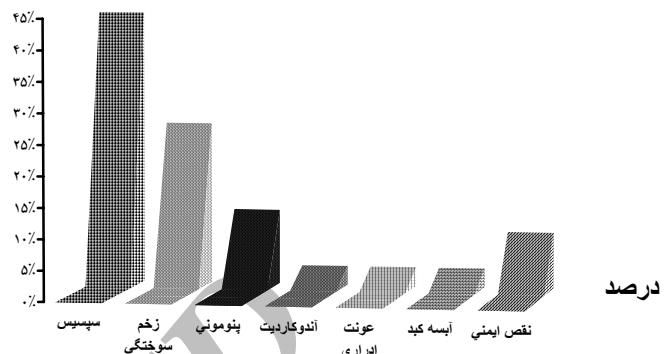

NICU

%

%

%

(% /)

()

.()



References:

- 1- Wen Chien Ko, David L, Paterson, Anthanasia J, Sagnimenti D, Hansen S, et al. Community-Acquired Klebsiella pneumoniae Bacteremia: Global Differences in Clinical Pattern. **Emerging Infectious Diseases** 2002; 8(2).
- 2- Song W, Moland ES, Hanson ND, Lewis JS, Jorgensen JH, Thomson KS. Failure of cefepime therapy in treatment of Klebsiella pneumoniae bacteremia. **J Clin Microbiol** 2005; 43(9):4891-4.
- 3- Chang FY, Tsay RW, Siu LK, Fung CP, Characteristics of bacteremia between community-acquired and nosocomial Klebsiella pneumoniae infection: risk factor for mortality and the impact of capsular serotypes as a herald for community-acquired infection. **Arch Intern Med** 2002; 162(9):1021-7.
- 4- Mandell, Douglas, Bennets, **Principles and practice of Infectious Disease**. 6th ed. Philadelphia: Churchill Livingstone. 2005; 12: 2578.
- 5- Fang G, Fine MJ, Orloff JJ, Arisumi D, Yu VL, Kapoor W, et al. New and emerging etiologies for community-acquired pneumonia with implications for therapy. A prospective multicenter study of 359 cases. **Medicine (Baltimore)** 1990; 69:307-16.
- 6- Marrie TJ, Durant H, Yates L. Community-acquired pneumonia requiring hospitalization: 5-year prospective study. **Rev Infect Dis** 1989; 11:586-99.
- 7- Rello J, Rodriguez R, Jubert P, Alvarez B. Severe community-acquired pneumonia in the elderly: epidemiology and prognosis. **Clin Infect Dis** 1996; 23:723.
- 8- Chen CW, Jong GM, Shiao JJ. Adult bacteremic pneumonia: bacteriology and prognostic factors. **J Formos Med Assoc** 1992; 91:754-9.
- 9- Wang JH, Liu YC, Lee SS, Yen MY, Chen YS, Wann SR, et al. Primary liver abscess due to Klebsiella pneumoniae in Taiwan. **Clin Infect Dis** 1998; 26:1434-8.