()

*

// : - // :



/ /

(% /)

Archive of SID

/		
/		
/		
/		
/		
/		

Archive of SID

()
()
(% /)
()
()
()
CT-scan
()
()
CT
()
()
()



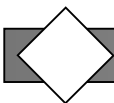

()

()

(EFSS)

()

()

()

()

()

()

()

()

% /

()

()

()

1. Thunthy KH. Diseases of the maxillary sinus. *Gen Dent* 1998; 46: 160-5.
2. Sandler HJ. Clinical update - the teeth and the maxillary sinus: the mutual impact of clinical procedures, disease conditions and their treatment implications. Part 2. Odontogenic sinus disease and elective clinical procedures involving the maxillary antrum: diagnosis and management. *Aust Endod J* 1999; 25: 32-6.
3. Bertrand B, Rombaux P, Eloy P, Reyckler H. Sinusitis of dental origin. *Acta Otorhinolaryngol Belg* 1997; 51: 315-22.
4. Car M, Juretic M. Treatment of oroantral communications after tooth extraction, is drainage into the nose necessary or not. *Acta Otolaryngol* 1998; 118: 844-6.
5. Coleman GC, Srane TJ, Triplett WW. Treatment of an oroantral fistula with chronic sinusitis: A Case Report. *Tex Dent J* 1990; 107: 7-11.
6. Slack CL, Dahn KA, Abzug MJ, Chan KH. Antibiotic-resistant bacteria in pediatric chronic sinusitis. *Pediatr Infect Dis J* 2001; 20: 247-50.
7. Kremer B, Jacobs JA, Soudijn ER, Van der Ven AJ. Clinical value of bacteriological examinations of nasal and paranasal mucosa in patients with chronic sinusitis. *Eur Arch Otorhinolaryngol* 2001; 258: 220-25.
8. Hauman CH, Chandler NP, Tong DC. Endodontic implications of maxillary sinus. A review. *Int Endod J* 2002; 35: 127-41.
9. Millian Masanet A, Bagan sebastian JV, Riera Grimalt J. Sinus aspergillosis after endodontic treatment. Presentation of a clinical case. *Acta Otorinolaryngol Esp* 1998; 49: 408-10.
10. Thevoz F, Arza A, Jagues B. Dental foreign body sinusitis. *Schweiz med wochenschr* 2000; 125: 30-34.
11. Tonelli P, Vivian C. Odontogenic chronic maxillary sinusitis: Regenerative possibilities of oroantral defect minerva stomatol 2001; 50: 111-19.
12. Stewart MG, Donovan DT, Parke RB JR, Bautista MH. Does the severity of sinus computed tomography findings predict outcome in chronic sinusitis. *Otolaryngol Head Neck surg* 2000; 123(1 Pt 1): 81-4.
13. Connor SE, Chardas V, Pahor AL. Computed tomography evidence of dental restoration as etiological factor for maxillary sinusitis. *J Laryngol. Otol* 2000; 114: 510-13.
14. Cousin JN; Harel G. Is there a correlation between radiographic and histologic findings in chronic sinusitis. *Otolaryngol* 2000; 29: 170-73.
15. Jorgen RNd, Drodont, Viberud, DDS. Surgical endodontics of upper molars relation to the maxillary sinus and operation in acute state of infection. *J Endod.* 1998; 24: 260-63.
16. Sato K. Pathology of recent odontogenic maxillary sinusitis and usefulness of endoscopic sinus surgery. *Nippon Jibiinkoka Gakkai* 2001; 104.
17. Elwany S, Bas.ryouni M, Morad F. Some risk factors for refractory chronic sinusitis: an immunohistochemical and electron microscopic study. *J Laryngol Otol* 2002; 116: 112-15.
18. Jiang RS, Jang JW, Hsu CY. Bacteriology of chronic sinusitis after amoxicillin - clavulanate potassium therapy. *Otolaryngol Head Neck Surg* 2001; 124: 683-6.
19. Don DM, Yellon RF, Casselbrant ML, Bluestone CD. Efficacy of a stepwise protocol that includes intravenous antibiotic therapy for the management of chronic Sinusitis in children and adolescents. *Arch Otolaryngol Head Neck Surg* 2001; 127: 1093-98.
20. connistra C, Guerrieri L. the adipose bichat bolla flaps in repair of oroantral fistula. *Acta otorhinolaringol ital* 1995; 15: 424-30.
21. Kamijyo A, Matsuzaki Z, Kikushima K, Ogino J, Nozawa I, Matsuoka T, Endo S, Okamoto Y. Fosfomycin nebulizer therapy to chronic sinusitis. *Auris Nasus Larynx* 2001; 28: 227-32.
22. Nonoyama T, Majima Y, Arima S, Takeuchi K, Sakakura Y. Study on endoscopic sinus surgery management of chronic sinusitis with nasal polyps. *Nippon Jibiinkoka Gakkai Kaiho* 2000; 103: 1001-6.
23. Kern RC. Chronic sinusitis and anosmia: Pathologic changes in the olfactory mucosa. *Laryngoscope* 2000; 110: 1071-7.
24. Politi M, Rossetti G, Consolo M, Nocini PF, Fugazzola C. Odontogenic sinusitis. An evaluation and the radiologic check protocol after a Caldwell-Luc intervention. *Minerva stomatol* 1990; 39: 119-22.
25. Gortzak RA, Van Der Waal I. Oro-Antral perforation. Desirability Support in surgical closure with in 24 hours. *Ned Tijdschr Tandheelkd* 1998; 105: 437-9.
26. Lin PT, Bukachevsky R, Blake M. Management of odontogenic sinusitis with persistent oroantral fistula. *Ear Nose Throat J* 1991; 70: 488-90.
27. Hirata R, Kino K, Nagaoka S, Miyamoto R, Yoshimasu H. A clinical investigation of oro-maxillary sinus perforation due to tooth extraction. *Kokubyo Gakkai Zasshi* 2001; 68: 249-53.
28. Guven D. A clinical study on oroantral fistulae. *J Craniomaxillofac Surg* 1998; 26: 267-71.
29. Freedman A, Horowitz L. Complications after apicoectomy in maxillary premolar and molar teeth. *Int J Oral Maxillofac Surg* 1999; 28: 102-4.
30. Kraut RA, Smith RV. Team approach for closure of oroantral and oronasal fistula. *Atlas Oral Maxillofac Surg Clin North Am* 2000; 8: 55-75.
31. Waldrop TC, Semba SE. Closure of oroantral communication using tissue regeneration and an absorbable gelatin membrane. *J Periodontol* 1993; 64: 1061-6.
32. Godfrey PM. Sinus obliteration for chronic oroantral fistula. A case report. *Br J, Plast Surg* 1993; 46: 31-2.
33. Pushkar Mehara BDS, DMD, Alfonso Caiazzo DDS. A case report. Odontogenic sinusitis causing orbital cellulitis. *J Am Dent Assoc.* 1999; 130: 1086-92.
34. Mehra P, Caiazzo A, Bestgen S. Odontogenic sinusitis causing orbital, cellulites. *J Am Dent Assoc* 1999; 1086-92.